



PATIENT PRESENTING CLINICAL SIGNS

Maverick Tse Mild cough, pleural effusion (about 50mls drained on Thursday), possible cranial mediastinal mass. Currently on Doxycycline and Prednisone.

SPECIES COMPUTED TOMOGRAPHIC STUDY OF THE THORAX

Canine Plain and post contrast studies available for review.

COMPUTED TOMOGRAPHIC FINDINGS

BREED Labrador Retriever
No evidence of pleural effusion is noted at this time.

The lungs are well inflated except for mild atelectatic changes in the dorsal aspect of the lung lobes. The pulmonary interstitium and bronchial tree present within normal limits.

SEX Intact Male
No evidence of mediastinal lymphadenomegaly is noted. The sternal lymph nodes are mildly enlarged. Their short-to-long-axis ratio and enhancement patterns are maintained.

There is no evidence of cardiovascular pathology noted.

AGE 9 Years, 8 Months
Course and width of the trachea are considered within normal limits.

Mild esophageal aerophagia is present and considered incidental.

The thoracic boundaries are intact.

INTERPRETED BY

Nele Eley (Ondreka),
DVM Dr. med. vet.,
DipECVDI

COMPUTED TOMOGRAPHIC DIAGNOSIS

- Mild sternal lymphadenomegaly.
- Normal CT findings of the lung and bronchial tree.
- No evidence of a mediastinal mass.

HOSPITAL NAME INTERPRETATION OF FINDINGS & FURTHER RECOMMENDATIONS

Mobile Pet Imaging Pleural effusion is not evident at this time. The sternal lymphadenomegaly however may be due to reactive lymphadenitis in conjunction with increased resorption activity. Early neoplastic infiltrate including primary and secondary can never be ruled out entirely however there are no specific findings of which. No evidence of bronchopulmonary disease was noted. There is no evidence of a mediastinal mass lesion.

REFERRING VET

Meaux

INVOICE

54903

DATE

11-1-22



PATIENT

Maverick Tse

SPECIES

Canine

BREED

Labrador Retriever

SEX

Intact Male

AGE

9 Years, 8 Months



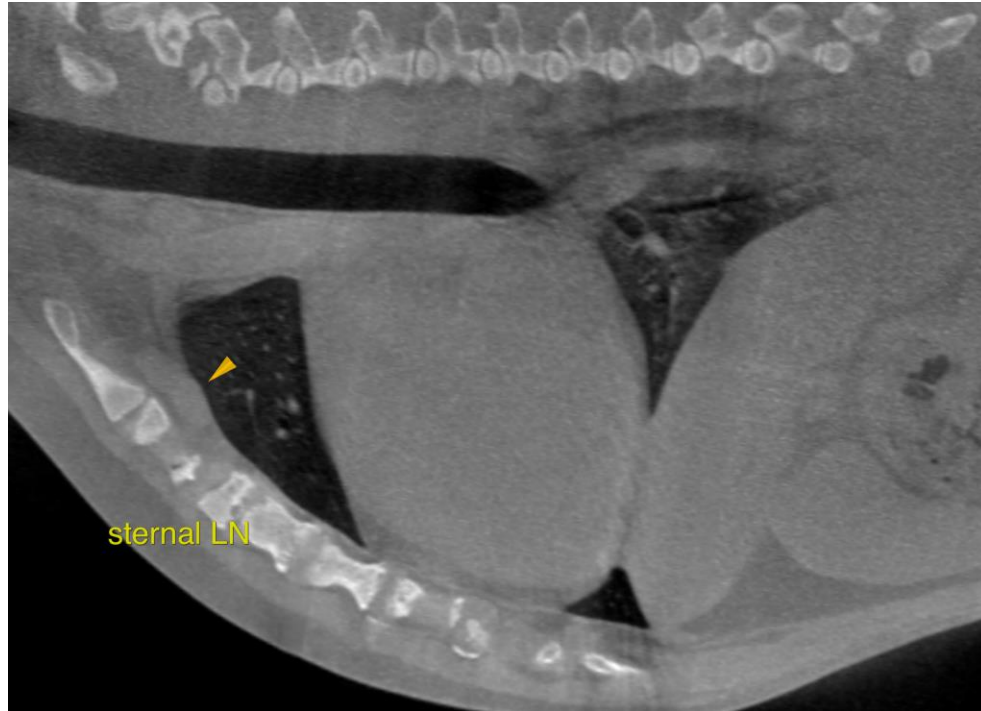

INTERPRETED BY

Nele Eley (Ondreka),
DVM Dr. med. vet.,
DipECVDI

The information and recommendations provided are based on the images presented by the referring veterinarian. No evaluation can be communicated regarding pathology that was not visible in the image/video clips provided.

Thank you for this referral. If the clinical or image interpretation does not parallel your findings or if I can be of any further assistance please contact me.

HOSPITAL NAME

Mobile Pet Imaging

Nele Eley (Ondreka), DVM, Dr. med. vet., DipECVDI
European Specialist in Veterinary Diagnostic Imaging, Cert. Radiology,
Senior lecturer University of Giessen/Germany, Veterinary Faculty, Department of Radiology.
Nele.Eley@sonopath.com

REFERRING VET

Meaux

INVOICE

54903

DATE

11-1-22