



PATIENT

Kobe Neadle

PRESENTING CLINICAL SIGNS

History of bladder stones removed via cystotomy today. PU/PD and hematuria noted 2 mos ago.

SPECIES

Canine

RADIOGRAPHIC STUDY OF THE ABDOMEN

3 lateral views of the entire and caudal abdomen available for review.

BREED

Boston Terrier

RADIOGRAPHIC FINDINGS

Patient has a history of urinary bladder calculi and cystotomy prior to the radiographic study.

A mild pneumoperitoneum is seen.

SEX

Male Neutered

There is a mild amount of gas within the mildly distended urinary bladder. No evidence of radiopaque calculi is seen within the urinary bladder and urethra.

Irregularity and partial loss of wall layering is present in the caudal and ventral abdominal wall.

AGE

7 Years, 11 Months

- Normal radiographic findings after cystotomy with removal of 2 urinary bladder calculi.

INTERPRETED BY

Nele Eley, DVM
Dr. med. Vet. DipECVDI

INTERPRETATION OF THE FINDINGS & FURTHER RECOMMENDATIONS

In the current radiographic study, there is no evidence of additional radiopaque calculi throughout the lower urinary tract. The findings are considered within normal limits post-surgery.

HOSPITAL NAME

Northvale Veterinary
Clinic

REFERRING VET

Dr. Stefanie Simon

INVOICE

48019

DATE

10-26-21



PATIENT

Kobe Neadle

SPECIES

Canine

BREED

Boston Terrier

SEX

Male Neutered

AGE

7 Years, 11 Months

INTERPRETED BY

Nele Eley, DVM
Dr. med. Vet. DipECVDI

HOSPITAL NAME

Northvale Veterinary
Clinic

REFERRING VET

Dr. Stefanie Simon

INVOICE

48019

DATE

10-26-21



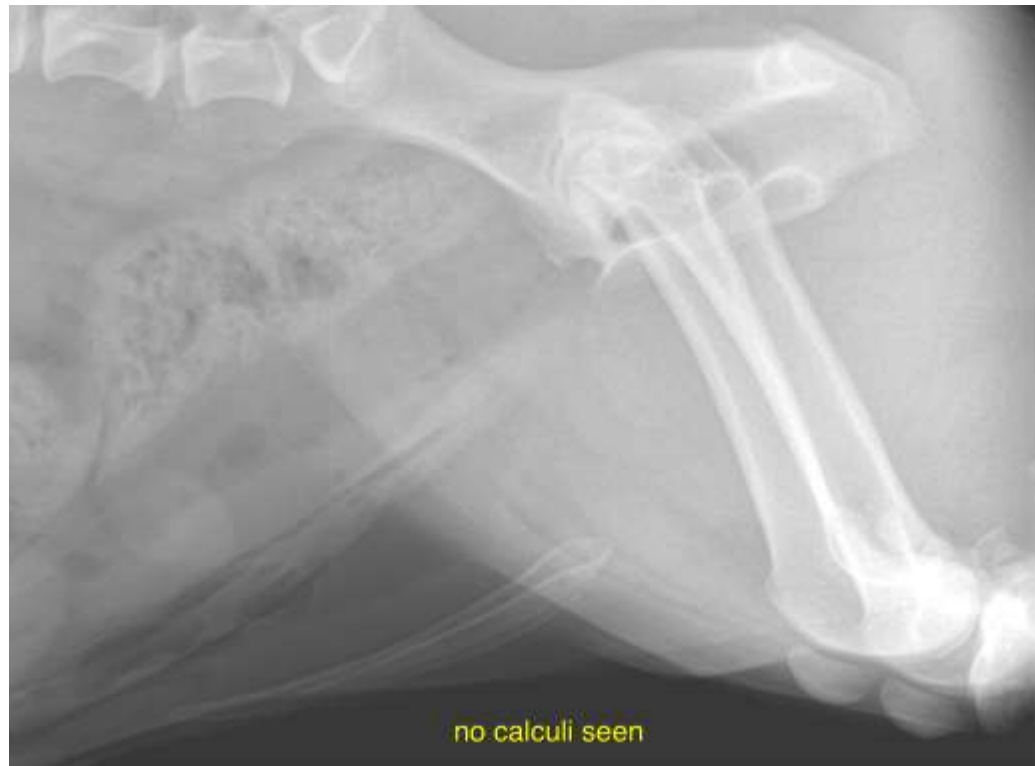

The information and recommendations provided are based on the images presented by the referring veterinarian. No evaluation can be communicated regarding pathology that was not visible in the image/video clips provided.

Thank you for this referral. If the clinical or image interpretation does not parallel your findings or if I can be of any further assistance please contact me.

Nele Eley, DVM, Dr. med. vet., DipECVDI
European Specialist in Veterinary Diagnostic Imaging, Cert. Radiology,
Senior lecturer University of Giessen, Germany, Veterinary Faculty, Department of Radiology
Nele.Eley@sonopath.com