



PATIENT

KHALESSI BARRETO

PRESENTING CLINICAL SIGNS

HX OF SEIZURE EVENTS NOT RESPONDING TO DRUG TREATMENT. 22 SEIZURE EPISODES ON SUNDAY, DESPITE BEING CURRENTLY TREATED WITH PHENOBARBITAL, GABAPENTIN AND KEPBRA.

SPECIES

Canine

COMPUTED TOMOGRAPHIC STUDY OF THE BRAIN

Plain and post contrast studies available for review.

BREED

Shih Tzu

COMPUTED TOMOGRAPHIC FINDINGS

The brain presents no deviation from normal anatomy and symmetry. The grey and white matter distinction and the neuroparenchymal attenuation are as expected. The distribution of contrast enhancement is within normal limits throughout the parenchyma and meninges. The ventricular system is non-dilated and within the limits of the expected volume and symmetry.

SEX

Female

COMPUTED TOMOGRAPHIC DIAGNOSIS

- Structurally normal CT study of the brain.

AGE

3

INTERPRETATION OF THE FINDINGS & FURTHER RECOMMENDATIONS

The negative CT findings suggest potential for primary / idiopathic epilepsy. An inflammatory/ infectious encephalopathy should be ruled out by means of complementary csf analysis if not performed already.

INTERPRETED BY

Nele Eley, DVM
Dr. med. Vet. DipECVDI

HOSPITAL NAME

JUANA DIAZ
ANIMAL HOSPITAL

REFERRING VET

JULIAN RESTREPO

INVOICE

47883

DATE

10-20-21



PATIENT

KHALESSI BARRETO

SPECIES

Canine

BREED

Shih Tzu

SEX

Female

AGE

3

INTERPRETED BY

Nele Eley, DVM
Dr. med. Vet. DipECVDI

HOSPITAL NAME

JUANA DIAZ
ANIMAL HOSPITAL

REFERRING VET

JULIAN RESTREPO

INVOICE

47883

DATE

10-20-21



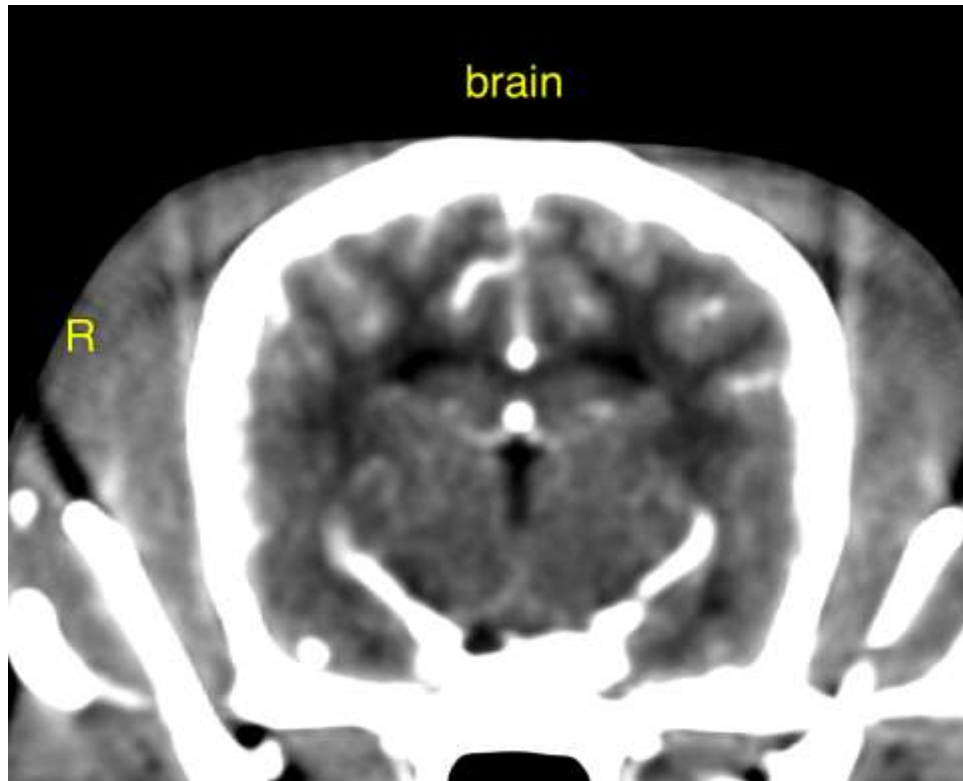

The information and recommendations provided are based on the images presented by the referring veterinarian. No evaluation can be communicated regarding pathology that was not visible in the image/video clips provided.

Thank you for this referral. If the clinical or image interpretation does not parallel your findings or if I can be of any further assistance please contact me.

Nele Eley, DVM, Dr. med. vet., DipECVDI
European Specialist in Veterinary Diagnostic Imaging, Cert. Radiology,
Senior lecturer University of Giessen, Germany, Veterinary Faculty, Department of Radiology
Nele.Eley@sonopath.com