

**PATIENT**

Benson Lee

PRESENTING CLINICAL SIGNS

Benson presented for constantly regurgitate after every meal

SPECIES

Canine

COMPUTED TOMOGRAPHIC STUDY OF THE HEAD & NECK

Plain study available for review.

BREED

Mix

COMPUTED TOMOGRAPHIC FINDINGS

The patient is intubated.

SEX

MN

The nasal cavities and nasopharynx present within normal limits.

There is a small polypoid regional mucosal swelling seen dorsally within the right frontal sinus.

The hard and soft palate and laryngeal structures present no deviation from their expected anatomy.

The tongue and hyoid bone present within normal limits.

AGE

2 Years

There is no evidence of abnormal dilation of the esophagus seen.

Both lobes of the thyroid gland are seen and present within normal limits.

INTERPRETED BYNele Eley, DVM
Dr. med. Vet. DipECVDI

The medial retropharyngeal, submandibular, and cervical lymph nodes are considered within normal limits.

Number, alignment, and anatomy of the cervical vertebrae and the craniocervical junction are within normal limits.

HOSPITAL NAMEAnimal Surgical
Center**COMPUTED TOMOGRAPHIC DIAGNOSIS**

- Structurally normal CT study of the pharynx, larynx, and esophagus.
- Mild polypoid mucosal hyperplasia within the right frontal sinus without concurrent sinusitis or rhinitis.

REFERRING VETNew Hyde Park
Animal Hospital**INTERPRETATION OF THE FINDINGS & FURTHER RECOMMENDATIONS**Structural abnormality of the pharynx, larynx, trachea, and esophagus is not identified.
Functional abnormality cannot be ruled out.**INVOICE**

47857

The mild mucosal hyperplasia within the right frontal sinus is not necessarily of clinical significance. Underlying inflammation cannot be ruled out.

DATE

10-19-21



PATIENT

Benson Lee

SPECIES

Canine

BREED

Mix

SEX

MN

AGE

2 Years



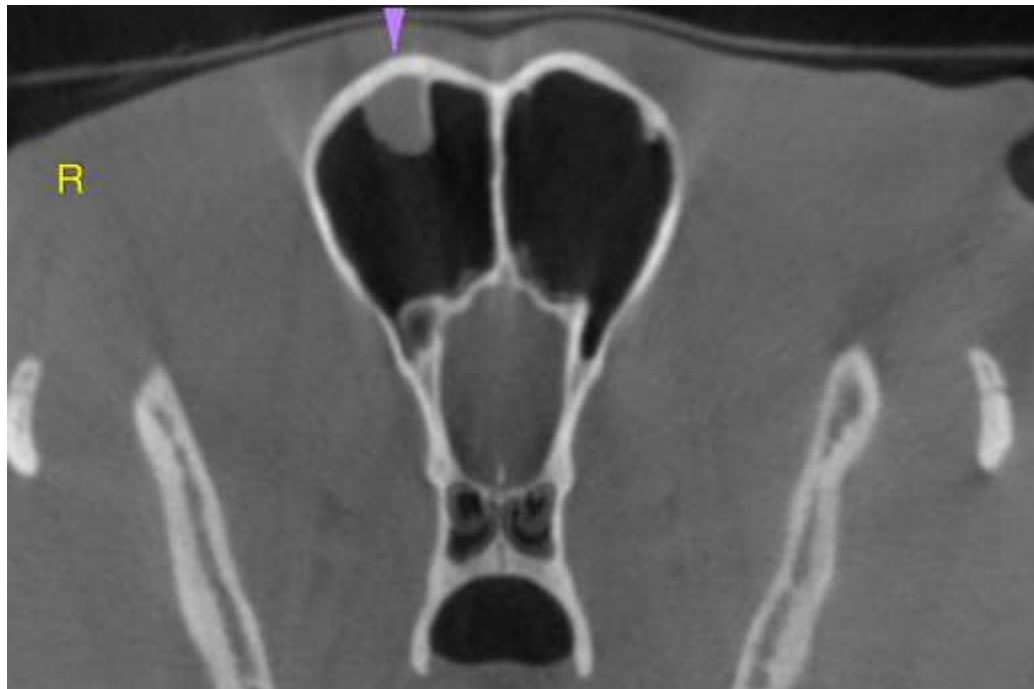

INTERPRETED BY

Nele Eley, DVM
Dr. med. Vet. DipECVDI

The information and recommendations provided are based on the images presented by the referring veterinarian. No evaluation can be communicated regarding pathology that was not visible in the image/video clips provided.

Thank you for this referral. If the clinical or image interpretation does not parallel your findings or if I can be of any further assistance please contact me.

HOSPITAL NAME

Animal Surgical
Center

Nele Eley, DVM, Dr. med. vet., DipECVDI
European Specialist in Veterinary Diagnostic Imaging, Cert. Radiology,
Senior lecturer University of Giessen, Germany, Veterinary Faculty, Department of Radiology
Nele.Eley@sonopath.com

REFERRING VET

New Hyde Park
Animal Hospital

INVOICE

47857

DATE

10-19-21