



**PATIENT PRESENTING CLINICAL SIGNS**

Lorraine Greves Presented for COHAT.

**SPECIES COMPUTED TOMOGRAPHIC STUDY OF THE DENTAL ARCADES**

Canine Plain study available for review.

**BREED** The dentition is incomplete. Triadans #101 and 201 are absent. Mild periodontal space widening of the mesial and distal roots of the triadan #107 is seen. There is mild horizontal atrophy of the alveolar crest in all quadrants. Dental occlusion is considered within normal limits.

Chihuahua x

**COMPUTED TOMOGRAPHIC FINDINGS**

- SEX**
- Mild chronic periodontitis of the triadan #107
  - Otherwise normal age related dentition with absent triadans #101 and 201

Spayed Female

**INTERPRETATION OF FINDINGS & FURTHER RECOMMENDATIONS**

**AGE** The CT findings are compatible with mild chronic periodontitis of the triadan #107. At this time there is no evidence of a dental nasal fistula. Correlation is required. Dental extraction may be indicated. The remainder of the findings were considered within age related normal limits.

11 Years

**INTERPRETED BY**

Nele Eley (Ondreka),  
DVM Dr. med. vet.,  
DipECVDI

**HOSPITAL NAME**

South Bay AH

**REFERRING VET**

Dr. Rupashree Rao

**INVOICE**

34957

**DATE**

1/20/22





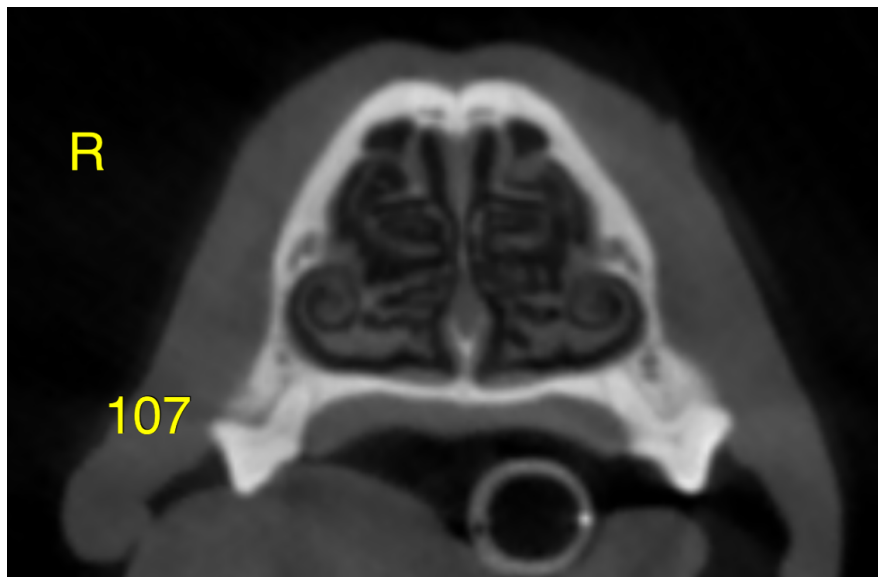

**PATIENT**

Lorraine Greves

The information and recommendations provided are based on the images presented by the referring veterinarian. No evaluation can be communicated regarding pathology that was not visible in the image/video clips provided.

**SPECIES**

Canine

Thank you for this referral. If the clinical or image interpretation does not parallel your findings or if I can be of any further assistance please contact me.

**BREED**

Chihuahua x

**Nele Eley (Ondreka)**, DVM, Dr. med. vet., DipECVDI  
European Specialist in Veterinary Diagnostic Imaging, Cert. Radiology,  
Senior lecturer University of Giessen/Germany, Veterinary Faculty, Department of Radiology.  
Nele.Eley@sonopath.com

**SEX**

Spayed Female

**AGE**

11 Years

**INTERPRETED BY**

Nele Eley (Ondreka),  
DVM Dr. med. vet.,  
DipECVDI

**HOSPITAL NAME**

South Bay AH

**REFERRING VET**

Dr. Rupashree Rao

**INVOICE**

34957

**DATE**

1/20/22