



PATIENT

Lady Daisy Bachelder

PRESENTING CLINICAL SIGNS

INTERMITTENT LEFT REAR LAMENESS X 3 DAYS
 Abnormal PE/Chem/CBC/UA Results: Hydration: N Mentation: N EENT: N Oral Cavity: N
 Lymph Nodes: N Skin: N CV/Respiratory: N Abd/GI: N Uro/Perineum: N Musculoskeletal: PAIN
 ON EXT OF LEFT STIFLE, NO DRAWER. NO LONG BONE PAIN. NORMAL GAIT IN ROOM
 Neurological: N Fecal:

SPECIES

Canine

RADIOGRAPHIC STUDY OF THE STIFLES & PELVIS

BREED

Welsh Corgi

Mediolateral views of both stifles and ventrodorsal hip extended view of the pelvis including oblique views of the stifles totaling 3 images available for review.

RADIOGRAPHIC FINDINGS

SEX

SF

Stifles

The radiographic presentation of both stifles is within normal limits. There is no evidence of articular swelling or cranial thrust of the tibia. The patella tendon presents thin and smooth. The patellae are in situ. No evidence of periarticular osteophytes is seen. The fabellae and popliteal sesamoid bones are in situ. No traumatic osseous injury and no aggressive bone lesions are present.

AGE

3 Years, 5 Months

The stunted appearance of the long bones is typical in this breed.

INTERPRETED BY

Nele Eley, DVM
 Dr. med. Vet. DipECVDI

The popliteal lymph nodes are small.

Pelvis

Both hemi-pelvises present symmetric and within the expected anatomic limits.

HOSPITAL NAME

DPC Veterinary
 Hospital

The bony protuberances of the proximal femur are prominent, and the greater trochanters outrange the femoral heads which is normal in chondrodystrophic breeds.

The coxofemoral joints spaces are considered congruent. The femoral head coverage appears to be adequate. There is no evidence of periarticular osteophytes.

REFERRING VET

Dr. Feldt

The muscle volume of both hind limbs appears adequate and symmetric.

RADIOGRAPHIC DIAGNOSIS

- Radiographically normal stifle joints and pelvis.

INVOICE

49605

INTERPRETATION OF THE FINDINGS & FURTHER RECOMMENDATIONS

No evidence of structural pathology is seen radiographically in the stifles and coxofemoral joints. Soft tissue trauma or inflammation cannot be ruled out entirely. Clinical correlation is required. Lameness of other origin including neurologic disease may be a potential consideration.

DATE

1-17-22



PATIENT

Lady Daisy Bachelder

SPECIES

Canine

BREED

Welsh Corgi

SEX

SF

AGE

3 Years, 5 Months

INTERPRETED BY

Nele Eley, DVM
Dr. med. Vet. DipECVDI

HOSPITAL NAME

DPC Veterinary
Hospital

REFERRING VET

Dr. Feldt

INVOICE

49605

DATE

1-17-22



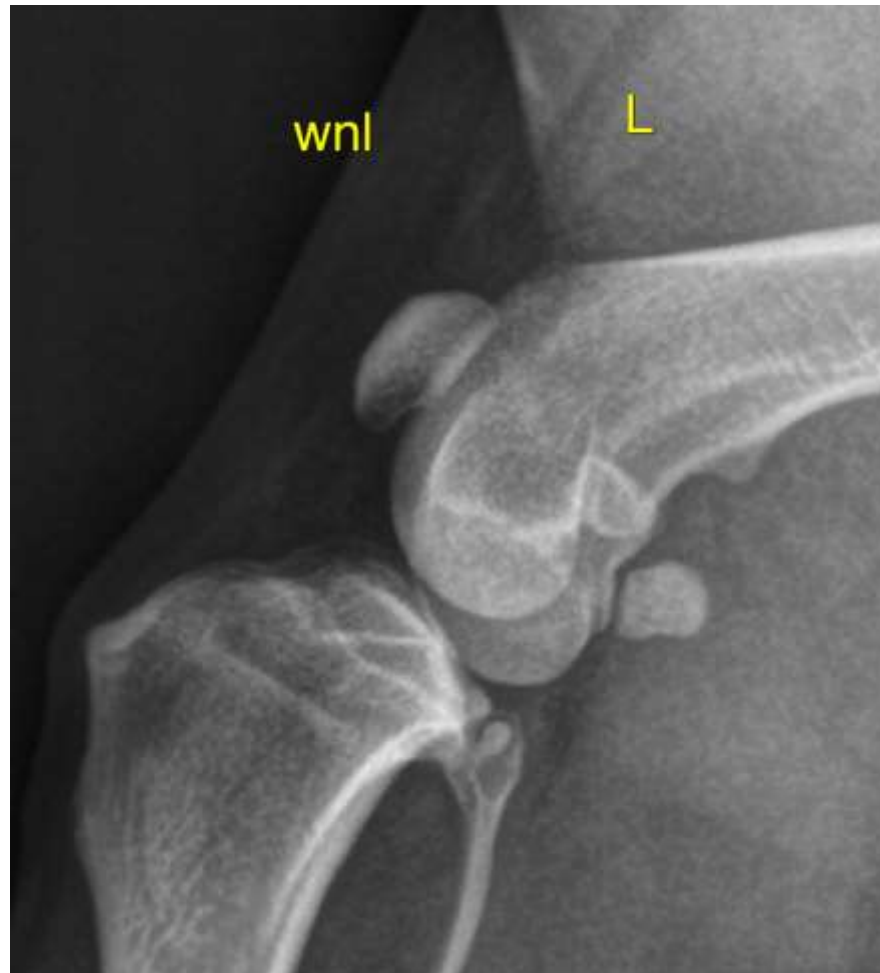

The information and recommendations provided are based on the images presented by the referring veterinarian. No evaluation can be communicated regarding pathology that was not visible in the image/video clips provided.

Thank you for this referral. If the clinical or image interpretation does not parallel your findings or if I can be of any further assistance please contact me.

Nele Eley, DVM, Dr. med. vet., DipECVDI
European Specialist in Veterinary Diagnostic Imaging, Cert. Radiology,
Senior lecturer University of Giessen, Germany, Veterinary Faculty, Department of Radiology
Nele.Eley@sonopath.com