


PATIENT PRESENTING CLINICAL SIGNS

Ozzy Notley vomiting, not eating for 1 day.
 Abnormal PE/Chem/CBC/UA Results: bw is unremarkable

SPECIES RADIOGRAPHIC STUDY OF THE ABDOMEN

Canine Right/left lateral and ventrodorsal views totaling 4 images available for review.

RADIOGRAPHIC FINDINGS

BREED The surrounding bony structures are within normal limits.

Siberian Husky X No abnormalities of the extra-abdominal soft tissues are noted. The abdominal wall is smooth and thin.

SEX The serosal detail is maintained throughout the peritoneal and retroperitoneal space.

Neutered Male The liver is appropriate in position and size and presents uniform opacity.

AGE The splenic head is in the anticipated position and within normal limits for size and opacity. The splenic body and tail are considered normal for position, size, shape, and opacity.

2 Years Both kidneys are seen and present with normal size, shape, delineation, and opacity. The urinary bladder is in its anticipated position. No radiopaque calculi are noted throughout the upper and lower urinary tract.

INTERPRETED BY The gastric fundus contains stripey material of mixed soft tissue and gas opacity. A cluster of small mineral opacities is seen in the pyloric antrum. The small intestinal loops are turgid in appearance without evidence of dilation, plication, or radiopaque foreign material. The cecum and colon contain a mild amount of fecal material. The descending colon present spasticity.

Nele Eley (Ondreka),
 DVM Dr. med. vet.,
 DipECVDI

RADIOGRAPHIC DIAGNOSIS

- HOSPITAL NAME**
- Suspect gastric foreign material
 - Small intestine maldigestion pattern
- St. Catharine's AH

INTERPRETATION OF FINDINGS & FURTHER RECOMMENDATIONS

REFERRING VET The stripey material in the stomach may represent food or regularly layered ingesta. However, fabric type material cannot be ruled out. Moreover, a mild amount of gravel is seen in the gastric pylorus. Consider obtaining recheck radiographs after 3-6 hours with the patient being NPO. Abdominal ultrasound could be considered alternatively if a more timely workup is strived.

Dr. Boctor

INVOICE

34268

DATE

1/14/22



PATIENT

Ozzy Notley

SPECIES

Canine

BREED

Sibarian Husky X

SEX

Neutered Male



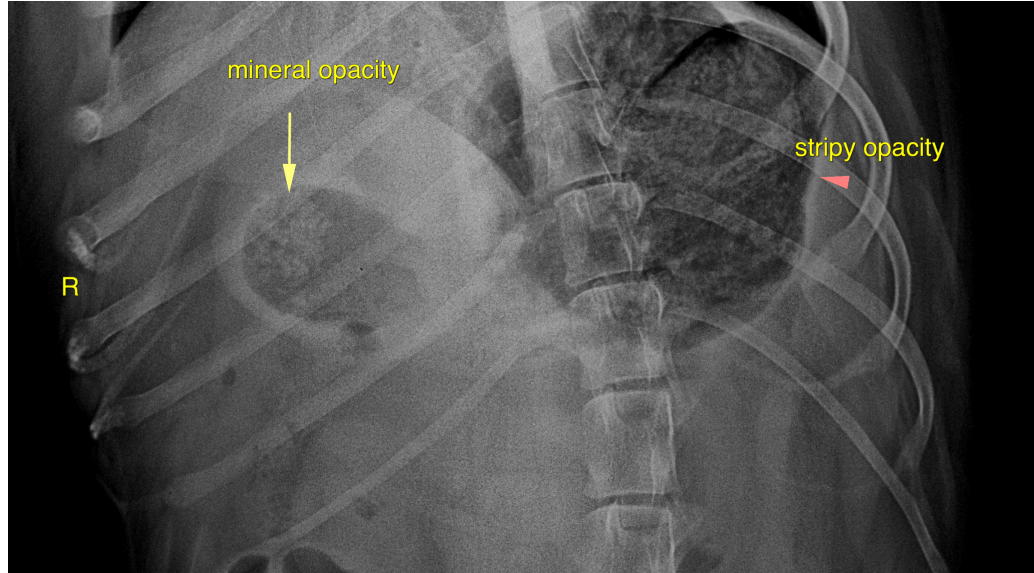

AGE

2 Years

The information and recommendations provided are based on the images presented by the referring veterinarian. No evaluation can be communicated regarding pathology that was not visible in the image/video clips provided.

Thank you for this referral. If the clinical or image interpretation does not parallel your findings or if I can be of any further assistance please contact me.

INTERPRETED BY

Nele Eley (Ondreka),
DVM Dr. med. vet.,
DipECVDI

Nele Eley (Ondreka), DVM, Dr. med. vet., DipECVDI
European Specialist in Veterinary Diagnostic Imaging, Cert. Radiology,
Senior lecturer University of Giessen/Germany, Veterinary Faculty, Department of Radiology.
Nele.Eley@sonopath.com

HOSPITAL NAME

St. Catharine's AH

REFERRING VET

Dr. Boctor

INVOICE

34268

DATE

1/14/22