



PATIENT

Teddy Hernandez

PRESENTING CLINICAL SIGNS

Pet was dropped off for Neuter surgery today, Pet had diarrhea while here in the clinic
 Abnormal PE/Chem/CBC/UA Results: Diag- WNL CBC- WNL Radiographs- send for review
 send Fecal and giardia to lab- Pending SQ fluids 100ml LRS disp Metro 100mg/ml 0.8ml BID for 7
 days Cerenia 16mg 1/2 tab SID for 3-4 days Provable DC SID for 10 days

SPECIES

Canine

RADIOGRAPHIC STUDY OF THE THORAX & ABDOMEN

Right lateral and ventrodorsal views of the thorax and lateral and ventrodorsal views of the
 abdomen totaling 5 images available for review.

BREED

Poodle

RADIOGRAPHIC FINDINGS

Thorax

SEX

The surrounding bony structures are within normal limits.

Male

Mild fat opaque swelling is seen in the right axillary region on the orthogonal view.

AGE

10 Months

The heart is of normal size and shape and there is no evidence of cardiac chamber or vascular
 enlargement. The pulmonary vasculature is within normal limits.

INTERPRETED BY

Nele Eley, DVM
 Dr. med. Vet. DipECVDI

The cranial mediastinum presents the expected soft tissue opacity. The mediastinal width is less
 than twice the width of the vertebral column at the same level.

The trachea is normal in diameter and presents the anticipated course. The luminal outline of the
 trachea is smooth.

The bronchial tree presents with thin walls and tapers uniformly towards the periphery as
 expected.

HOSPITAL NAME

Animal Paradise
 Hospital

The lung parenchyma presents the expected architecture and opacity. The intrapulmonary
 vascular branching is seen up to the third order lung vessels.

The diaphragm is well delineated with even surface and the expected mild cranial bulging of the
 diaphragmatic cupola.

REFERRING VET

Dr. Elshafie

Abdomen

The surrounding bony structures are within normal limits.

INVOICE

49532

No abnormalities of the extraabdominal soft tissues are noted. The abdominal wall is smooth and
 thin.

The serosal detail is maintained throughout the peritoneal and retroperitoneal space.

DATE

1-12-22

The liver is appropriate in position, size and presents uniform opacity.

The splenic head is in the anticipated position and within normal limits for size and opacity. The
 splenic body and tail are considered normal for position, size, shape and opacity.



PATIENT

Teddy Hernandez

Both kidneys are seen and present with normal size, shape, delineation and opacity. The urinary bladder is in its anticipated position. No radiopaque calculi are noted throughout the upper and lower urinary tract.

SPECIES

Canine

The stomach, small intestine, as well as the large intestine appear to be mostly empty.

RADIOGRAPHIC DIAGNOSIS

- Radiographically normal thorax and abdomen with empty gastrointestinal tract.

BREED

Poodle

INTERPRETATION OF THE FINDINGS & FURTHER RECOMMENDATIONS

The radiographic presentation of the gastrointestinal tract parallels the history of diarrhea. No structural abdominal pathology is identified.

SEX

Male

The radiographic presentation of the thorax is within normal limits. Palpation of the right axillary area is recommended in order to rule out presence of subcutaneous lipoma.

AGE

10 Months

INTERPRETED BY

Nele Eley, DVM
Dr. med. Vet. DipECVDI

HOSPITAL NAME

Animal Paradise
Hospital

REFERRING VET

Dr. Elshafie

INVOICE

49532

DATE

1-12-22





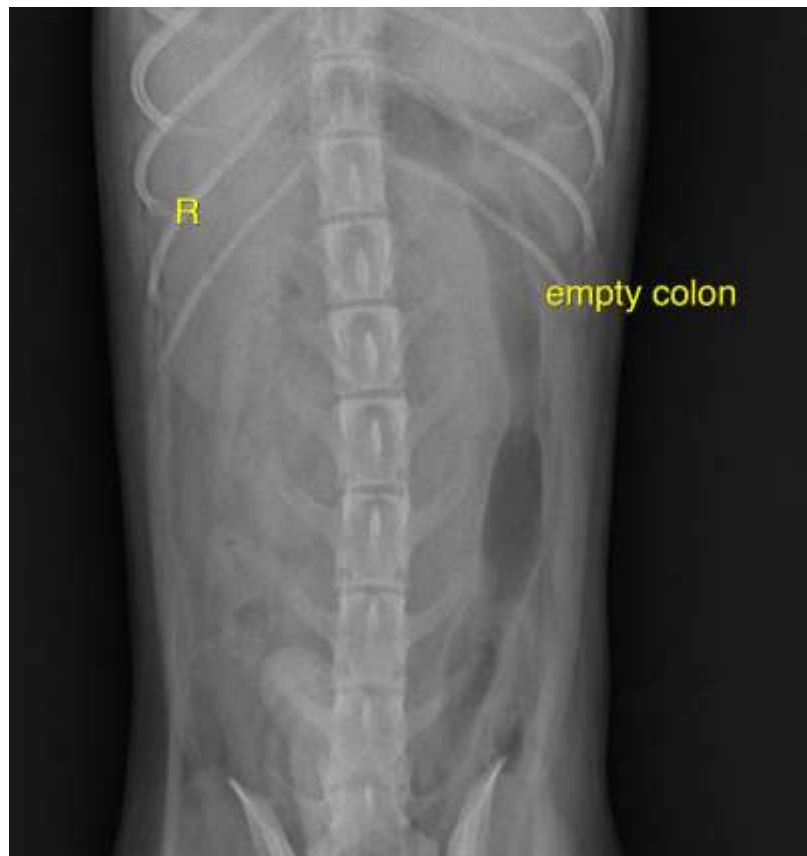

PATIENT

Teddy Hernandez

SPECIES

Canine

BREED

Poodle

SEX

Male

AGE

10 Months

INTERPRETED BY

Nele Eley, DVM
Dr. med. Vet. DipECVDI



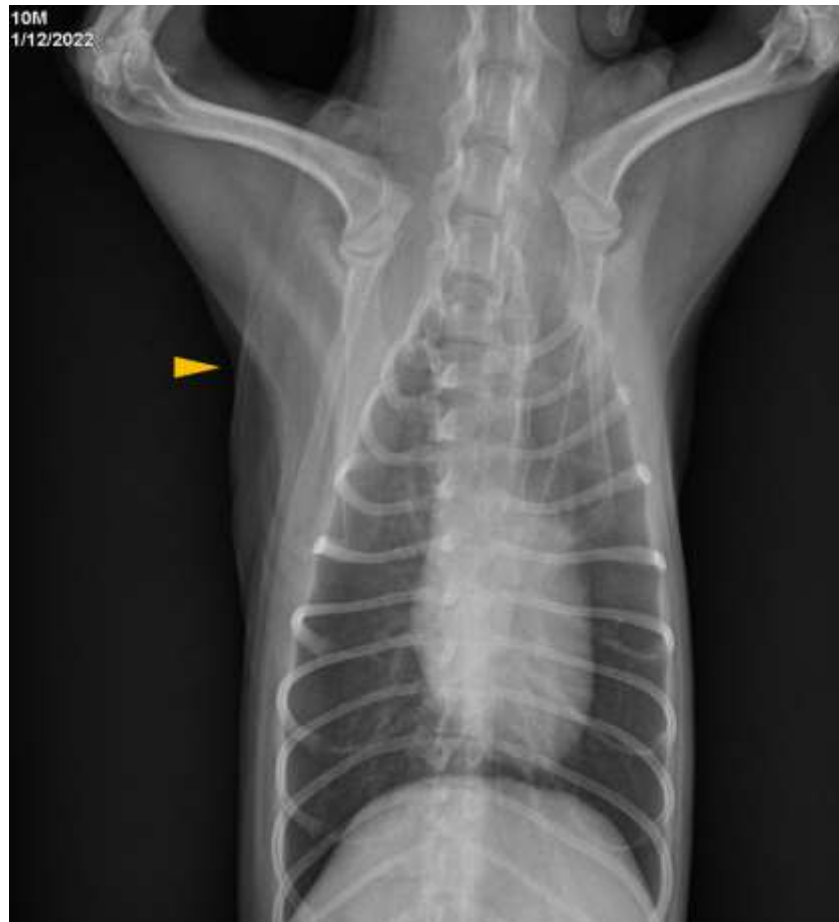

HOSPITAL NAME

Animal Paradise
Hospital

The information and recommendations provided are based on the images presented by the referring veterinarian. No evaluation can be communicated regarding pathology that was not visible in the image/video clips provided.

REFERRING VET

Dr. Elshafie

Thank you for this referral. If the clinical or image interpretation does not parallel your findings or if I can be of any further assistance please contact me.

Nele Eley, DVM, Dr. med. vet., DipECVDI
European Specialist in Veterinary Diagnostic Imaging, Cert. Radiology,
Senior lecturer University of Giessen, Germany, Veterinary Faculty, Department of Radiology
Nele.Eley@sonopath.com

INVOICE

49532

DATE

1-12-22