



**PATIENT**

Goose Keal

**PRESENTING CLINICAL SIGNS**

Intermittent Lameness of RTL

**SPECIES**

Canine

**RADIOGRAPHIC STUDY OF THE ELBOWS**

Mediolateral neutral, flexed, and craniocaudal views of the elbows available for review.

**BREED**

Mini Australian  
Shephard

**RADIOGRAPHIC FINDINGS**

Cranial contour blurring and decreased opacity of the medial coronoid process is seen in both elbows.

There appears to be an isolated fragment in the medial aspect of the right elbow joint on the craniocaudal view.

**SEX**

Neutered Male

Moderate subtrochlear notch sclerosis is seen as well as a large amount of periarticular osteophytes accentuating the lateral humeral epicondyles, radial heads, and anconeal processes.

**AGE**

8 Years

- Bilateral medial coronoid pathology with moderate to severe secondary osteoarthritis.

**INTERPRETED BY**

Nele Eley, DVM  
Dr. med. Vet. DipECVDI

**INTERPRETATION OF THE FINDINGS & FURTHER RECOMMENDATIONS**

The radiographic study reveals bilateral medial coronoid pathology with moderate to severe secondary osteoarthritic changes in both elbows. There appears to be an isolated fragment of the medial coronoid process in the medial joint compartment of the right elbow. Arthroscopic revision of the elbows could be considered and may be preceded by CT.

**HOSPITAL NAME**

Belvedere Veterinary  
Center

**REFERRING VET**

Lawrence Eden VVSE

**INVOICE**

49525

**DATE**

1-12-22



**PATIENT**

Goose Keal

**SPECIES**

Canine

**BREED**

Mini Australian  
Shepherd

**SEX**

Neutered Male

**AGE**

8 Years



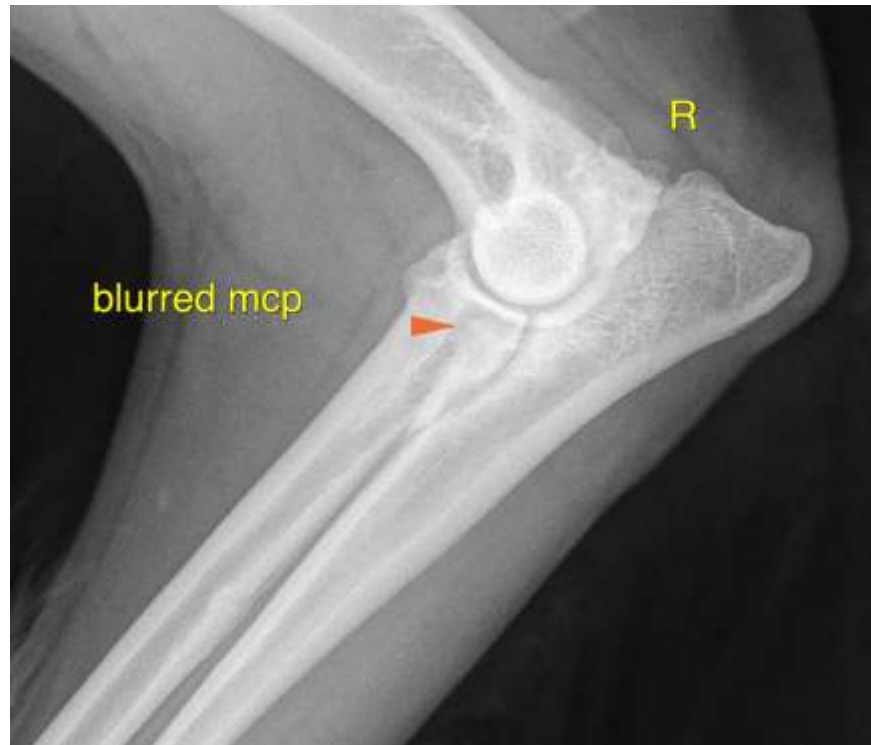

**INTERPRETED BY**

Nele Eley, DVM  
Dr. med. Vet. DipECVDI

The information and recommendations provided are based on the images presented by the referring veterinarian. No evaluation can be communicated regarding pathology that was not visible in the image/video clips provided.

**HOSPITAL NAME**

Belvedere Veterinary  
Center

Thank you for this referral. If the clinical or image interpretation does not parallel your findings or if I can be of any further assistance please contact me.

**Nele Eley**, DVM, Dr. med. vet., DipECVDI  
European Specialist in Veterinary Diagnostic Imaging, Cert. Radiology,  
Senior lecturer University of Giessen, Germany, Veterinary Faculty, Department of Radiology  
Nele.Eley@sonopath.com

**REFERRING VET**

Lawrence Eden VVSE

**INVOICE**

49525

**DATE**

1-12-22