



PATIENT

Sombra Lapworth

SPECIES

Canine

BREED

Terrier X

SEX

FS

AGE

12 Years

WEIGHT

13.2 lbs.

INTERPRETED BY

R. McKenzie Daniel,
DVM, DABVP
(Canine and Feline)

IMAGING PERFORMED BY

Kim Liedberg

HOSPITAL NAME

SVS Imaging WI

REFERRING VET

Dr. Miller, Creature
Comfort

INVOICE

14178

DATE

6/30/22

PRESENTING CLINICAL SIGNS

-Presented for recheck echocardiogram. Previously diagnosed with chronic mitral valve disease (ACVIM B1)

Abnormal PE/Chem/CBC/UA Results: ProBNP 992

ULTRASONOGRAPHIC EXAMINATION OF THE HEART

CANINE	MR	TR	LA/AO	LA/AO	FS	EF	EPSS
CARDIAC PARAMETERS	VMAX (m/s)	VMAX (m/s)	(Boon method)	(Heart Base; Swe)	(%)	(%)	(cm)
NORMAL PARAMETER	4.5-5.5	<2.7	1.3	<1.3	28-40	40-100	<0.6
PATIENT				1.3	46	79	0.24
CANINE	HR	AV	PV	BODY WEIGHT	LA	LVIDd	LVIDs
CARDIAC PARAMETERS	(BPM)	VMAX (m/s)	MAX (m/s)	(kg)	2D short axis Base view (cm)	Avg; 2D and m-mode short axis (cm)	Avg; 2D and m-mode short axis (cm)
NORMAL PARAMETER	50-100	0.7-1.7	0.7-1.6				
PATIENT	144	1.5	0.7		2.5	2.6	

Cardiac Presentation

The echocardiogram in this patient demonstrated normal **left atrial** size based on 3 different LA measurement methods. Chamber volumes and echogenicity were normal. The cranial and caudal **mitral** valve leaflets presented vegetative thickening consistent with endocardiosis. Minor prolapse of the septal leaflet was present. No evidence of chordae tendinea rupture was noted. Doppler indicated measurable eccentric insufficiency. The **left ventricle** presented thicknesses with linear contour and was not dilated nor restricted. The **myocardium** presented normal echogenicity without subjective evidence of significant fibrotic or ischemic disease. **Contractility** of the ventricular walls was adequate and in normal range for this patient evidenced by the fractional shortening measurement and subjective evaluation of the different regions of the myocardium. The **left ventricular outflow** tract demonstrated normal laminar flow and subjective structural integrity. The **right atrium** and auricle revealed normal size, structure and content. No evidence of masses was noted or chamber overload. **Tricuspid** valvular assessment demonstrated adequate linear morphology. The **right ventricle** was of normal size (1/3 diameter of LV), chordae structure, myocardial echogenicity and thickness. **Pulmonic** tract assessment revealed normal valve structure, laminar flow, and diameter (approx.1:1 pa/ao ratio). No visible **pericardial** or free pleura fluid was noted. No echographically detectable evidence of infiltrative disease was visible. The cranial **mediastinum and pericardial regions** were free of masses in the visible window.



PATIENT

Sombra Lapworth

SPECIES

Canine

BREED

Terrier X

SEX

FS

AGE

12 Years

WEIGHT

13.2 lbs.

INTERPRETED BY

R. McKenzie Daniel,
DVM, DABVP
(Canine and Feline)

IMAGING PERFORMED BY

Kim Liedberg

HOSPITAL NAME

SVS Imaging WI

REFERRING VET

Dr. Miller, Creature
Comfort

INVOICE

14178

DATE

6/30/22

ULTRASONOGRAPHIC FINDINGS

- Essentially static Chronic Mitral Valve Disease (ACVIM B1), minor MV prolapse

INTERPRETATION OF THE FINDINGS & FURTHER RECOMMENDATIONS

Study continues to indicate compensated chronic mitral valve disease. The static left atrium size without evidence of left atrial enlargement or left heart volume overload continue to indicate that the risk of current and future complication is low.

No other clinical issues such as LV systolic dysfunction or evidence of clinical pulmonary hypertension were noted. Assuming the patient is nonclinical, no overt Indication for cardiac medications, given this presentation. Continued monitoring is recommended with serial sonographic monitoring suggested for further prognosis. Recheck echocardiogram is recommended in 6 months, sooner if clinical signs arise.



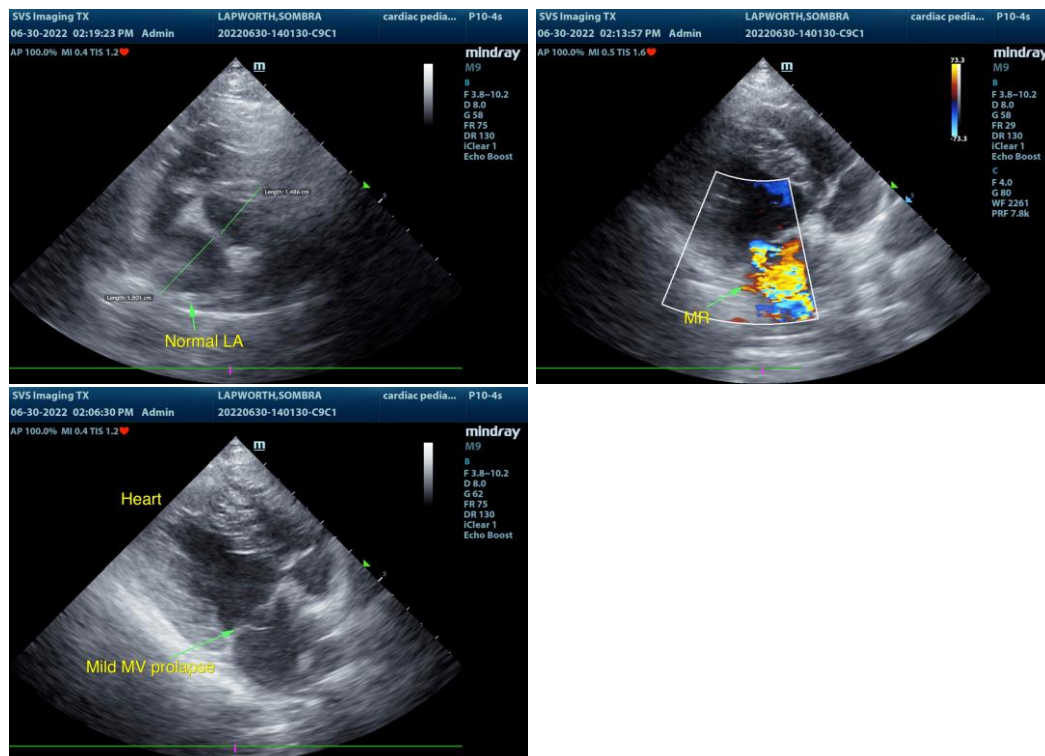

The information and recommendations provided are based on the images presented by the referring veterinarian/sonographer. No evaluation can be communicated regarding pathology that was not visible in the image/video clips provided.

Thank you for this referral. If the clinical or image interpretation does not parallel your findings or if I can be of any further assistance please contact me.

R. McKenzie Daniel, DVM, DABVP (Canine / Feline Practice)
info@SonoPath.com