



PATIENT PRESENTING CLINICAL SIGNS

Bella Bell History: possibly pregnant, may have tied with son's dog on May 24th

SPECIES

Canine

BREED

Yorkie Mix

SEX

FI

AGE

3 yr

WEIGHT

9 lb

ULTRASONOGRAPHIC EXAMINATION FOR PREGNANCY CHECK

Urinary/Reproductive System

The urinary bladder, trigone, cystourethral junction, and visible pelvic urethra to a depth of 2 cm exhibited normal thickness and tone. Anechoic urine was present in the lumen with no uroliths or sediment. The ureteral papillae were normal. The ureters were not visible which is normal. No evidence of inflammatory or neoplastic changes were noted.

Multiple subjectively viable fetuses were present. Normal gravid uterine appearance without evidence of peri uterine pathology or peritoneal free fluid.

Visualized segments of small bowel and visualized colon appear to be sonographically normal.

ULTRASONOGRAPHIC FINDINGS

- Confirmed pregnancy-estimate 3-4 viable fetuses

INTERPRETATION OF THE FINDINGS & FURTHER RECOMMENDATIONS

This study confirms the presence of a subjective viable pregnancy. Radiographic assessment for number of puppies is suggested prior to whelping for a more definitive count.

INTERPRETED BY

R. McKenzie Daniel,
DVM, DABVP
(Canine and Feline)

IMAGING PERFORMED BY

Kelly Reschny

HOSPITAL NAME

Ancaster Animal
Hospital

REFERRING VET

Dr. Mathews

INVOICE

10879ag

DATE

06/21/2022

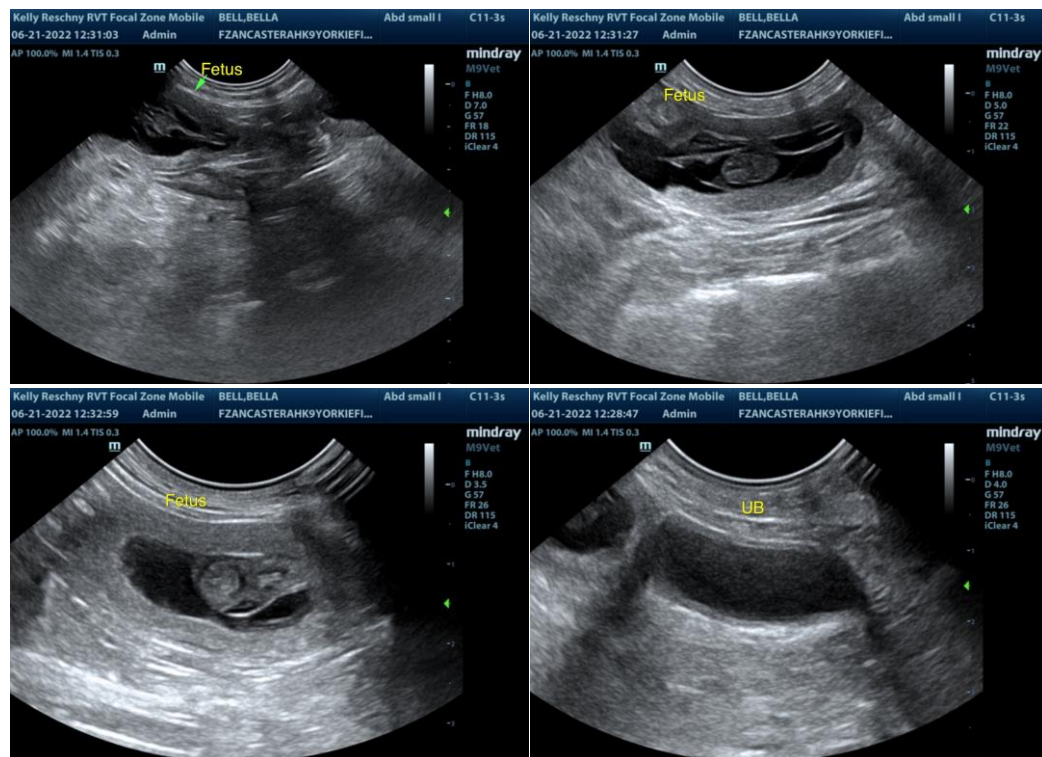



PATIENT

Bella Bell

The information and recommendations provided are based on the images presented by the referring veterinarian/sonographer. No evaluation can be communicated regarding pathology that was not visible in the image/video clips provided.

SPECIES

Canine

Thank you for this referral. If the clinical or image interpretation does not parallel your findings or if I can be of any further assistance please contact me.

R. McKenzie Daniel, DVM, DABVP (Canine / Feline Practice)

info@SonoPath.com

BREED

Yorkie Mix

SEX

FI

AGE

3 yr

WEIGHT

9 lb

INTERPRETED BY

R. McKenzie Daniel,
DVM, DABVP
(Canine and Feline)

**IMAGING
PERFORMED BY**

Kelly Reschny

HOSPITAL NAME

Ancaster Animal
Hospital

REFERRING VET

Dr. Mathews

INVOICE

10879ag

DATE

06/21/2022