



**PATIENT PRESENTING CLINICAL SIGNS**

April Roe History: No murmur or arrhythmia. Vulva appears to be starting to swell. Stenotic nares. Soft, non-painful abdomen. tied about 2-3 weeks ago

**SPECIES ULTRASONOGRAPHIC PREGNANCY CHECK**

Canine

**BREED**

French Bulldog

Sonographic assessment of the uterus revealed viable fetuses exhibiting normal fetal blood flow on color Doppler assessment. Normal appearing early gravid uterus was observed. Adjacent segments of small intestine and colon appear to be sonographically normal. No evidence of peritoneal free fluid.

**ULTRASONOGRAPHIC FINDINGS**

**SEX**

- Confirmed pregnancy with viable fetuses-at least 2 visualized, potential estimate for 2-3 fetuses at this stage

FI

**INTERPRETATION OF THE FINDINGS & FURTHER RECOMMENDATIONS**

**AGE**

Continued sonographic monitoring of the fetuses with radiographic count for more accurate assessment following estimated time of fetal skeletal mineralization.

2 yr

**WEIGHT**

25.2 lb

**INTERPRETED BY**

R. McKenzie Daniel, DVM, DABVP (Canine and Feline)

**IMAGING PERFORMED BY**

Jenna Walsh CVT

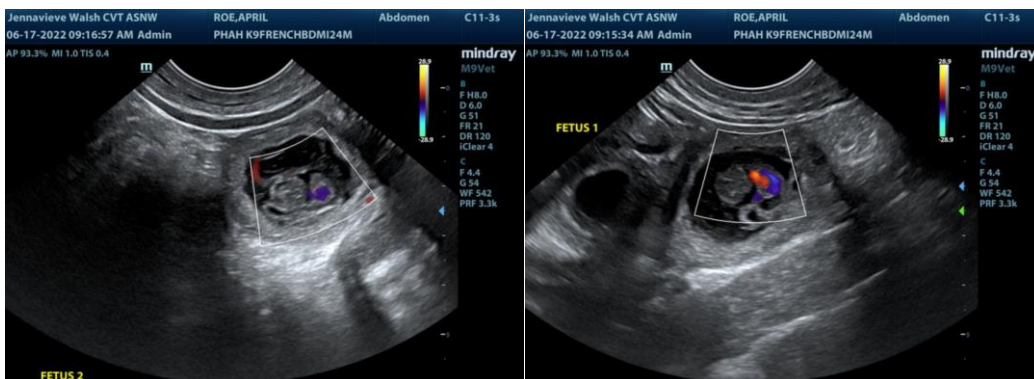

**HOSPITAL NAME**

Pleasant Hill Animal Hospital

**REFERRING VET**

Dr. Supan

The information and recommendations provided are based on the images presented by the referring veterinarian/sonographer. No evaluation can be communicated regarding pathology that was not visible in the image/video clips provided.

Thank you for this referral. If the clinical or image interpretation does not parallel your findings or if I can be of any further assistance please contact me.

**INVOICE**

R. McKenzie Daniel, DVM, DABVP (Canine / Feline Practice)

10844ag

info@SonoPath.com

**DATE**

06/17/2022