IMAGING PERFORMED BY
SVS Mobile Imaging KC 816 - 401 - 5010
svsimagingkc@gmail.com

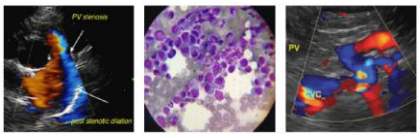

SonoPath
Clinical Sonography & Telecytology
EDUCATIONAL TELECONSULTATION SERVICES™
1-800-838-4268 info@sonopath.com SonoPath.com

PATIENT

Cally Riddell

SPECIES

Canine

BREED

Lab X

SEX

Spayed female

AGE

4 years

WEIGHT

68 pounds

INTERPRETED BY

R. McKenzie Daniel, DVM, DABVP (Canine and Feline)

IMAGING PERFORMED BY

Rachel Runnells RVT

HOSPITAL NAME

SVS Imaging Kansas City

REFERRING VET

Dr. Oetting

INVOICE

10215ag

DATE

03/22/2022

PRESENTING CLINICAL SIGNS

History: Recheck ultrasound from 2/16/22. Finished Zithromax and Pepcid. Was on HA food for 1 month. Still on omeprazole. Has not had to come in for any issues since last ultrasound. Had soft formed/semi-formed stool right before ultrasound.

ULTRASONOGRAPHIC EXAMINATION OF THE ABDOMEN

Urinary System

The urinary bladder, trigone, cystourethral junction, and visible pelvic urethra to a depth of 3 cm exhibited normal thickness and tone. Anechoic urine was present in the lumen with no uroliths or sediment. The ureteral papillae were normal. The ureters were not visible which is normal. No evidence of inflammatory or neoplastic changes were noted.

Normal size and margination were present in the kidneys. A normal 1:3 cortex / medulla ratio and normal corticomedullary definition were maintained. The echogenicity of the cortex was similar to or slightly less than normal liver parenchyma while the medulla echogenicity was hypoechoic to the cortex with no evidence of pelvic dilation. The left kidney measure 6.4 cm in length. The right kidney measured 6.6 cm in length.

The area of the aortic trifurcation was free of pathology.

Adrenal Glands

The left adrenal gland was uniform in size and contour with a uniformly hypoechoic parenchyma. The left adrenal gland measured 0.51 cm width at the caudal pole and 0.47 cm width at the cranial pole. The right adrenal gland was uniform in size and contour with a uniformly hypoechoic parenchyma. The right adrenal gland measured 0.77 cm width.

Spleen

The spleen exhibited a finely textured and homogenous parenchyma which was hyperechoic to the liver and renal cortical parenchyma. The capsule was smooth and regular without apparent expansion. The splenic vasculature at the hilus was normal in volume with no evidence of congestion or thrombosis. Acute to chronic inflammatory, neoplastic, or benign parenchyma changes were not noted.

Liver

The liver was subjectively normal in size, structure, and contour. The liver parenchyma was uniform and hypoechoic to the spleen with a mild coarse echotexture. The hepatic and portal vasculature were normal in appearance without signs of congestion. The gallbladder was non-distended in size with thin walls and primarily anechoic luminal content. The cystic and common bile ducts were normal.

Gastrointestinal

The stomach presented intact wall layering with a normal wall layer ratio. The lumen of the stomach contained mild nonshadowing ingesta/chyme in the gastric body antrum and pylorus with no signs of ileus, obstruction or foreign material. The pylorus wall measured 0.53 cm in width.

The small intestine presented intact wall layering with 1:3 muscularis/mucosa ratio. The lumen of the small intestine was empty with no signs of ileus, obstruction or foreign material. The duodenum wall measured 0.43 cm in width. The jejunum wall measured 0.37 cm in width.

IMAGING PERFORMED BY
SVS Mobile Imaging KC 816 - 401 - 5010
svsimagingkc@gmail.com

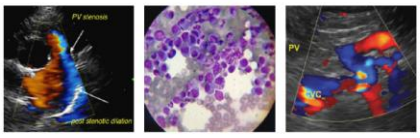

SonoPath
Clinical Sonography & Telecytology
EDUCATIONAL TELECONSULTATION SERVICES™
1-800-838-4268 info@sonopath.com SonoPath.com

PATIENT

Cally Riddell

SPECIES

Canine

BREED

Lab X

SEX

Spayed female

AGE

4 years

WEIGHT

68 pounds

INTERPRETED BY

R. McKenzie Daniel, DVM, DABVP (Canine and Feline)

IMAGING PERFORMED BY

Rachel Runnells RVT

HOSPITAL NAME

SVS Imaging Kansas City

REFERRING VET

Dr. Oetting

INVOICE

10215ag

DATE

03/22/2022

Normal visible colon wall layers were present with apparent semi formed to soft feces in lumen.

Pancreas

The parenchyma of the left limb, body and right limb of the pancreas presented isoechoic to the adjacent omental fat. A normal curvilinear capsule contour of the pancreas was present. The visible pancreatic duct was normal. No signs of active inflammation or neoplastic disease was evident.

Free Abdomen

No overt lymphadenopathy or peritoneal effusion was present.

ULTRASONOGRAPHIC FINDINGS

- Overtly normal stomach and small bowel with mild gastric ingesta/chyme.
- Sonographically unremarkable colon containing semi formed to soft feces.

INTERPRETATION OF THE FINDINGS & FURTHER RECOMMENDATIONS

Overall improved sonographic appearance of the stomach and colon, the presence of mild gastric ingesta/chyme at the time of the ultrasound may indicate recent meal ingestion however the possibility of persistent mild gastric stasis if documented NPO could be possible.

A novel protein or hydrolyzed diet is likely indicated for this patient long term. Weaning of gastric protectants with assessment of clinical response could be considered. Recheck sonogram as needed if persistent or recurrent gastrointestinal signs are present.

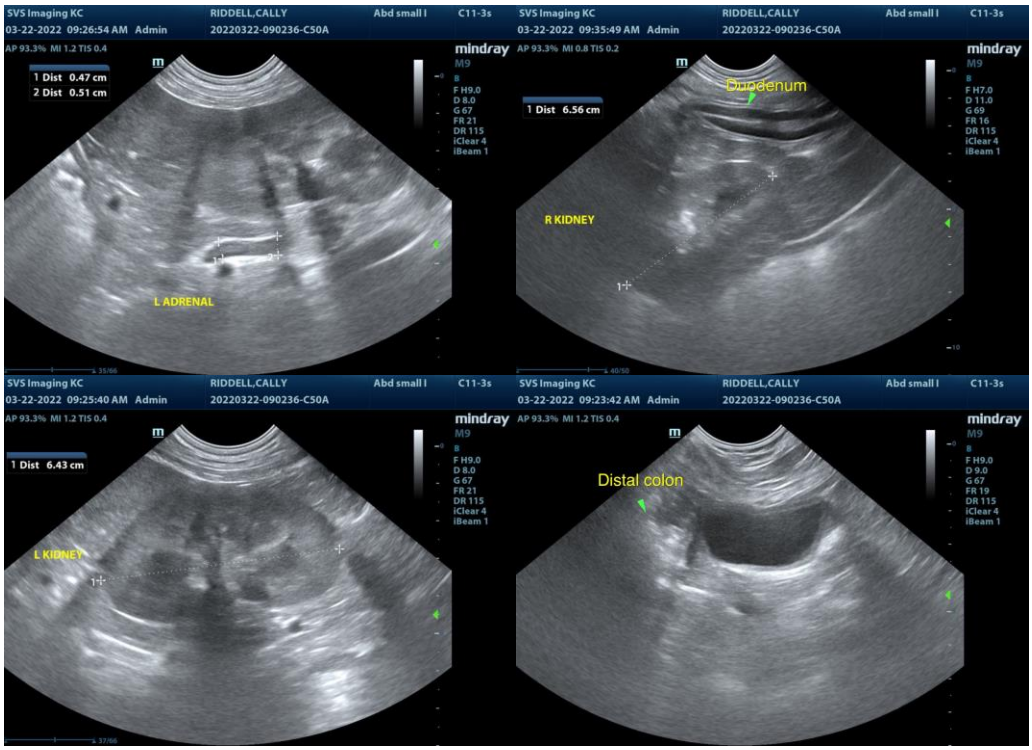

IMAGING PERFORMED BY
SVS Mobile Imaging KC 816 - 401 - 5010
svsimagingkc@gmail.com

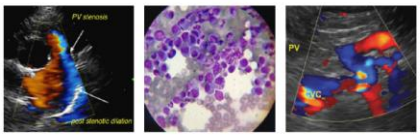

SonoPath
Clinical Sonography & Telecytology
EDUCATIONAL TELECONSULTATION SERVICES™
1-800-838-4268 info@sonopath.com SonoPath.com

PATIENT

Cally Riddell

SPECIES

Canine

BREED

Lab X

SEX

Spayed female

AGE

4 years

WEIGHT

68 pounds

INTERPRETED BY

R. McKenzie Daniel, DVM, DABVP (Canine and Feline)

IMAGING PERFORMED BY

Rachel Runnells RVT

HOSPITAL NAME

SVS Imaging Kansas City

REFERRING VET

Dr. Oetting

INVOICE

10215ag

DATE

03/22/2022

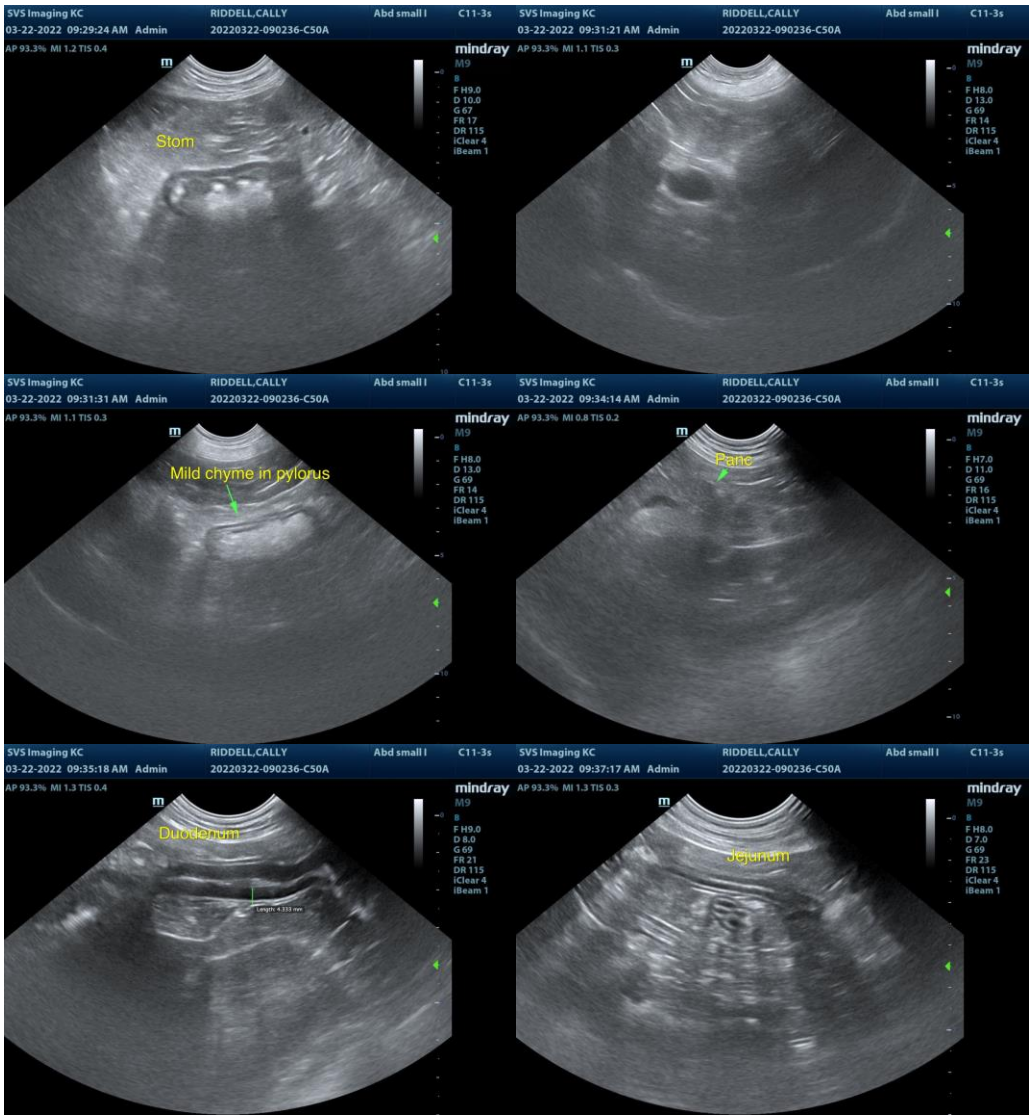

The information and recommendations provided are based on the images presented by the referring veterinarian/sonographer. No evaluation can be communicated regarding pathology that was not visible in the image/video clips provided.

Thank you for this referral. If the clinical or image interpretation does not parallel your findings or if I can be of any further assistance please contact me.

R. McKenzie Daniel, DVM, DABVP (Canine / Feline Practice)

info@SonoPath.com

IMAGING PERFORMED BY
SVS Mobile Imaging KC 816 - 401 - 5010
svsimagingkc@gmail.com

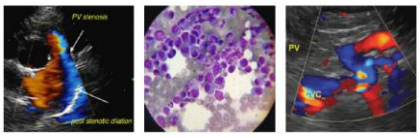

SonoPath
Clinical Sonography & Telecytology
EDUCATIONAL TELECONSULTATION SERVICES™
1-800-838-4268 info@sonopath.com SonoPath.com

PATIENT

Cally Riddell

SPECIES

Canine

BREED

Lab X

SEX

Spayed female

AGE

4 years

WEIGHT

68 pounds

INTERPRETED BY

R. McKenzie Daniel, DVM, DABVP (Canine and Feline)

IMAGING PERFORMED BY

Rachel Runnells RVT

HOSPITAL NAME

SVS Imaging Kansas City

REFERRING VET

Dr. Oetting

INVOICE

10215ag

DATE

03/22/2022