



PATIENT

Simba Willow

SPECIES

Feline

BREED

DSH

SEX

MN

AGE

7yr

WEIGHT

5.1kg

INTERPRETED BY

R. McKenzie Daniel,
DVM, DABVP
(Canine and Feline)

IMAGING PERFORMED BY

Melissa Randolph

HOSPITAL NAME

Shores Veterinary
Emergency Center

REFERRING VET

Logan Law

INVOICE

23861

DATE

02/11/2026

PRESENTING CLINICAL SIGNS

- P has been having issues with appetite since Friday 2/6 . O took p to rdvm on 2/9 and had blood work done. P started on mirataz ointment for anorexia. P is still not interested in eating but has not vomited since 2/9. O also mentioned that was straining in the litter box today and did not produce anything. prior history of hyporexia, dental disease with resorptive lesions, FLUTD.
- concern for gastroenteritis, gi fb obstruction, pancreatitis, IBD, other
- Abnormal PE/Chem/CBC/UA Results: PE: comfortable 0/4; dental disease no oral masses/lesions/ulcerations; soft and non-reactive on abdominal palpation 1/4 rdvm: CBC: Neu 1.67 L, Eos 0.12 L, Plt 33 L (adequate platelets, clumping seen); CHEM: WNL 1/4 rdvm Abdominal Rads: Digest in small intestines, no abnormal dilations or gas patterns; stool in colon 2/11 Shores: CBC: WNL; CHEM: WNL; EPOC: WNL 2/11 rads Shores: Narrowing of the caudal vena cava suggestive of hypovolemia/dehydration. Otherwise unremarkable thorax. Unremarkable abdomen. There is no evidence of an abdominal mass, organomegaly or peritoneal effusion. There is no evidence of foreign material in the GI tract or a significant ileus.

ULTRASONOGRAPHIC EXAMINATION OF THE ABDOMEN

Urinary System

The urinary bladder, trigone, cystourethral junction, and visible pelvic urethra to a depth of 2 cm exhibited normal thickness and tone. Anechoic urine was present in the lumen with mild to moderate, non-dependent particulate sediment. The ureteral papillae were normal. The ureters were not visible which is normal. No evidence of inflammatory or neoplastic changes was noted.

Normal size and margination were present in the kidneys. A normal 1:3 cortex / medulla ratio and normal corticomedullary definition were maintained. The echogenicity of the cortex was similar to or slightly less than normal liver parenchyma while the medulla echogenicity was hypoechoic to the cortex with no evidence of pelvic dilation. The left kidney measured 3.8 cm in length. The right kidney measured 4.0 cm in length.

The area of the aortic trifurcation was free of pathology.

Adrenal Glands

The left adrenal gland was uniform in size and contour with a uniformly hypoechoic parenchyma. The left adrenal gland measured 0.38 cm width The right adrenal gland was not definitively visualized, no overt pathology in the area of the right adrenal gland.

Spleen

The spleen exhibited a finely textured and homogenous parenchyma which was hyperechoic to the liver and renal cortical parenchyma. The capsule was smooth and regular without apparent expansion. The splenic vasculature at the hilus was normal in volume with no evidence of congestion or thrombosis. Acute to chronic inflammatory, neoplastic, or benign parenchyma changes were not noted.

Liver/Gallbladder

The liver was subjectively normal in size, structure, and contour. The liver parenchyma was uniform and hypoechoic to the spleen with a mild coarse echotexture. Normal vascular volume. The hepatic



PATIENT

Simba Willow

and portal vasculature were normal in appearance without signs of congestion. The gallbladder was non-distended in size with thin walls and primarily anechoic luminal content. The cystic and common bile ducts were normal.

SPECIES

Feline

The stomach presented intact wall layering with a normal wall layer ratio. The lumen of the stomach was empty with no signs of ileus, obstruction or foreign material. The pylorus wall measured 0.25 cm in width.

BREED

DSH

The small intestine presented intact wall layering with 1:3 muscularis/mucosa ratio. The lumen of the small intestine was empty with no signs of mechanical/metabolic ileus, obstruction or foreign material. The small intestinal wall measured 0.2-0.22 cm in width.

SEX

MN

Normal visible colon wall layers were present with apparent formed feces in lumen.

Pancreas

The area of the pancreas was sonographically normal.

AGE

7yr

Free Abdomen

Normal appearing to mildly prominent mesenteric lymph nodes visualized on linear probe, not visualized with curvilinear probe.

WEIGHT

5.1kg

No evidence of peritoneal effusion.

ULTRASONOGRAPHIC FINDINGS

Primary

- Normal empty gastrointestinal tract
- Normal area of pancreas
- Intermittent normal appearing to mildly prominent mesenteric lymph nodes -consistent with benign criteria
- Normal urinary bladder with urine sediment

INTERPRETED BY

R. McKenzie Daniel,
DVM, DABVP
(Canine and Feline)

IMAGING PERFORMED BY

Melissa Randolph

HOSPITAL NAME

Shores Veterinary
Emergency Center

REFERRING VET

Logan Law

INVOICE

23861

DATE

02/11/2026

INTERPRETATION OF THE FINDINGS & FURTHER RECOMMENDATIONS

No evidence of visceral specifically gastrointestinal or pancreatic pathology, including no evidence of gastrointestinal mural pathology, IBD criteria, obstructive pattern or foreign body. A GI panel to include PLI/TLI/cobalamin and folate may be considered to assess for non-structural intestinal disease or mild pancreatitis which may present sonographically normal. Gastrointestinal support indicated. The urinary bladder sediment may suggest cellular / crystalline debris or mucus. Cystocentesis for UA +/- C/S if evidence of inflammatory cells is recommended.



PATIENT

Simba Willow

SPECIES

Feline

BREED

DSH

SEX

MN

AGE

7yr

WEIGHT

5.1kg

INTERPRETED BY

R. McKenzie Daniel,
DVM, DABVP
(Canine and Feline)

IMAGING PERFORMED BY

Melissa Randolph

HOSPITAL NAME

Shores Veterinary
Emergency Center

REFERRING VET

Logan Law

INVOICE

23861

DATE

02/11/2026





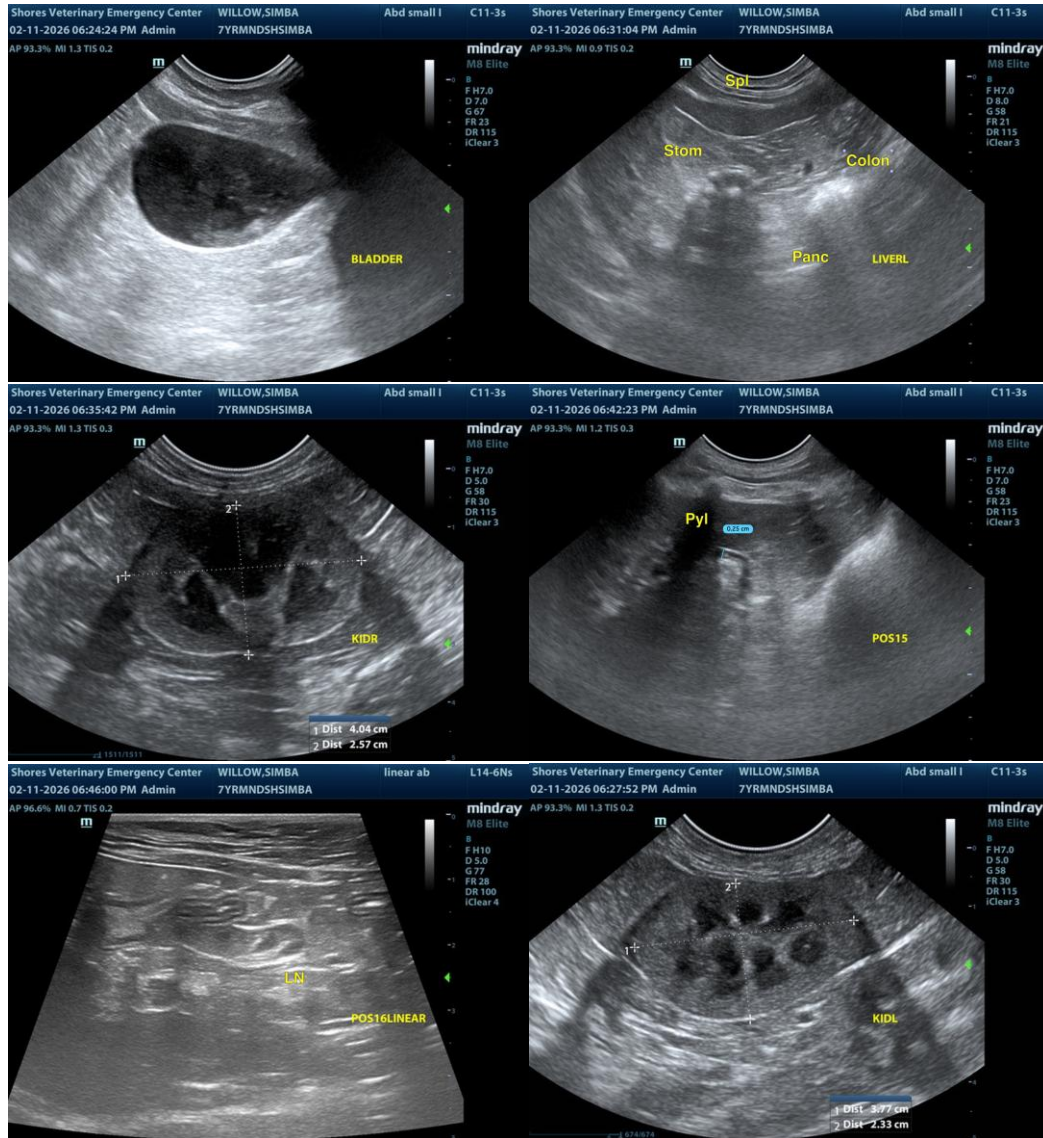

PATIENT

Simba Willow

SPECIES

Feline

BREED

DSH

SEX

MN

AGE

7yr

WEIGHT

5.1kg



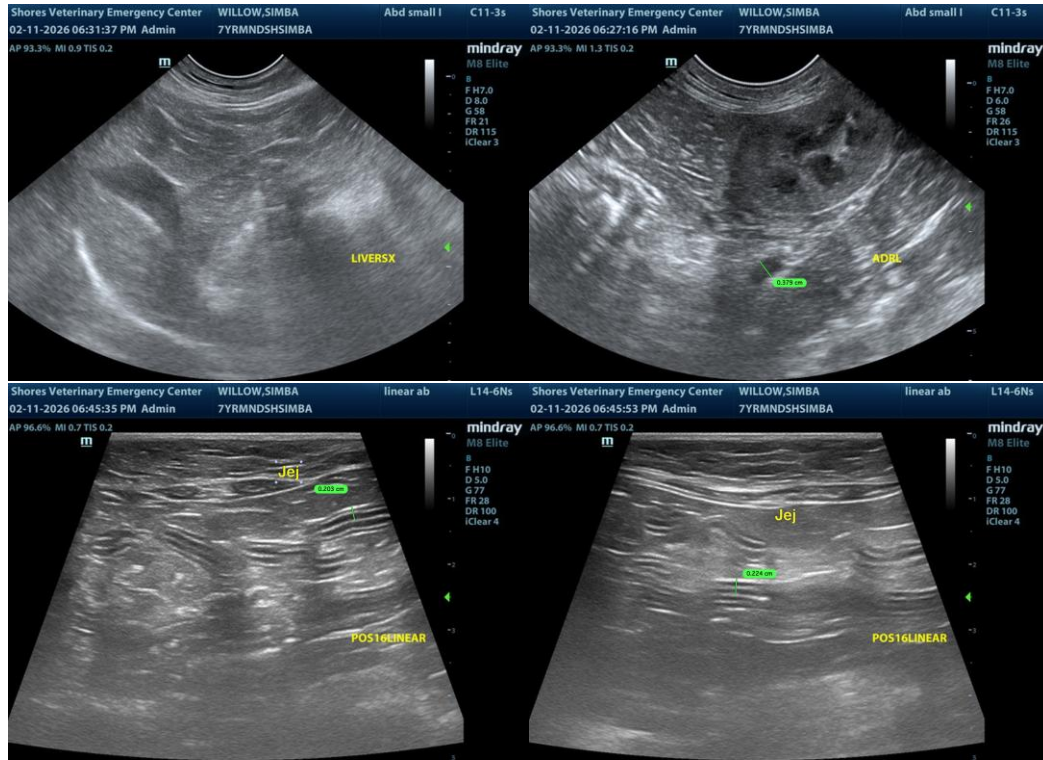

The information and recommendations provided are based on the images presented by the referring veterinarian/sonographer. No evaluation can be communicated regarding pathology that was not visible in the image/video clips provided.

INTERPRETED BY

R. McKenzie Daniel,
DVM, DABVP
(Canine and Feline)

Thank you for this referral. If the clinical or image interpretation does not parallel your findings or if I can be of any further assistance, please contact me.

IMAGING PERFORMED BY

Melissa Randolph

R. McKenzie Daniel, DVM, DABVP (Canine/Feline Practice)
info@sonopath.com

HOSPITAL NAME

Shores Veterinary
Emergency Center

REFERRING VET

Logan Law

INVOICE
23861

DATE
02/11/2026