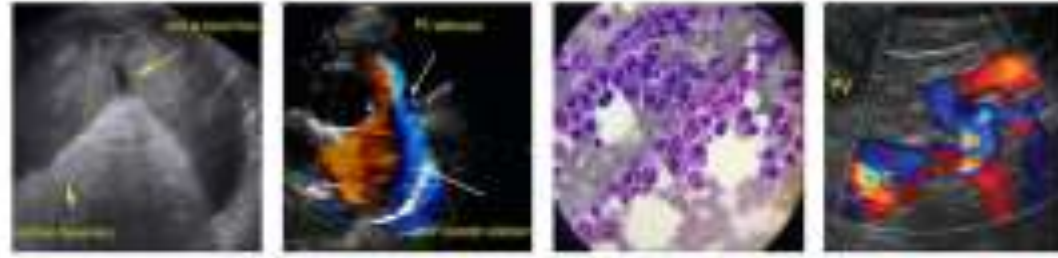

PATIENT

Chewie Pagan

SPECIES

Canine

BREED

Pekingese

SEX

Neutered Male

AGE

12 years

WEIGHT

21 Pounds

INTERPRETED BY

R. McKenzie Daniel, DVM, DABVP (Canine and Feline)

IMAGING PERFORMED BY

Rebekah Jakum, CVT ARDMS/RVT

HOSPITAL NAME

Pocono Peak VC

REFERRING VET

Dr. Norris

INVOICE

12810

DATE

12.14.2021

PRESENTING CLINICAL SIGNS

History: Inappetence

Medication: Cerenia, Entyce, Metronidazole, Pepcid

Unremarkable CBC and Chemistry panel

ULTRASONOGRAPHIC EXAMINATION OF THE ABDOMEN

Urinary System

The urinary bladder, trigone, cystourethral junction, and visible pelvic urethra to a depth of 3.0 cm exhibited normal thickness and tone. Anechoic urine was present in the lumen with no uroliths or sediment. The ureteral papillae were normal. The ureters were not visible which is normal. No evidence of inflammatory or neoplastic changes was noted.

The residual prostate was symmetrically normal in size with uniform parenchyma and slight coarse echotexture measuring 0.73 cm in diameter.

The area of the aortic trifurcation was free of pathology.

Normal size and margination were present in the kidneys. A normal 1:3 cortex / medulla ratio and normal corticomedullary definition were maintained. The echogenicity of the cortex was similar to or slightly less than normal liver parenchyma while the medulla echogenicity was hypoechoic to the cortex with no evidence of pelvic dilation. The left kidney measured 4.6 cm in length. The right kidney measured 4.2 cm in length.

Adrenal Glands

The left adrenal gland was uniform in size and contour with a uniformly hypoechoic parenchyma. The left adrenal gland measured 0.61 cm width at the caudal pole and 0.46 cm width at the cranial pole. The right adrenal gland was uniform in size and contour with a uniformly hypoechoic parenchyma. The right adrenal gland measured 0.41 cm width at the caudal pole.

Spleen

The spleen exhibited a finely textured and homogenous parenchyma which was hyperechoic to the liver and renal cortical parenchyma. The capsule was smooth and regular without apparent expansion. The splenic vasculature at the hilus was normal in volume with no evidence of congestion or thrombosis. Acute to chronic inflammatory, neoplastic, or benign parenchyma changes were not noted.

Liver/ Gallbladder

The liver was subjectively normal in size, structure, and contour. The liver parenchyma was uniform and hypoechoic to the spleen with a mild coarse echotexture. The hepatic and portal vasculature were normal in appearance without signs of congestion. The gallbladder was non-distended in size with thin walls and primarily anechoic luminal content. The cystic and common bile ducts were normal.

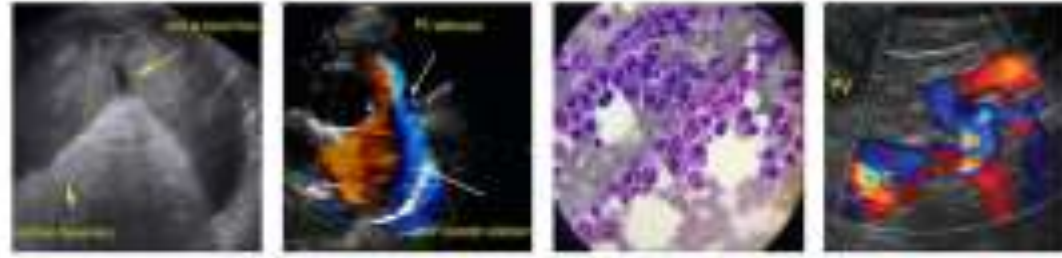

PATIENT

Chewie Pagan

SPECIES

Canine

BREED

Pekingese

SEX

Neutered Male

AGE

12 years

WEIGHT

21 Pounds

INTERPRETED BY

R. McKenzie Daniel, DVM, DABVP (Canine and Feline)

IMAGING PERFORMED BY

Rebekah Jakum, CVT ARDMS/RVT

HOSPITAL NAME

Pocono Peak VC

REFERRING VET

Dr. Norris

INVOICE

12810

DATE

12.14.2021

Gastrointestinal

The stomach exhibited generalized mild mural thickening with subjective Intact wall layering extending into the pylorus. The stomach was primarily empty with mild luminal gas. Potential for nonspecific, nonshadowing, hypoechoic echo was present in the pylorus lumen, measuring approximately 1.0 cm in width.

Mild prominent yet intact upper duodenal wall layering with mild upper duodenal ileus was present. The mid to descending duodenum, as well as the jejunum and Ileus to the level of the colon were sonographically unremarkable. The duodenum wall width measured 0.42 cm. The jejunum wall width measured 0.31 cm.

Normal visible colon wall layers were present with apparent formed feces in lumen.

Pancreas

The parenchyma of the left limb, body, and right limb of the pancreas presented isoechoic to the adjacent omental fat. A normal curvilinear capsule contour of the pancreas was present. The visible pancreatic duct was normal. No signs of active inflammation or neoplastic disease were evident.

Free Abdomen

No overt lymphadenopathy or peritoneal effusion was present.

ULTRASONOGRAPHIC FINDINGS

Primary Findings

- Mildly thickened stomach and probable upper duodenum with mild upper duodenal stasis, possible nonspecific, non-shadowing, pyloric echo

INTERPRETATION OF THE FINDINGS & FURTHER RECOMMENDATIONS

The presentation of the stomach and upper duodenum may indicate gastritis and upper duodenitis with concurrent mild upper duodenal stasis. The possibility of emerging infiltrative gastric or upper duodenal mural disease cannot be definitively excluded. Likewise, the possibility of a nonspecific yet non-shadowing subjectively nonobstructive echo within the pylorus lumen, although not definitive, may be possible. Ideally, upper duodenal endoscopy for further assessment and potential for biopsies is recommended.

Although considered unlikely, resting cortisol to rule out occult Addison's Disease prior to potential endoscopy would be warranted.

Empirically, some or all of the following protocol is recommended with as-needed GI support.

A clinical trial of **Zithromax (*Dogs:*** 5-10 mg/kg p.o. q24h. May increase dosing interval to q48h after 3-5 days of treatment)**, Metronidazole** (10-20 mg/kg p.o. b.i.d.), **Pepcid** (0.5-1 mg/kg s.i.d.) and **Sucralfate** (0.5-2 g/dog PO) or **Omeprazole** (1 mg/kg p.o. s.i.d.) over the next 3 weeks along with a **novel-protein or hydrolyzed diet** with slurry feeding b.i.d./t.i.d. over the next 2-4 days and then increase to canned diet bid. Dry food should be avoided over the next 4 weeks. A recheck sonogram to assess GI improvement or progression would be ideal in 4 weeks.

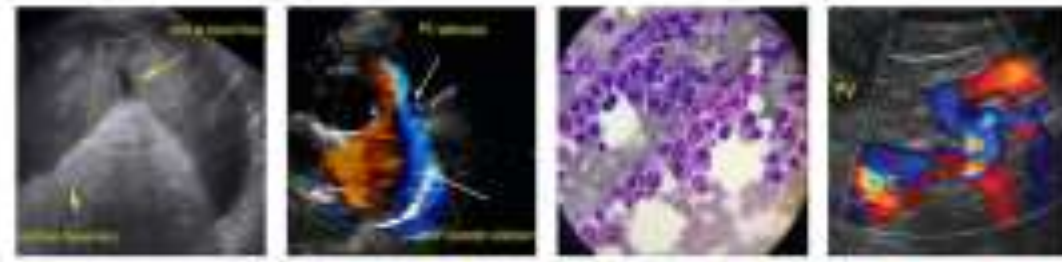

PATIENT

Chewie Pagan

SPECIES

Canine

BREED

Pekingese

SEX

Neutered Male

AGE

12 years

WEIGHT

21 Pounds

INTERPRETED BY

R. McKenzie Daniel, DVM, DABVP (Canine and Feline)

IMAGING PERFORMED BY

Rebekah Jakum, CVT ARDMS/RVT

HOSPITAL NAME

Pocono Peak VC

REFERRING VET

Dr. Norris

INVOICE

12810

DATE

12.14.2021

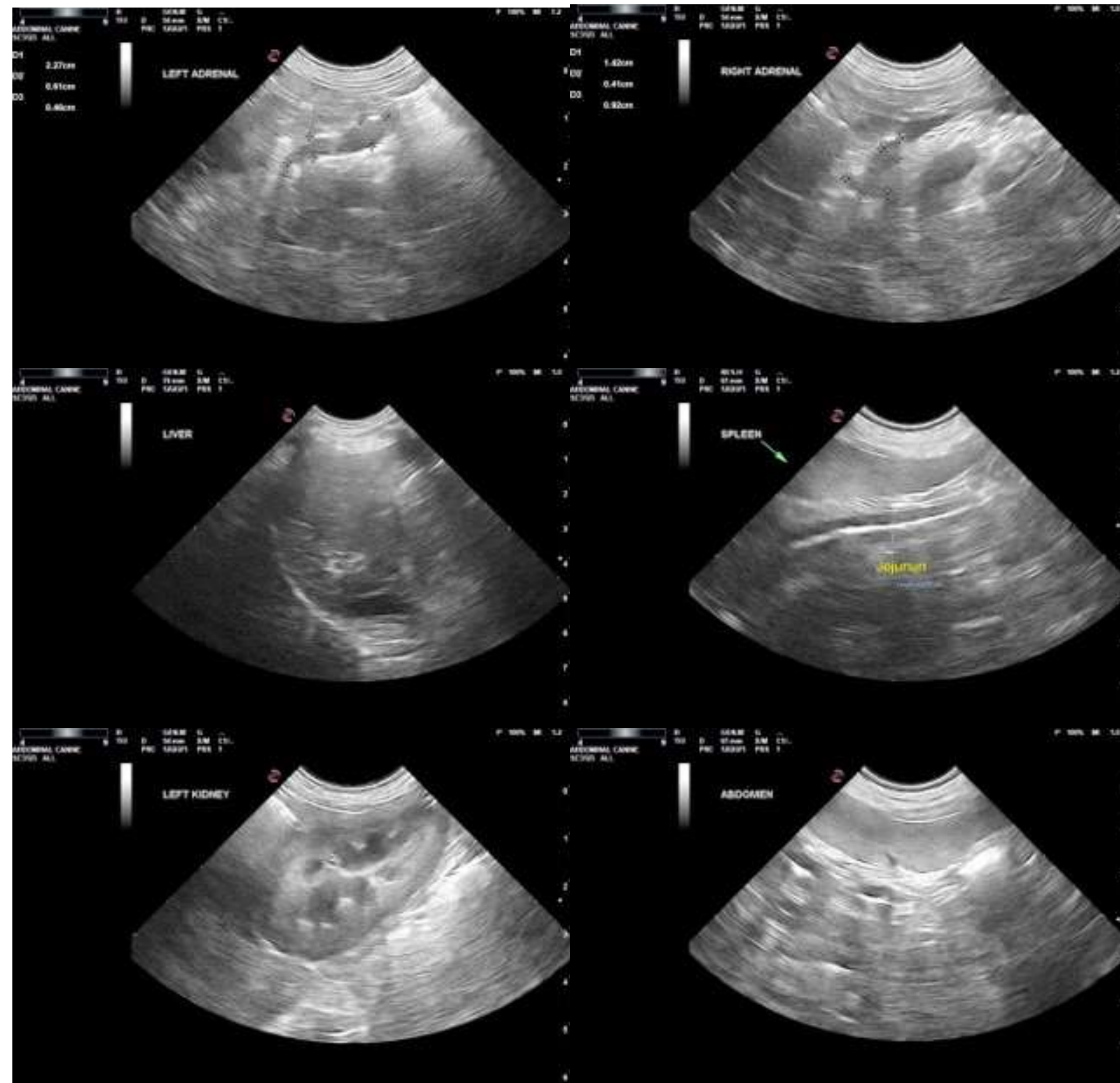

Pennsylvania Mobile
VETERINARY ULTRASOUND SERVICES
IMAGING PERFORMED BY
PAMobileVet.com 443-794-4700

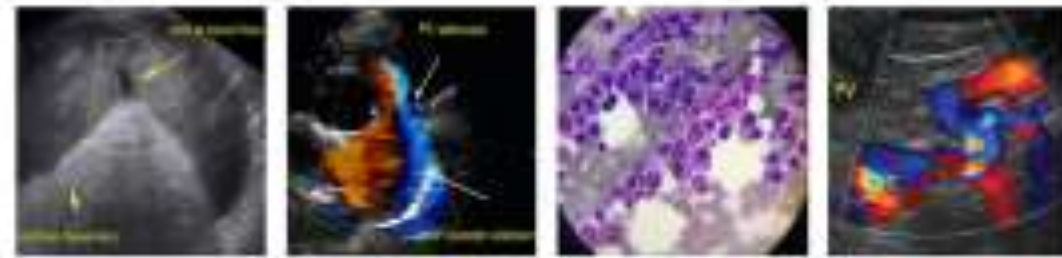

SonoPath
Clinical Sonography & Telecytology
EDUCATIONAL TELECONSULTATION SERVICES™
1-800-838-4268 info@sonopath.com SonoPath.com

PATIENT

Chewie Pagan

SPECIES

Canine

BREED

Pekingese

SEX

Neutered Male

AGE

12 years

WEIGHT

21 Pounds

INTERPRETED BY

R. McKenzie Daniel, DVM, DABVP (Canine and Feline)

IMAGING PERFORMED BY

Rebekah Jakum, CVT ARDMS/RVT

HOSPITAL NAME

Pocono Peak VC

REFERRING VET

Dr. Norris

INVOICE

12810

DATE

12.14.2021

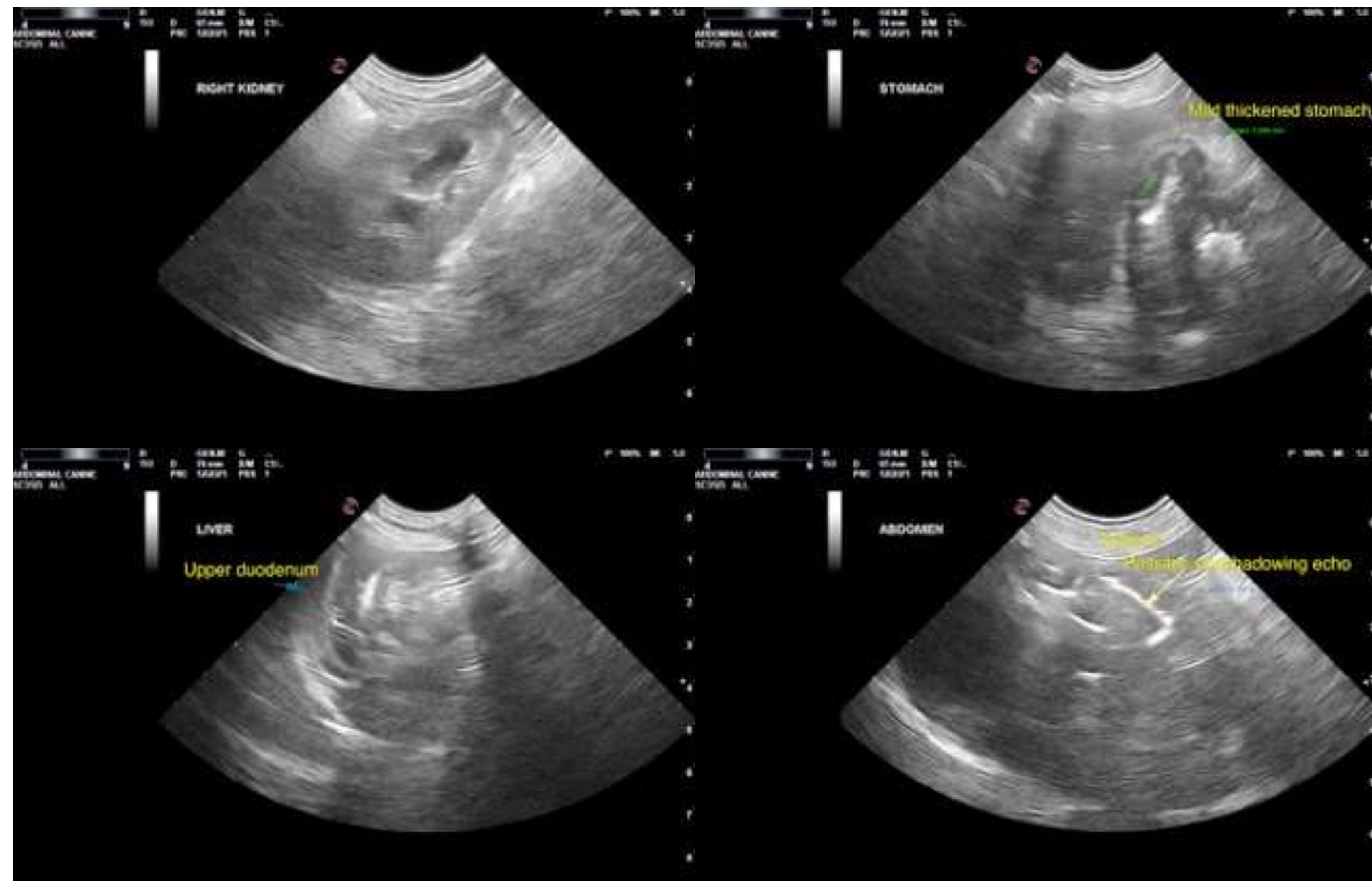

The information and recommendations provided are based on the images presented by the referring veterinarian. No evaluation can be communicated regarding pathology that was not visible in the image/video clips provided.

Thank you for this referral. If the clinical or image interpretation does not parallel your findings or if I can be of any further assistance please contact me.

R. McKenzie Daniel, DVM, DABVP (Canine/Feline Practice)
mac.daniel@sonopath.com