



PATIENT

Lily Sullivan

PRESENTING CLINICAL SIGNS

History: Decreased appetite, healthy on PE

SPECIES

Canine

Abnormal PE/Chem/CBC/UA Results: ALT 494, ALP 930, GGT 26

BREED

Labrador Retriever Mix

ULTRASONOGRAPHIC EXAMINATION OF THE ABDOMEN

SEX

Female Spayed

Urinary System

The urinary bladder, trigone, cystourethral junction, and visible pelvic urethra to a depth of 3.0 cm exhibited normal thickness and tone. Anechoic urine was present in the lumen with no uroliths or sediment. The ureteral papillae were normal. The ureters were not visible which is normal. No evidence of inflammatory or neoplastic changes were noted.

AGE

5 years

The area of the aortic trifurcation was free of pathology.

WEIGHT

N/A

Normal size and margination was present in the kidneys. A normal 1:3 cortex / medulla ratio and normal corticomedullary definition were maintained. The echogenicity of the cortex was similar to or slightly less than normal liver parenchyma while the medulla echogenicity was hypoechoic to the cortex with no evidence of pelvic dilation. The left kidney measured 6.6 cm in length. The right kidney measured 6.7 cm in length.

INTERPRETED BY

R. McKenzie Daniel,
 DVM, DABVP
 (Canine and Feline)

Adrenal Glands

The left adrenal gland was uniform in size and contour with a uniformly hypoechoic parenchyma. The left adrenal gland measured 0.61 cm width at the caudal pole. The right adrenal gland was uniform in size and contour with a uniformly hypoechoic parenchyma. The right adrenal gland measured 0.64 cm width at the caudal pole.

IMAGING PERFORMED BY

Meghan Morse, LVT,
 CVT

Spleen

The spleen exhibited a finely textured and homogenous parenchyma which was hyperechoic to the liver and renal cortical parenchyma. The capsule was smooth and regular without apparent expansion. The splenic vasculature at the hilus was normal in volume with no evidence of congestion or thrombosis. Acute to chronic inflammatory, neoplastic, or benign parenchyma changes were not noted.

HOSPITAL NAME

Family VS

Liver

The liver presented mildly enlarged in size. The parenchyma of the liver was subjectively normal in echogenicity compared to the spleen and renal cortices. The liver parenchyma was uniform with a mildly coarse echotexture. The capsule of the liver was symmetrically rounded to mildly swollen in margination. The hepatic and portal vasculature were normal in appearance without signs of congestion. The gallbladder was non-distended in size with primarily anechoic luminal content. The cystic and common bile ducts were normal.

REFERRING VET

Dr. Piehler

INVOICE

12915

DATE

12/11/25

Gastrointestinal

The stomach presented intact mildly thickened wall with mild retained anechoic to echogenic fluid and mild lumen gas. Gastric body wall measured 0.75 cm. Pylorus wall measured 0.65 cm. No evidence of obstructive pyloric mural pathology.



PATIENT

Lily Sullivan

The small intestine presented intact wall layering with 1:3 muscularis/mucosa ratio. The lumen of the small intestine was empty with no signs of ileus, obstruction or foreign material.

Normal visible colon wall layers were present with apparent formed feces in lumen.

SPECIES

Canine

Pancreas

The area of the pancreas was sonographically normal.

BREED

Labrador Retriever Mix

Free Abdomen

No overt lymphadenopathy or peritoneal effusion was present.

SEX

Female Spayed

ULTRASONOGRAPHIC FINDINGS

- Nonspecific hepatopathy – subjective benign
- Sonographically normal gallbladder
- Mild hypomotile gastritis
- Normal empty small intestine
- Normal area of pancreas
- Sonographically unremarkable bilateral adrenal glands

AGE

5 years

WEIGHT

N/A

INTERPRETATION OF THE FINDINGS & FURTHER RECOMMENDATIONS

The appearance of the liver was nonspecific but most consistent with benign hepatopathy. Considerations for the liver may include benign vacuolar hepatopathy, inflammatory/infectious/immune mediated disease, hyperplasia, hematopoiesis, toxic hepatopathy (i.e. copper), other with neoplasia thought less likely. Ultrasound guided FNA of the liver using a 25-gauge needle and assuming normal coagulation parameters would be warranted for screening cytology. Hepato-supportive medications such as Denamarin or Vitamin E as well as Ursodiol due to its antioxidant and immunomodulatory effects within the liver would be warranted, although these medications may not result in decreased hepatic enzyme levels. Leptospirosis titers / PCR may be considered if clinically indicated. Core or surgical biopsy likely required for definitive diagnosis. Empirical therapy for hypomotile gastritis with clinical monitoring is recommended. A spec cPL to assess for mild pancreatitis which may present sonographically normal as a contributing factor may be considered.

INTERPRETED BY

R. McKenzie Daniel, DVM, DABVP
(Canine and Feline)

IMAGING PERFORMED BY

Meghan Morse, LVT, CVT

HOSPITAL NAME

Family VS

REFERRING VET

Dr. Piehler

INVOICE

12915

DATE

12/11/25





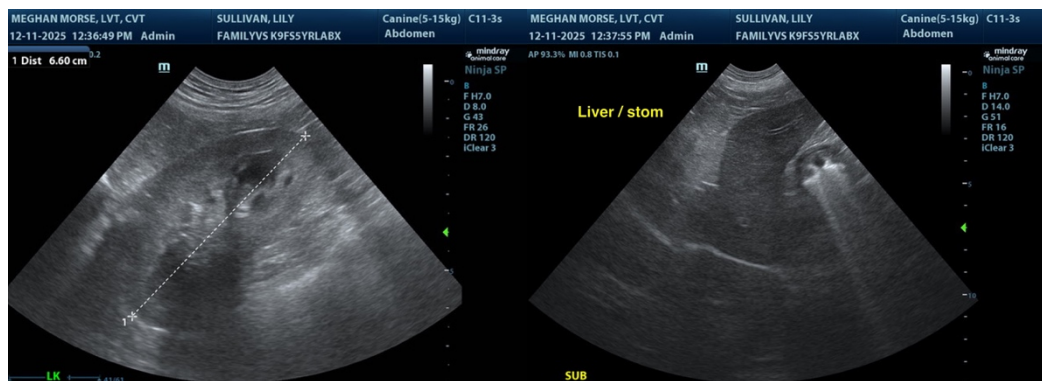

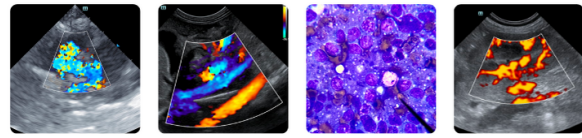

PATIENT

Lily Sullivan

SPECIES

Canine

BREED

Labrador Retriever Mix

SEX

Female Spayed

AGE

5 years

WEIGHT

N/A

INTERPRETED BY

R. McKenzie Daniel,
 DVM, DABVP
 (Canine and Feline)

IMAGING PERFORMED BY

Meghan Morse, LVT,
 CVT

HOSPITAL NAME

Family VS

REFERRING VET

Dr. Piehler

INVOICE

12915

DATE

12/11/25





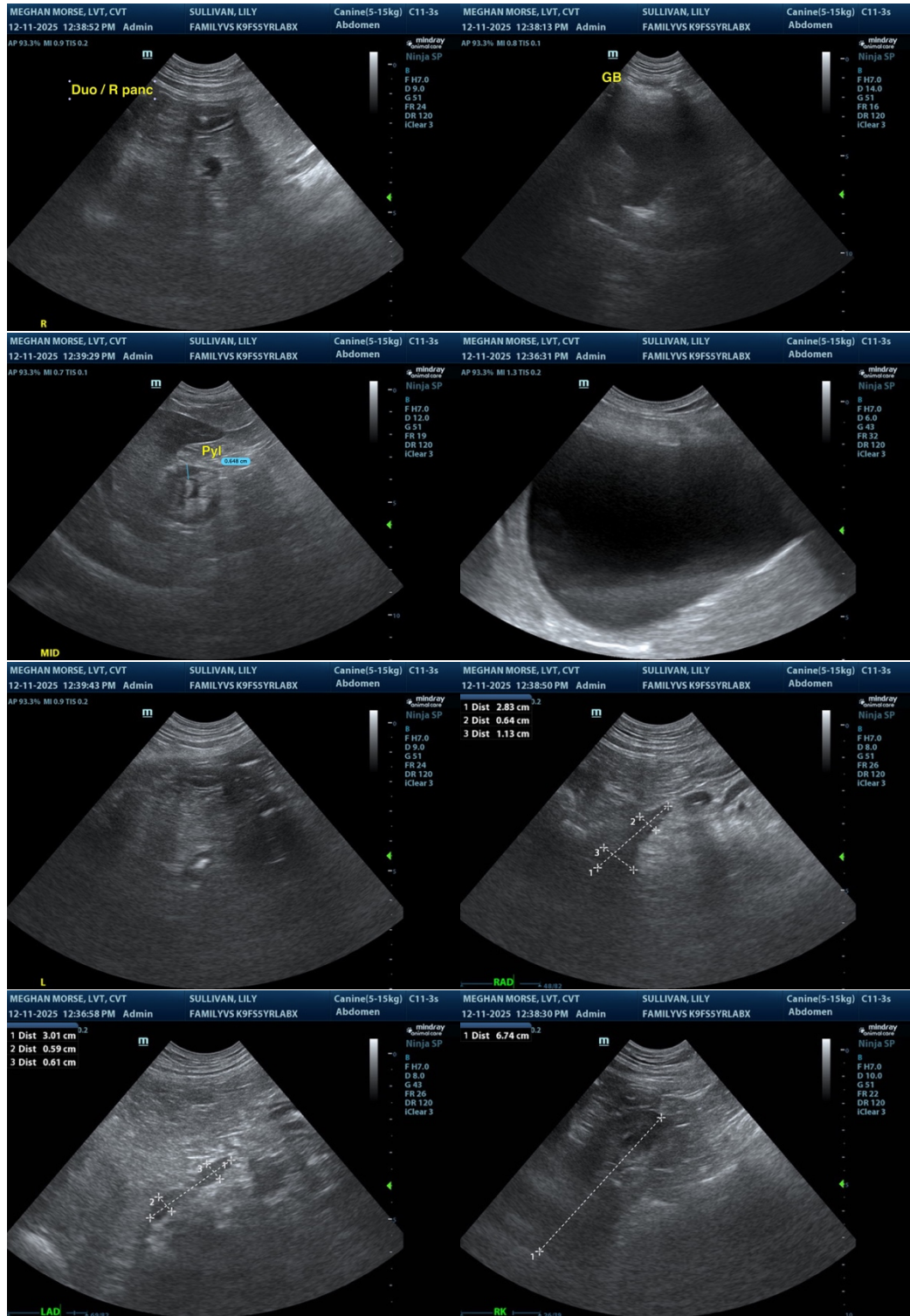

PATIENT

Lily Sullivan

SPECIES

Canine

BREED

Labrador Retriever Mix

SEX

Female Spayed

AGE

5 years

WEIGHT

N/A

INTERPRETED BY

R. McKenzie Daniel, DVM, DABVP
 (Canine and Feline)

IMAGING PERFORMED BY

Meghan Morse, LVT, CVT

HOSPITAL NAME

Family VS

REFERRING VET

Dr. Piehler

INVOICE

12915

DATE

12/11/25



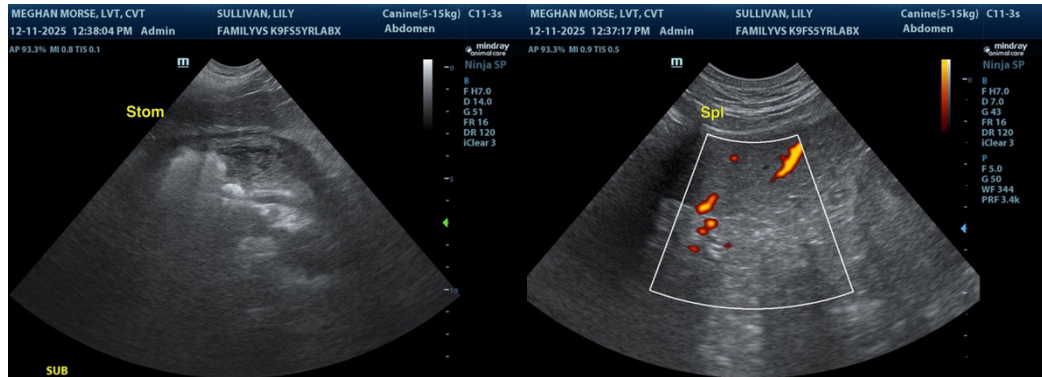

The information and recommendations provided are based on the images presented by the referring veterinarian/sonographer. No evaluation can be communicated regarding pathology that was not visible in the image/video clips provided.

Thank you for this referral. If the clinical or image interpretation does not parallel your findings or if I can be of any further assistance, please contact me.

R. McKenzie Daniel, DVM, DABVP (Canine / Feline Practice)

info@sonopath.com