Pennsylvania Mobile
VETERINARY ULTRASOUND SERVICES
IMAGING PERFORMED BY
PAMobileVet.com 443-794-4700

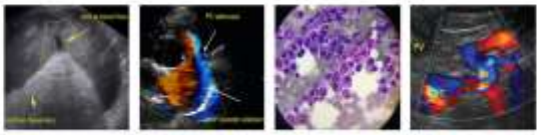

SonoPath
Clinical Sonography & Telecytology
EDUCATIONAL TELECONSULTATION SERVICES™
1-800-838-4268 info@sonopath.com SonoPath.com

PATIENT

Haley Zimmerman

SPECIES

Canine

BREED

Mix

SEX

FS

AGE

10 years

WEIGHT

41 Pounds

INTERPRETED BY

R. McKenzie Daniel, DVM, DABVP (Canine and Feline)

IMAGING PERFORMED BY

Rebekah Jakum, CVT ARDMS/RVT

HOSPITAL NAME

White Haven VH

REFERRING VET

Dr. Sobieray

INVOICE

12503

DATE

11.1.2021

PRESENTING CLINICAL SIGNS

History: Chronic PU/PD, hypothyroid, leaking urine, hyposthenuric, isothenuric, history of bladder stones

Medication: Thyroxine, Proin, Carprofen

Unremarkable CBC/Chemistry panel

Urinalysis- Specific gravity 1.013, negative protein and glucose

ULTRASONOGRAPHIC EXAMINATION OF THE ABDOMEN

Urinary System

The urinary bladder, trigone, cystourethral junction, and visible pelvic urethra to a depth of 3.0 cm exhibited subjectively normal structure and tone. Anechoic urine was present in the lumen with no uroliths, sediment, or calculi. The ureteral papillae were normal. The ureters were not visible which is normal. No evidence of inflammatory or neoplastic changes was noted.

The area of the aortic trifurcation was free of pathology.

Normal size and margination were present in the kidneys. A normal 1:3 cortex / medulla ratio was maintained. The medulla and cortices were uniform in texture with some increased echogenicity and mild loss of corticomedullary symmetry and definition expected for the age of the patient. No evidence of pyelectasia was present. The left kidney measured 6.2 cm in length. The right kidney measured 6.2 cm in length.

Adrenal Glands

The bilateral adrenal glands were normal in size. Mild parenchyma heterogeneity and mild capsule asymmetry was present without suspicion for overt neoplasia. The left adrenal gland measured 2.0 cm length x 0.68 cm width at the caudal pole. The right adrenal gland measured 2.1 cm length x 0.47 cm width at the caudal pole. No evidence of adrenal hyperplasia or tumors was noted.

Spleen

The spleen exhibited primarily finely textured parenchyma which was hyperechoic to the liver and renal cortical parenchyma. Mild generalized parenchyma heterogeneity was present. Focal areas of well-demarcated hyperechoic medial parenchyma adjacent to the medial capsule were noted. These areas are likely consistent with benign changes such as myelolipomas, nodular hyperplasia, previous infarction or focal areas of capsular fibrosis. The splenic vasculature at the hilus was normal in volume with no evidence of congestion or thrombosis. The parenchymal heterogeneity is likely consistent with benign changes such as extramedullary hematopoiesis or age-related remodeling with minor potential for inflammatory or neoplastic disease.

Liver/ Gallbladder

The liver was subjectively normal in size, structure, and contour. The liver parenchyma was uniform and hypoechoic to the spleen with a mild coarse echotexture. The hepatic and portal vasculature were normal in appearance without signs of congestion. The gallbladder was non-distended in size with thin walls and primarily anechoic luminal content. The cystic and common bile ducts were normal.

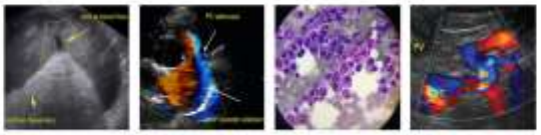

PATIENT

Haley Zimmerman

SPECIES

Canine

BREED

Mix

SEX

FS

AGE

10 years

WEIGHT

41 Pounds

INTERPRETED BY

R. McKenzie Daniel, DVM, DABVP (Canine and Feline)

IMAGING PERFORMED BY

Rebekah Jakum, CVT ARDMS/RVT

HOSPITAL NAME

White Haven VH

REFERRING VET

Dr. Sobieray

INVOICE

12503

DATE

11.1.2021

Gastrointestinal

The stomach presented intact wall layering with a normal wall layer ratio. The lumen of the stomach was empty with no signs of ileus, obstruction, or foreign material.

The small intestine presented intact wall layering with 1:3 muscularis/mucosa ratio. The lumen of the small intestine was empty with no signs of ileus, obstruction, or foreign material.

Normal visible colon wall layers were present with apparent formed feces in lumen.

Pancreas

The parenchyma of the left limb, body, and right limb of the pancreas presented isoechoic to the adjacent omental fat. A normal curvilinear capsule contour of the pancreas was present. The visible pancreatic duct was normal. No signs of active inflammation or neoplastic disease were evident.

Free Abdomen

No overt lymphadenopathy or peritoneal effusion was present.

ULTRASONOGRAPHIC FINDINGS

Primary Findings

- Mild chronic renal changes
- Sonographically unremarkable urinary bladder and visible proximal urethra

INTERPRETATION OF THE FINDINGS & FURTHER RECOMMENDATIONS

Overall, largely geriatric abdomen without evidence of significant visceral, specifically urinary tract or adrenal pathology.

Potential for renal insufficiency may be considered, given the lack of additional visceral pathology. Even though the urinalysis was relatively benign, aside from decreased specific gravity, further renal staging to include urine C/S and baseline urine protein: creatinine ratio on sterile urine sample is warranted.

For an additional charge, internal medicine consult can be utilized through Sonopath.com. You can select the internal medicine drop down at http://spa.sonopath.com/.

One of the world's top internists & SonoPath associate Dr. Remo Lobetti BVSc, MMedVet, PhD, DECVIM can evaluate your case through SonoPath. https://sonopath.com/resources/sonopath-services/internal-medicine-teleconsultation-services

Pennsylvania Mobile
VETERINARY ULTRASOUND SERVICES
IMAGING PERFORMED BY
PAMobileVet.com 443-794-4700

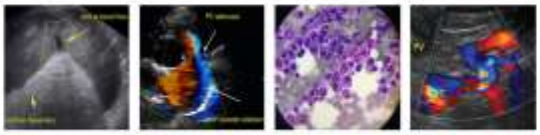

SonoPath
Clinical Sonography & Telecytology
EDUCATIONAL TELECONSULTATION SERVICES™
1-800-838-4268 info@sonopath.com SonoPath.com

PATIENT

Haley Zimmerman

SPECIES

Canine

BREED

Mix

SEX

FS

AGE

10 years

WEIGHT

41 Pounds

INTERPRETED BY

R. McKenzie Daniel, DVM, DABVP (Canine and Feline)

IMAGING PERFORMED BY

Rebekah Jakum, CVT ARDMS/RVT

HOSPITAL NAME

White Haven VH

REFERRING VET

Dr. Sobieray

INVOICE

12503

DATE

11.1.2021

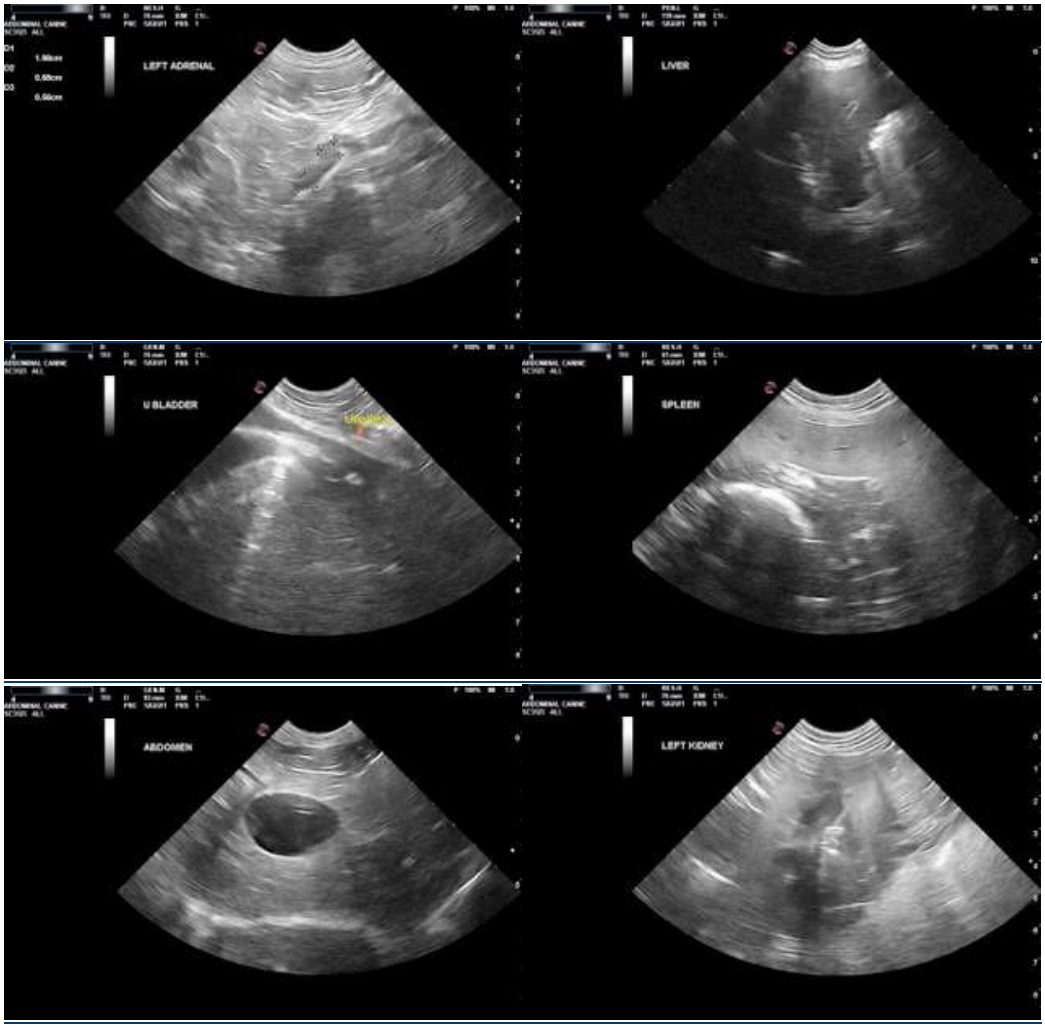

Pennsylvania Mobile
VETERINARY ULTRASOUND SERVICES
IMAGING PERFORMED BY
PAMobileVet.com 443-794-4700

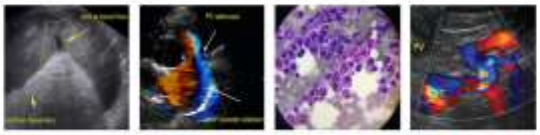

SonoPath
Clinical Sonography & Telecytology
EDUCATIONAL TELECONSULTATION SERVICES™
1-800-838-4268 info@sonopath.com SonoPath.com

PATIENT

Haley Zimmerman

SPECIES

Canine

BREED

Mix

SEX

FS

AGE

10 years

WEIGHT

41 Pounds

INTERPRETED BY

R. McKenzie Daniel, DVM, DABVP (Canine and Feline)

IMAGING PERFORMED BY

Rebekah Jakum, CVT ARDMS/RVT

HOSPITAL NAME

White Haven VH

REFERRING VET

Dr. Sobieray

INVOICE

12503

DATE

11.1.2021

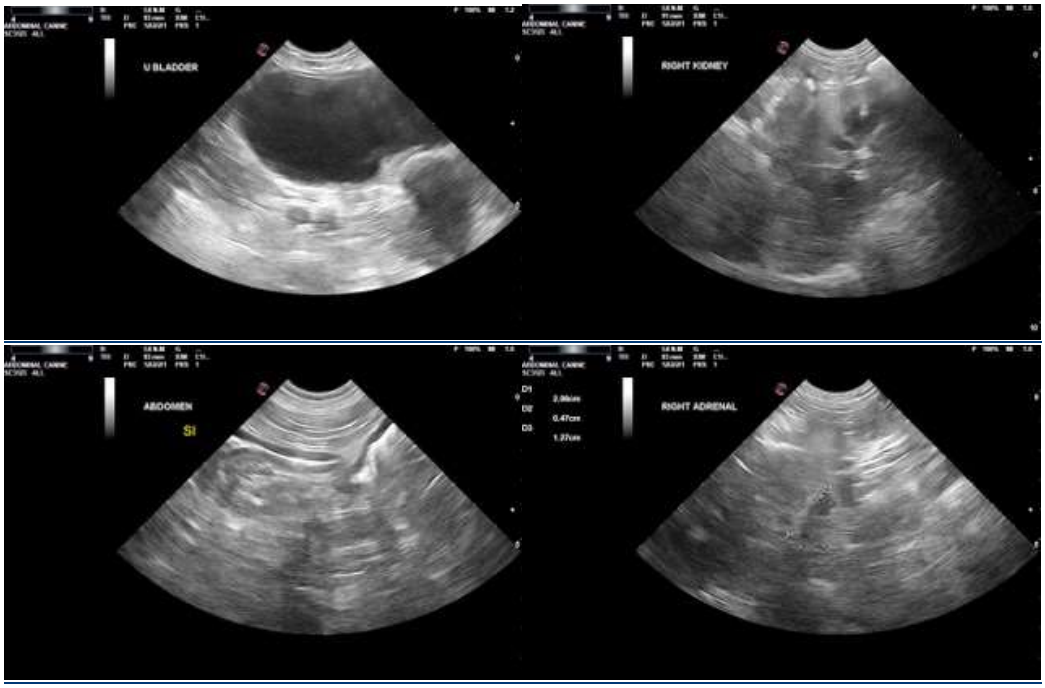

The information and recommendations provided are based on the images presented by the referring veterinarian. No evaluation can be communicated regarding pathology that was not visible in the image/video clips provided.

Thank you for this referral. If the clinical or image interpretation does not parallel your findings or if I can be of any further assistance please contact me.

R. McKenzie Daniel, DVM, DABVP (Canine/Feline Practice)
mac.daniel@sonopath.com