



PATIENT

Zoey Strange

SPECIES

Feline

BREED

DSH

SEX

Female Spayed

AGE

6y

WEIGHT

7 lbs

INTERPRETED BY

R. McKenzie Daniel,
DVM, DABVP
(Canine and Feline)

IMAGING PERFORMED BY

Rodriguez

HOSPITAL NAME

Foxfield VS

REFERRING VET

Rodriguez

INVOICE

13109

DATE

1/21/26

PRESENTING CLINICAL SIGNS

History:

- Wt loss, Intermittent vomiting.

Abnormal PE/Chem/CBC/UA Results: Pending

ULTRASONOGRAPHIC EXAMINATION OF THE ABDOMEN

Urinary System

The urinary bladder, trigone, cystourethral junction, and visible pelvic urethra to a depth of 2.0 cm exhibited normal thickness and tone. Anechoic urine was present in the lumen with no uroliths or sediment. The ureteral papillae were normal. The ureters were not visible which is normal. No evidence of inflammatory or neoplastic changes were noted.

The area of the aortic trifurcation was free of pathology.

Normal size and margination was present in the kidneys. A normal 1:3 cortex / medulla ratio and normal corticomedullary definition were maintained. The echogenicity of the cortex was similar to or slightly less than normal liver parenchyma while the medulla echogenicity was hypoechoic to the cortex with no evidence of pelvic dilation. The left kidney measured 3.7 cm in length. The right kidney measured 3.7 cm in length.

Adrenal Glands

The left and right adrenal glands were not definitively visualized exhibiting no obvious pathology.

Spleen

Generalized splenomegaly primarily owing to irregularly expansive, mixed echogenic nodular mass measuring ~6.0 cm x 4.0 cm.

Liver

The liver was subjectively normal in size, structure, and contour. The liver parenchyma was uniform and hypoechoic to the spleen with a mild coarse echotexture. The hepatic and portal vasculature were normal in appearance without signs of congestion. The gallbladder was non-distended in size with thin walls and primarily anechoic luminal content. The cystic and common bile ducts were normal.

Gastrointestinal

The stomach presented intact wall layering with a normal wall layer ratio. The lumen of the stomach was empty with no signs of ileus, obstruction or foreign material.

The small intestine presented intact wall layering with 1:3 muscularis/mucosa ratio. The lumen of the small intestine was empty with no signs of ileus, obstruction or foreign material.

Normal visible colon wall layers were present with apparent formed feces in lumen.



PATIENT

Zoey Strange

SPECIES

Feline

BREED

DSH

SEX

Female Spayed

AGE

6y

WEIGHT

7 lbs

INTERPRETED BY

R. McKenzie Daniel,
DVM, DABVP
(Canine and Feline)

IMAGING PERFORMED BY

Rodriguez

HOSPITAL NAME

Foxfield VS

REFERRING VET

Rodriguez

INVOICE

13109

DATE

1/21/26

Pancreas

The area of the pancreas was sonographically normal.

Free Abdomen

Mildly enlarged non-homogeneous colic lymph nodes were present with an example measuring 0.84 cm in diameter. Mild surrounding hyperechoic perisplenic omentum and no evidence of peritoneal effusion present.

Heart

Rapid view of the heart revealed no evidence of pericardial masses or effusion in the visible window.

ULTRASONOGRAPHIC FINDINGS

- Splenic mass
- Sonographically normal liver, gallbladder
- Normal visualized gastrointestinal tract
- Mild colic lymphadenopathy

INTERPRETATION OF THE FINDINGS & FURTHER RECOMMENDATIONS

Although histopathology is required for definitive diagnosis, the splenic mass is most suggestive of neoplasia such as sarcoma or other. Benign pathologies are possible yet considered less likely. No overt sonographic evidence of intraabdominal major organ, lymphatic or cardiac macro-metastasis. Potential for macro-metastasis cannot be definitively excluded. If no evidence of pathology on 3-view chest radiographs, splenectomy with gross inspection of the peritoneal cavity including the gastrointestinal tract is warranted.





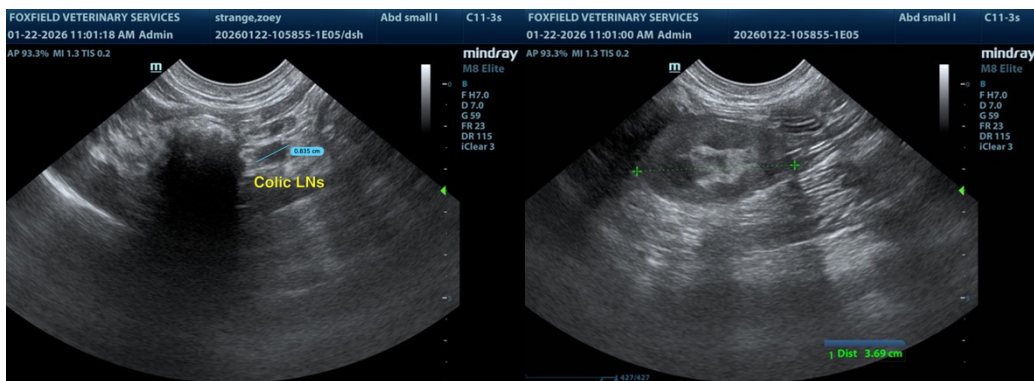

PATIENT

Zoey Strange

SPECIES

Feline

BREED

DSH

SEX

Female Spayed

AGE

6y

WEIGHT

7 lbs

INTERPRETED BY

R. McKenzie Daniel,
DVM, DABVP
(Canine and Feline)

IMAGING PERFORMED BY

Rodriguez

HOSPITAL NAME

Foxfield VS

REFERRING VET

Rodriguez

INVOICE

13109

DATE

1/21/26





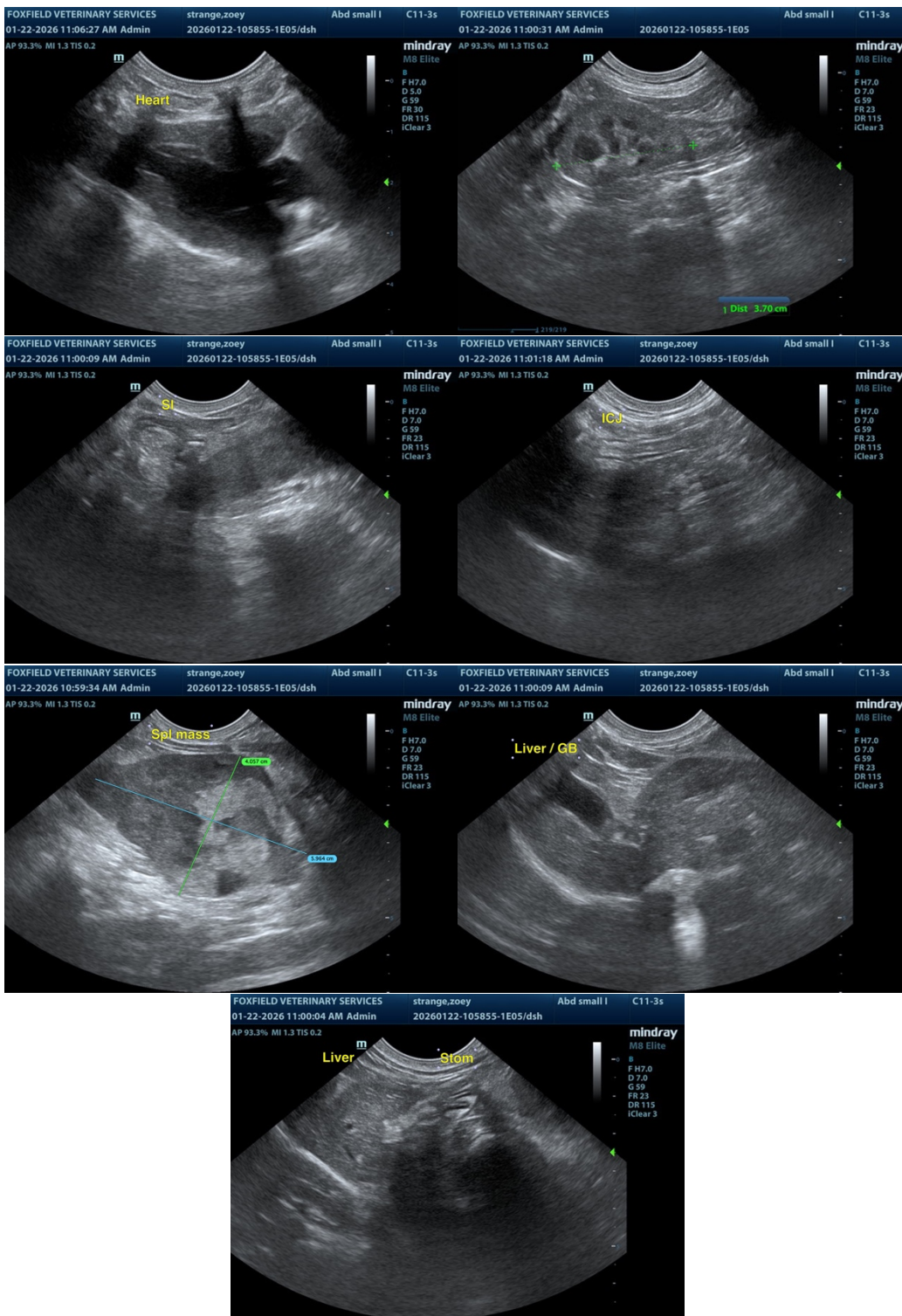

PATIENT

Zoey Strange

SPECIES

Feline

BREED

DSH

SEX

Female Spayed

AGE

6y

WEIGHT

7 lbs

INTERPRETED BY

R. McKenzie Daniel,
DVM, DABVP
(Canine and Feline)

IMAGING PERFORMED BY

Rodriguez

HOSPITAL NAME

Foxfield VS

REFERRING VET

Rodriguez

INVOICE

13109

DATE

1/21/26

The information and recommendations provided are based on the images presented by the referring veterinarian/sonographer. No evaluation can be communicated regarding pathology that was not visible in the image/video clips provided.

Thank you for this referral. If the clinical or image interpretation does not parallel your findings or if I can be of any further assistance, please contact me.

R. McKenzie Daniel, DVM, DABVP (Canine / Feline Practice)

info@sonopath.com