



**PATIENT**

Harloe Procychn

**SPECIES**

Canine

**BREED**

French Bull Dog

**SEX**

FS

**AGE**

6 yrs

**WEIGHT**

11 kg

**INTERPRETED BY**

R. McKenzie Daniel,  
DVM, DABVP  
(Canine and Feline)

**IMAGING PERFORMED BY**

Dr. Belan

**HOSPITAL NAME**

Beddington AH

**REFERRING VET**

Dr. Bahadur

**INVOICE**

15863

**DATE**

1/18/23

**PRESENTING CLINICAL SIGNS**

Elevation of liver enzymes and bile acids

Abnormal PE/Chem/CBC/UA Results: Slight elevation of liver enzymes and bile acids on pre dental blood work

**ULTRASONOGRAPHIC EXAMINATION OF THE ABDOMEN**

**Urinary System**

The urinary bladder, trigone, and cystourethral junction exhibited normal thickness and tone. Anechoic urine was present in the lumen with no sediment or calculi. The ureteral papillae were normal. The ureters were not visible which is normal. No evidence of inflammatory or neoplastic changes was noted.

The area of the aortic trifurcation was free of pathology.

Normal size and margination were present in the kidneys. A normal 1:3 cortex / medulla ratio and normal corticomedullary definition were maintained. The echogenicity of the cortex was similar to or slightly less than normal liver parenchyma while the medulla echogenicity was hypoechoic to the cortex with no evidence of pelvic dilation. No evidence of renomegaly or mineralization. The left kidney measured 4.6 cm in length. The right kidney measured 4.6 cm in length.

**Adrenal Glands**

The left adrenal gland was uniform in size and contour with a uniformly hypoechoic parenchyma. The left adrenal gland measured 0.46 cm width at the caudal pole and 0.39 cm width at the cranial pole. The right adrenal gland was uniform in size and contour with a uniformly hypoechoic parenchyma. The right adrenal gland measured 0.43 cm width at the caudal pole and 0.46 cm width at the cranial pole.

**Spleen**

The spleen exhibited a finely textured and homogenous parenchyma which was hyperechoic to the liver and renal cortical parenchyma. The capsule was smooth and regular without apparent expansion. The splenic vasculature at the hilus was normal in volume with no evidence of congestion or thrombosis. Acute to chronic inflammatory, neoplastic, or benign parenchyma changes were not noted.

**Liver/ Gallbladder**

The liver was subjectively normal in size, structure, and contour. The liver parenchyma was uniform and hypoechoic to the spleen with a mild coarse echotexture. The hepatic and portal vasculature were normal in appearance without signs of congestion. Normal to adequate hepatic vascular volume was noted. The visualized portal vein exhibited subjective normal volume comparable to the adjacent caudal vena cava. The portal vein and caudal vena cava both measured approximately 0.68 cm in diameter. The gallbladder was non-distended in size with thin walls and primarily anechoic luminal content. The cystic and common bile ducts were normal.

**Gastrointestinal**

The stomach presented intact wall layering with a normal wall layer ratio. The lumen of the stomach was empty with no signs of ileus, obstruction, or foreign material.



**PATIENT**

Harloe Procychn

**SPECIES**

Canine

**BREED**

French Bull Dog

**SEX**

FS

**AGE**

6 yrs

**WEIGHT**

11 kg

**INTERPRETED BY**

R. McKenzie Daniel,  
DVM, DABVP  
(Canine and Feline)

**IMAGING PERFORMED BY**

Dr. Belan

**HOSPITAL NAME**

Beddington AH

**REFERRING VET**

Dr. Bahadur

**INVOICE**

15863

**DATE**

1/18/23

The small intestine presented intact wall layering with 1:3 muscularis/mucosa ratio. The lumen of the small intestine was empty with no signs of ileus, obstruction, or foreign material.

Normal visible colon wall layers were present with apparent formed feces in lumen.

**Pancreas**

The parenchyma of the left limb, body, and right limb of the pancreas presented isoechoic to the adjacent omental fat. A normal curvilinear capsule contour of the pancreas was present. The visible pancreatic duct was normal. No signs of active inflammation or neoplastic disease were evident.

**Free Abdomen**

No overt lymphadenopathy or peritoneal effusion was present.

**ULTRASONOGRAPHIC FINDINGS**

- Low-grade benign hepatopathy

**INTERPRETATION OF THE FINDINGS & FURTHER RECOMMENDATIONS**

No sonographic evidence of significant visceral pathology including no evidence of intrahepatic or extrahepatic shunting. Low-grade primary hepatic parenchymal disease i.e., vacuolar hepatopathy, inflammatory hepatopathy, or other. Potential for portal hypoplasia / microvascular dysplasia is considered less likely, yet cannot be definitively excluded.

Further assessment may include hepatic FNA cytology with potential identification of Inflammatory cell type if present. Core surgical biopsy is likely required for a definitive diagnosis.

Hepatosupportive medications including Denamarin with continued monitoring of hepatic response are recommended. No anesthetic contraindications assuming no evidence of hepatic dysfunction, i.e., normal BUN, glucose, albumin, and cholesterol levels.





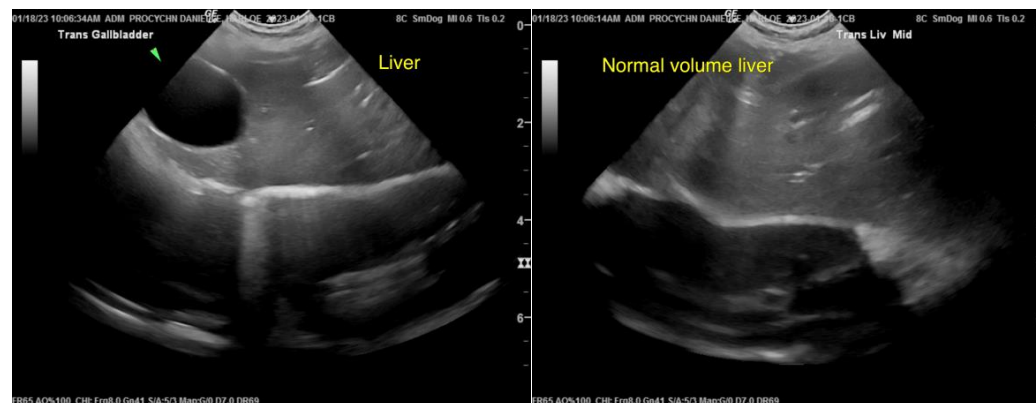

**PATIENT**

Harloe Procychn

**SPECIES**

Canine

**BREED**

French Bull Dog

**SEX**

FS

**AGE**

6 yrs

**WEIGHT**

11 kg

**INTERPRETED BY**

R. McKenzie Daniel,  
DVM, DABVP  
(Canine and Feline)

**IMAGING PERFORMED BY**

Dr. Belan

**HOSPITAL NAME**

Beddington AH

**REFERRING VET**

Dr. Bahadur

**INVOICE**

15863

**DATE**

1/18/23



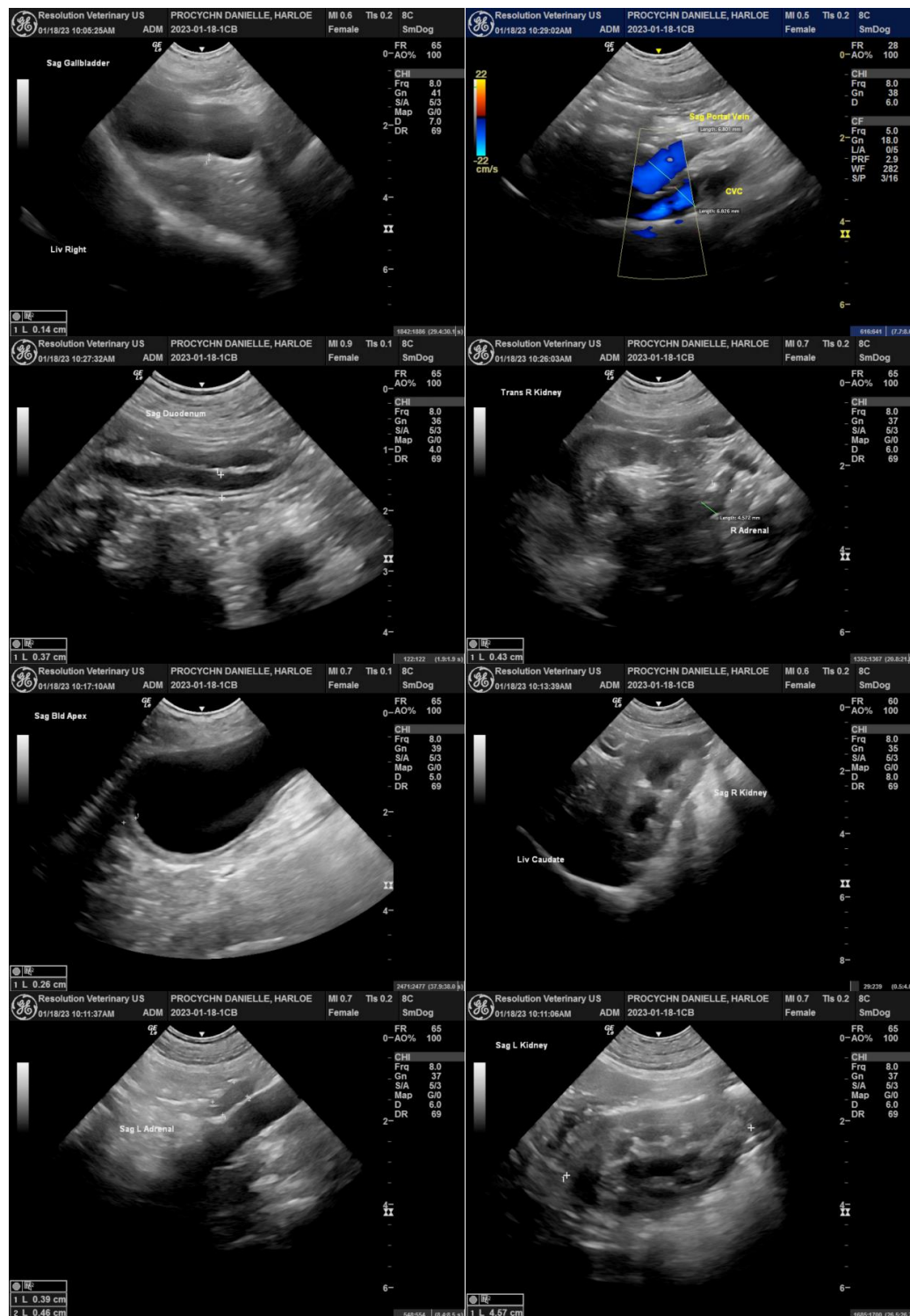

The information and recommendations provided are based on the images presented by the referring veterinarian/sonographer. No evaluation can be communicated regarding pathology



**PATIENT**

Harloe Procychn

**SPECIES**

Canine

**BREED**

French Bull Dog

**SEX**

FS

**AGE**

6 yrs

**WEIGHT**

11 kg

**INTERPRETED BY**

R. McKenzie Daniel,  
DVM, DABVP  
(Canine and Feline)

**IMAGING  
PERFORMED BY**

Dr. Belan

**HOSPITAL NAME**

Beddington AH

**REFERRING VET**

Dr. Bahadur

**INVOICE**

15863

**DATE**

1/18/23

**that was not visible in the image/video clips provided.**

Thank you for this referral. If the clinical or image interpretation does not parallel your findings or if I can be of any further assistance please contact me.

**R. McKenzie Daniel, DVM, DABVP (Canine / Feline Practice)**  
**info@SonoPath.com**