



PATIENT

Cali Aria Cruz

SPECIES

Canine

BREED

Godendoodle

SEX

SF

AGE

3Y

WEIGHT

42 ponds

INTERPRETED BY

Dr. Mauro Caldas MV,
CBRV

IMAGING PERFORMED BY

Alondra Aviles Lopez,
VT

HOSPITAL NAME

Veterinary Image Center

REFERRING VET

Dr. Samir A'agha

INVOICE

74972

DATE

05/12/2026

PRESENTING CLINICAL SIGNS

1. Seizures - r/o acquired (reactive - metabolic disease, toxicity vs structural - degenerative disease, congenital anomalies, inflammation, neoplasia, infectious diseases, trauma, cerebrovascular accidents) vs primary epilepsy (genetic vs idiopathic)

2. Hx of epilepsy Sept/2025

3. Hx of soft heart murmur Abnormal PE/Chem/CBC/UA Results: CBC Hematocrit *62.8 (37.3 - 61.7 %) Chem -Phosphorus 1.6 2.5 - 6.8 mg/dL L -Total Protein 8.7 5.2 - 8.2 g/dL H -Albumin 4.1 2.3 - 4.0 g/dL H -Globulin 4.7 2.5 - 4.5 g/dL H -ALP 15 23 - 212 U/L L -Bilirubin - Total 1.4 0.0 - 0.9 mg/dL H -Cholesterol 365 110 - 320 mg/dL -T4- 2.6 (1.0 - 4.0 µg/dL) Radiographs- 1. Unremarkable radiographic study of the thorax without evidence of metastatic disease/intrathoracic neoplasia, cardiomegaly or abnormal lung patterns. 2. Unremarkable radiographs of the abdomen without signs of gastrointestinal mechanical obstruction, radiopaque foreign material or conditions

COMPUTED TOMOGRAPHIC STUDY OF THE HEAD

Plain and post-contrast images provided for review. Sides appear mislabel.

COMPUTED TOMOGRAPHIC FINDINGS

The brain is unremarkable with no evidence of mass effect, hemorrhage, or abnormal contrast enhancement. Pituitary gland is 4,5 mm tall.

The nasal cavities present without fluid or mass. No turbinate lysis seen. Frontal sinuses are air filled on the both sides.

The tympanic cavities are normal size and air filled. No wall lysis is seen.

The dentition presents without periodontal lysis. Teeth 107, 207 and 308 are missing.

The mandibular and medial retropharyngeal lymph nodes are symmetric and with normal size and shape.

The salivary glands appear normal.

Thyroid lobes are symmetric, normal shape, attenuation and size, 4,9 mm wide.

COMPUTED TOMOGRAPHIC DIAGNOSIS

- Normal brain.

INTERPRETATION OF FINDINGS & FURTHER RECOMMENDATIONS

A normal brain on CT cannot exclude vascular, inflammatory, or metabolic diseases. Brain MRI and CSF analysis are suggested for a complete evaluation.



PATIENT

Cali Aria Cruz

SPECIES

Canine

BREED

Godendoodle

SEX

SF

AGE

3Y

WEIGHT

42 ponds

INTERPRETED BY

Dr. Mauro Caldas MV,
CBRV

IMAGING PERFORMED BY

Alondra Aviles Lopez,
VT

HOSPITAL NAME

Veterinary Image Center

REFERRING VET

Dr. Samir A'agha

INVOICE

74972

DATE

05/12/2026





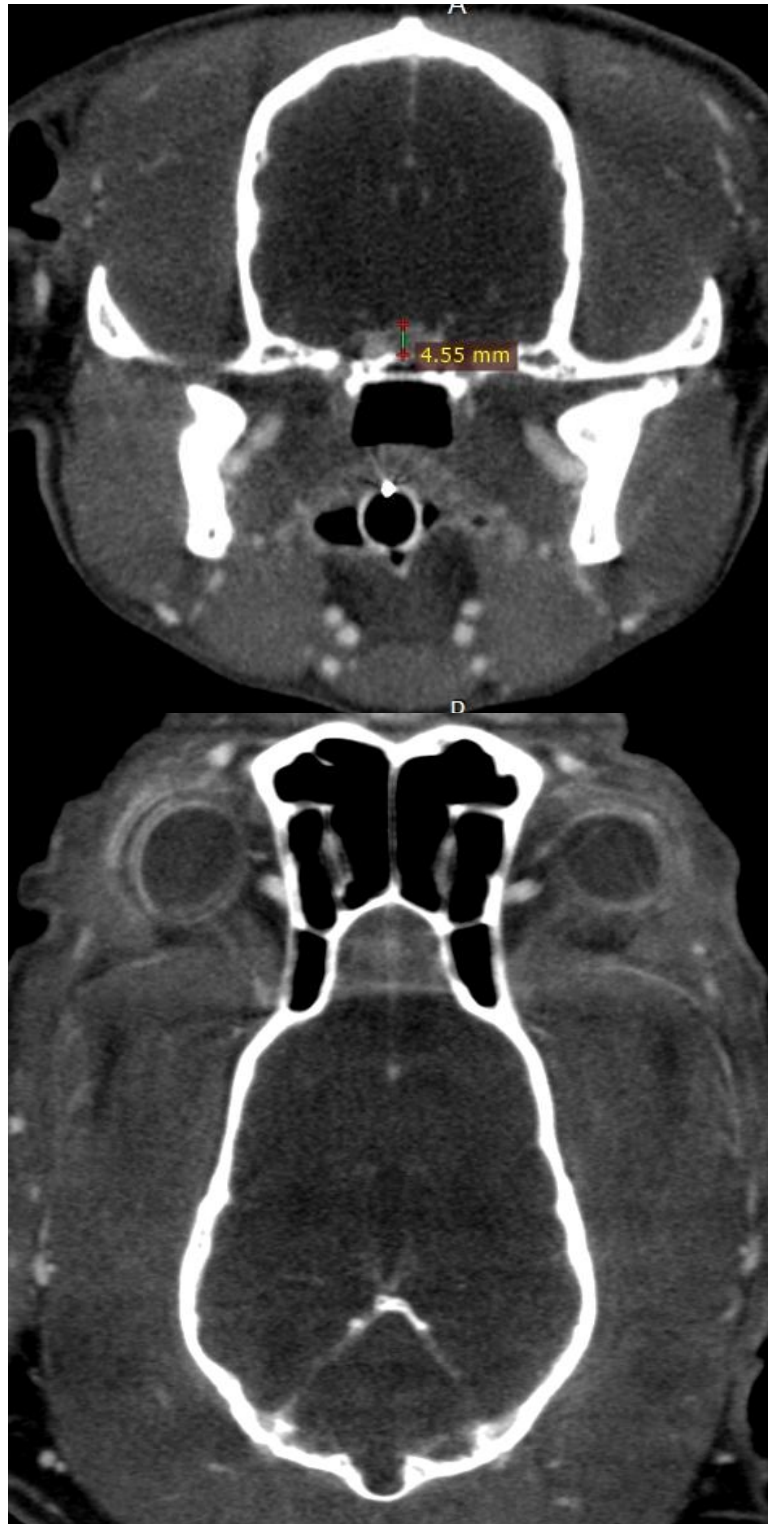

PATIENT

Cali Aria Cruz

SPECIES

Canine

BREED

Godendoodle

SEX

SF

AGE

3Y

WEIGHT

42 ponds

INTERPRETED BY

Dr. Mauro Caldas MV,
CBRV

IMAGING PERFORMED BY

Alondra Aviles Lopez,
VT

HOSPITAL NAME

Veterinary Image Center

REFERRING VET

Dr. Samir A'agha

INVOICE

74972

DATE

05/12/2026

The information and recommendations provided are based on the images presented by the referring veterinarian. No evaluation can be communicated regarding pathology that was not visible in the image/video clips provided.

Thank you for this referral. If the clinical or image interpretation does not parallel your findings or if I can be of any further assistance please contact me.

Dr. Mauro Caldas MV, CBRV

info@sonopath.com