



PATIENT

Fozzy Santilli

SPECIES

Canine

BREED

Goldendoodle

SEX

NM

AGE

8Y, 1M

WEIGHT

51.2lbs

INTERPRETED BY

Dr. Leticia Utsch MV

IMAGING PERFORMED BY

GC/MF

HOSPITAL NAME

The Pet Hospital of
Stratford

REFERRING VET

Dr. Claudia Giuliani

INVOICE

75134

DATE

5-26-26

PRESENTING CLINICAL SIGNS

Recheck radiographs for aspiration pneumonia (original radiographs taken 05/12/2026). Owner states doing well, no coughing. Still on antibiotics.

RADIOGRAPHIC STUDY OF THE THORAX

Radiographs of the thorax in three imaging planes are provided for review.

RADIOGRAPHIC FINDINGS

The lungs are normally insufflated and transparent. No alveolar pattern is seen.

The heart and pulmonary vasculature appear normal.

The trachea and principal bronchi have a normal diameter.

The mediastinum and pleural space also appear normal.

Bone structures do not show any significant changes.

RADIOGRAPHIC DIAGNOSIS

- Normal appearing thoracic radiographs.

INTERPRETATION OF FINDINGS & FURTHER RECOMMENDATIONS

Comparing to the 5-12-26 exams, there is improvement of the lung pattern previously seen and the radiographs appear normal in the current study. Findings are consistent with radiographic resolution of the previously diagnosed pneumonia. As the patient has improved clinically, as reported, discontinuation of antimicrobial therapy may be appropriate.



PATIENT

Fozzy Santilli

SPECIES

Canine

BREED

Goldendoodle

SEX

NM

AGE

8Y, 1M

WEIGHT

51.2lbs

INTERPRETED BY

Dr. Leticia Utsch MV

IMAGING PERFORMED BY

GC/MF

HOSPITAL NAME

The Pet Hospital of
Stratford

REFERRING VET

Dr. Claudia Giuliani

INVOICE

75134

DATE

5-26-26



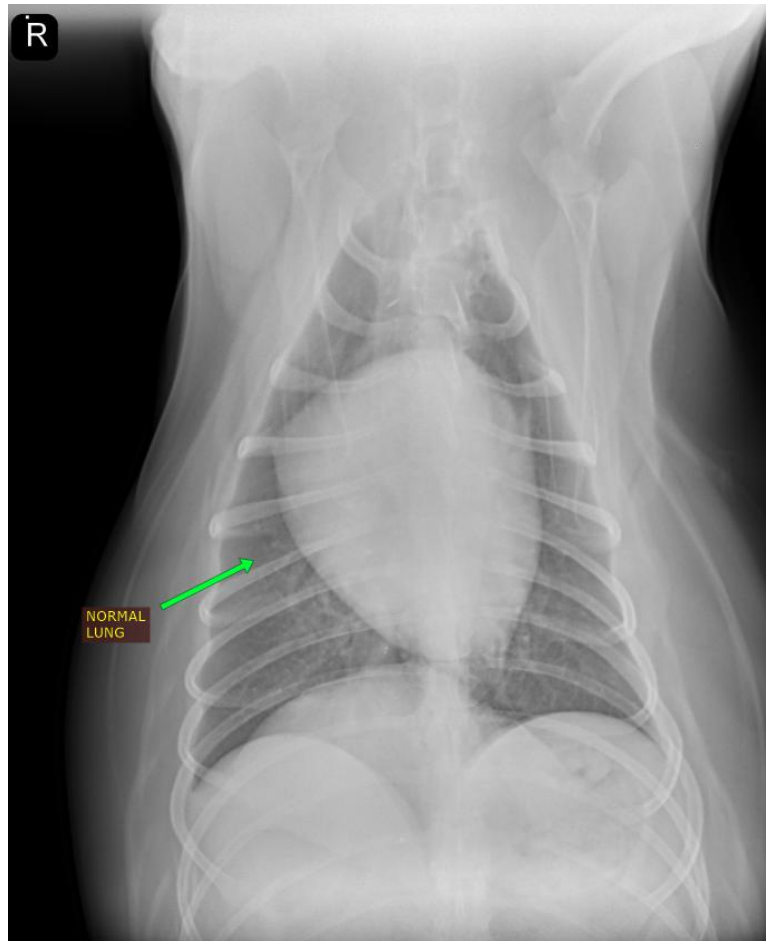

The information and recommendations provided are based on the images presented by the referring veterinarian. No evaluation can be communicated regarding pathology that was not visible in the image/video clips provided.

Thank you for this referral. If the clinical or image interpretation does not parallel your findings or if I can be of any further assistance please contact me.

Dr. Leticia Utsch MV
info@sonopath.com