

**DATE PRESENTING CLINICAL SIGNS**

8/27/21 History: Difficulty breathing. Atelectasis of right lung lobe. Bicavitary abd/chest(mediastinum).
Current Medications: Not provided by the veterinarian.

PATIENT Lab Results: Attached separately.

Twitch Halaja Radiographs: Not provided by the veterinarian.

Date of Previous IntraPet Ultrasound: No previous IntraPet scans.

Sedation: Declined.

Stat Report: Not requested.

SPECIES

Feline

LIMITED ULTRASONOGRAPHIC EXAMINATION**BREED *Abdomen***

A very brief view of the abdomen was submitted. No ascites visualized.

DSH

SEX *Thorax*

There appears to be consolidated, irregular lung tissue present in the right cranial thorax. No focal discrete masses or mediastinal masses observed, but there is an area of hypoechoic, somewhat cystic appearing tissue, measuring 1.29 cm x 0.33 cm. This could be a nodule, cystic lymph node, or even a bullus like lesion. There is no significant pericardial or pleural effusion visualized.

Neutered Male

AGE

7/15/10

ULTRASONOGRAPHIC FINDINGS

- Right-sided lung consolidation with a hypoechoic, somewhat cystic structure

WEIGHT

18.5 Pounds

INTERPRETATION OF THE FINDINGS & FURTHER RECOMMENDATIONS

The lung consolidation could be due to primary pulmonary disease (infection, scarring, neoplasia, etc., or could be due to atelectasia, pneumonia, etc. I think the primary value of this scan is to say I did not see an obvious mediastinal mass or a large volume of pleural effusion or ascites. Correlate these findings with thoracic radiographs. I suspect this patient might need a CT scan of the thorax +/- an airway wash to try to obtain more information. These can be very fragile patients, particularly if they are anxious/difficult to handle. Consider full cardiac ultrasound.

INTERPRETED BY

Kathleen Sennello DVM,
MS, Diplomate ACVIM
(Small Animal Internal
Medicine)

HOSPITAL NAME

Padonia Vet Hospital

REFERRING VET

Dr. Youssef

INVOICE

25047



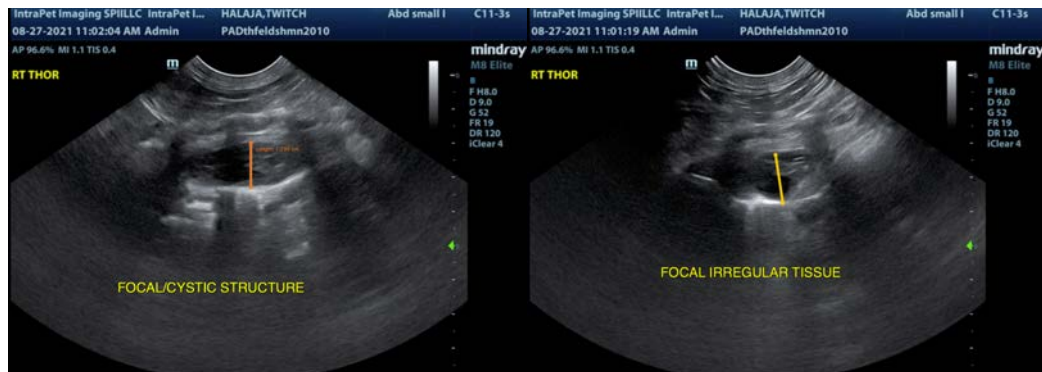

The information and recommendations provided are based on the images presented by the referring veterinarian. No evaluation can be communicated regarding pathology that was not visible in the image/video clips provided.

Thank you for this referral. If the clinical or image interpretation does not parallel your findings or if I can be of any further assistance please contact me.

Kathleen Sennello DVM,MS, Diplomate ACVIM (Small animal Internal Medicine)
kathleen.sennello@sonopath.com