

IMAGING PERFORMED BY

IntraPet.com



DATE PRESENTING CLINICAL SIGNS

8/18/22 Pregnancy Check.

PATIENT Current Medications: None listed.

Bridgett Longmire Date of Previous IntraPet Ultrasound: No previous.
Sedation: Not required to complete full diagnostic ultrasound.
Stat Report: Not requested.

SPECIES LIMITED ULTRASONOGRAPHIC EXAMINATION

Canine Both ovaries are visualized. The left ovary measures 1.13 cm x 0.68 cm. The right ovary measures 0.96 cm x 1.14 cm. Both structures appear normal.

BREED

Boston Terrier The uterine body is visualized and appears free of any fluid and is normal in size. Both horns of the uterus are visualized and appear empty with no fluid or evidence of pregnancy.

SEX

Intact Female

ULTRASONOGRAPHIC FINDINGS

- Normal, non-pregnant uterus

AGE

7/18/20

INTERPRETATION OF THE FINDINGS & FURTHER RECOMMENDATIONS

No evidence of pregnancy.

WEIGHT

INTERPRETED BY

Kathleen Sennello DVM, MS, Diplomate ACVIM (Small Animal Internal Medicine)

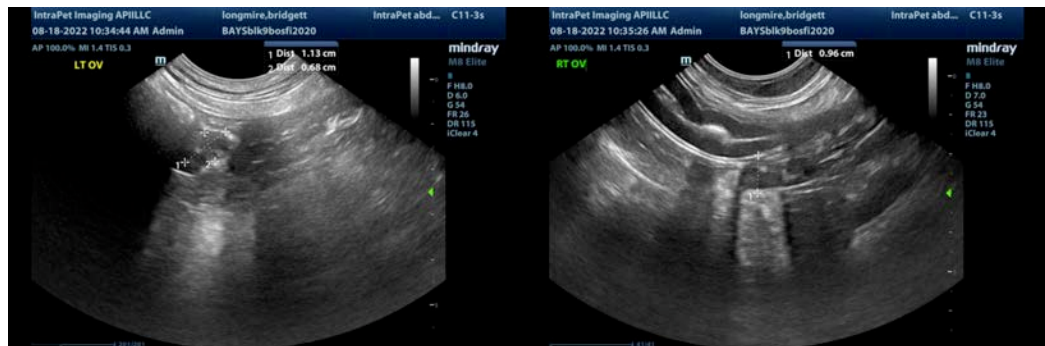

IMAGING PERFORMED BY

Andi Parkinson RDMS

HOSPITAL NAME

Bayside AMC

REFERRING VET

Dr. Steinberg

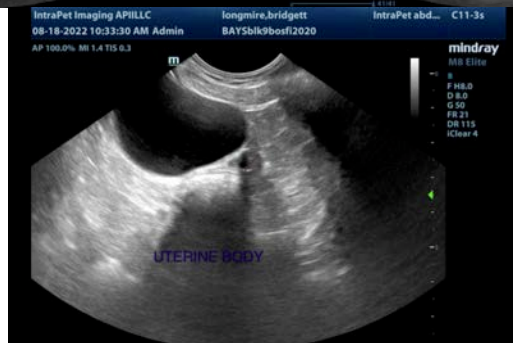

INVOICE

40589

The information and recommendations provided are based on the images presented by the referring veterinarian/sonographer. No evaluation can be communicated regarding pathology that was not visible in the image/video clips provided.

Thank you for this referral. If the clinical or image interpretation does not parallel your findings or if I can be of any further assistance please contact me.

Kathleen Sennello DVM,MS, Diplomate ACVIM (Small animal Internal Medicine)
kathleen.sennello@sonopath.com