IMAGING PERFORMED BY
SVS Mobile Imaging MI 734-637-7711
svsimagingmi@gmail.com

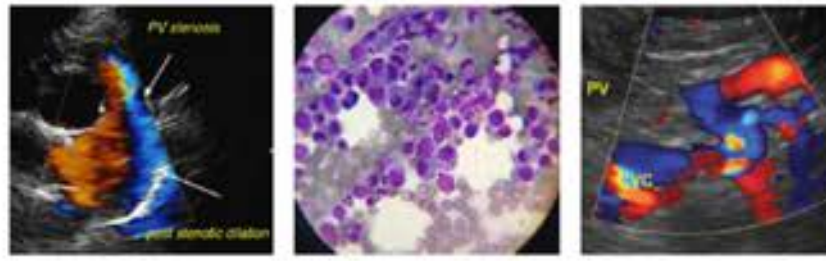

SonoPath
Clinical Sonography & Telecytology
EDUCATIONAL TELECONSULTATION SERVICES™
1-800-838-4268 info@sonopath.com SonoPath.com

PATIENT

Belle Charlick

SPECIES

Canine

BREED

English Springer Spaniel

SEX

Spayed Female

AGE

12 Years 10 Months

WEIGHT

45.6 Pounds

INTERPRETED BY

Kathleen Sennello DVM, MS, Diplomate ACVIM (Small Animal Internal Medicine)

IMAGING PERFORMED BY

Amy Mayhew, LVT

HOSPITAL NAME

SVS Imaging MI

REFERRING VET

Family Pet Practice

INVOICE

39942

DATE

7/28/22

PRESENTING CLINICAL SIGNS

Presented for recheck after recent ER visit for acute vomiting. Doing well since. Owner going out of town and would like to have ultrasound and echo prior to trip.
Abnormal PE/Chem/CBC/UA Results: . BAR- anxious, pacing in room- did not get trazodone prior to visit today. 3. Immature caratacts, hyperemic scleras OU- rule-out stress, systemic inflammatory response, Eye diagnostics 5. Moderate generalized tarter, halitosis, pink moist MM CRT<2seconds,- prev discussed dental recommendation 6. Grade II heart murmur- loudest on left, lungs clear. Non-clinical at home. Recommend cardio work-up including thoracic rads, BP, AUS. Reviewed risk for progressive heart conditions, CHF, heart based masses 8. Various SQ soft flucuant masses-prev discussed/mapped, not addressed today 9/10. Mild tensing on cranial abdominal palpation- no palpable abdominal masses or fb- recommend AUS for further evaluation given acute onset of vomiting, hx of hepatopathy 12. Reduced hip extension, mild generalized muscle atroph *Butorphanol given prior to scan. **Please see attached BW and chest radiographs for cardiac review.

ULTRASONOGRAPHIC EXAMINATION OF THE ABDOMEN

Urinary System

The urinary bladder is moderately distended with anechoic urine. The Bladder wall, trigone, ureteral papillae and visible urethra (to a depth of 2cm) appear normal with no evidence of wall thickening, mucosal irregularities, masses or cystic calculi.

The left kidney has a normal shape and size (5.51 cm) with a small cortical cyst at 0.51 cm. Overall echogenicity is slightly hyperechoic with poor corticomedullary distinction and a typical 1:3 cortex:medulla ratio. There is no evidence of perinephric inflammation or effusion. There is no evidence of pyelectasia, nephroliths, infarcts or hydroureter. Renal vasculature is normal.

The right kidney has a normal shape and size (6.22 cm). Overall echogenicity is slightly hyperechoic with poor corticomedullary distinction and a typical 1:3 cortex:medulla ratio. There is no evidence of perinephric inflammation or effusion. There is no evidence of pyelectasia, nephroliths, infarcts or hydroureter. Renal vasculature is normal.

Adrenal Glands

The left adrenal gland is normal in size measuring 0.71 cm at the caudal pole. It is observed in its normal position cranial to the left renal artery. It is normal in appearance (uniformly hypoechoic) and shape with no evidence of a mass effect.

The right adrenal gland is normal in size measuring 0.75 cm at the caudal pole. It is observed in its normal position between the cranial aspect of the right kidney and the caudal vena cava. It is normal in appearance (uniformly hypoechoic) and shape with no evidence of a mass effect.

Spleen

The spleen is subjectively normal in size, echotexture is homogenous, and the splenic capsule is smooth with no irregularities. The blood flow through the hilus and splenic parenchyma appears normal. In some views, there is a small isoechoic bulge in the splenic capsule that measures 1.96 cm x 0.43 cm.

Liver

The liver is subjectively normal in size, and echogenicity with smooth peripheral margins. The parenchyma is mildly heterogenous in echotexture with subtle, indistinct focal mottling. The visible portions of the vasculature and biliary tract appear normal. No focal nodules or cystic lesions are observed.

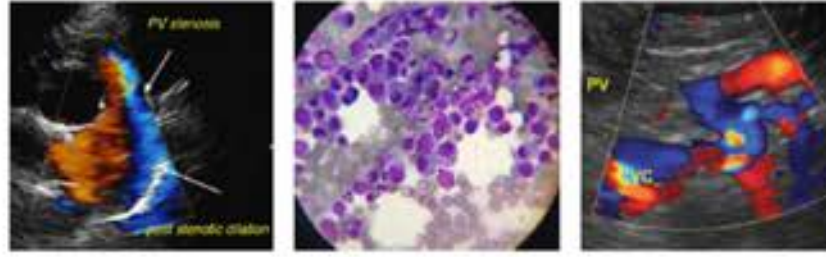

PATIENT
Belle Charlick

SPECIES
Canine

BREED
English Springer Spaniel

SEX
Spayed Female

AGE
12 Years 10 Months

WEIGHT
45.6 Pounds

INTERPRETED BY
Kathleen Sennello DVM, MS, Diplomate ACVIM (Small Animal Internal Medicine)

IMAGING PERFORMED BY
Amy Mayhew, LVT

HOSPITAL NAME
SVS Imaging MI

REFERRING VET
Family Pet Practice

INVOICE
39942

DATE
7/28/22

The gallbladder lumen is moderately distended. The wall of the gall bladder is not thickened and has a smooth mucosal surface. Luminal contents are primarily anechoic. The cystic and common bile ducts are normal/not visible.

Gastrointestinal

The stomach contains minimal luminal contents. It measures at a normal thickness of 0.43 cm with some variability due to the presence of rugal folds. The distinction of the gastric wall layers is adequate and there is no impression of reduced peristaltic activity. No masses or focal lesions were observed.

The visualized areas of duodenum, jejunum and ileum have a relatively uniform diameter with minimal fluid distension. Wall thickness is normal. Bowel loops follow a curvilinear path with distinct wall layering maintaining the typical 1:3 muscularis:mucosa layer ratio. Duodenum wall measured 0.51 cm. Jejunum wall measured 0.38 cm. Visualized peristalsis appears appropriate. There were no focal lesions consistent with obstruction or a mass effect observed.

The ileocecal junction was visualized and exhibited normal intact wall layering and is subjectively of normal thickness. Sections of colon are visualized with formed fecal material and gas shadowing distally. There is no observed focal or generalized colon wall thickening or loss of layering.

Pancreas

The pancreas is normal and isoechoic to surrounding mesentery. There is no evidence of nodules or cystic lesions. There is no evidence of regional mesenteric inflammation or fluid.

Free Abdomen

Evaluation of the peritoneal cavity did not reveal any evidence of effusion, or subjective lymphadenomegaly. The Medial iliac nodes appear normal and there was no evidence of a caudal aortic thrombus at the bifurcation. The omentum is of normal uniform echogenicity.

ULTRASONOGRAPHIC FINDINGS

- Mildly reduced corticomedullary distinction in both kidneys – The bilateral renal findings are consistent with age-related change.
- Mildly heterogeneous liver – The diffuse hepatic changes are non-specific and could be consistent with vacuolar hepatopathy, nodular hyperplasia, inflammatory/immune-mediated disease, fibrosis, extramedullary hematopoiesis, toxic hepatopathy (e.g., copper), infiltrative neoplasia (less likely) or other hepatopathy.
- Isoechoic bulge in the splenic capsule – I suspect this is a normal anatomic variant, but recommend continued monitoring.

INTERPRETATION OF THE FINDINGS & FURTHER RECOMMENDATIONS

No focal lesions are visualized associated with the gastrointestinal tract or the liver. It is possible that this was acute gastroenteritis and that there is a reactive hepatopathy. Recommend Denamarin and continued monitoring. Recheck liver values in 2-4 weeks. If they are persistently elevated, then consider the following:

- Consider close evaluation of history for possible toxic changes examine medications, diet, dietary indiscretion etc...
- Consider PCR on urine/serum for leptospirosis (if not on antibiotics)/serology if recent antibiotic history

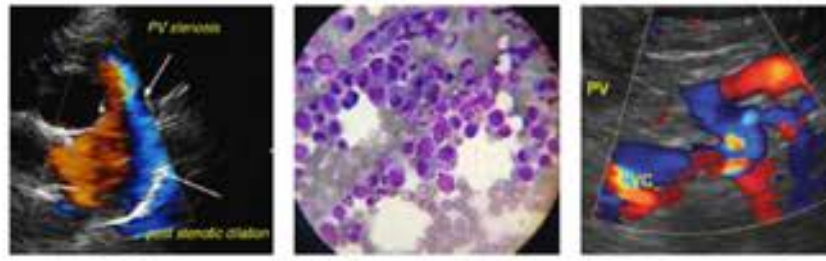

PATIENT

Belle Charlick

SPECIES

Canine

BREED

English Springer Spaniel

SEX

Spayed Female

AGE

12 Years 10 Months

WEIGHT

45.6 Pounds

INTERPRETED BY

Kathleen Sennello DVM, MS, Diplomate ACVIM (Small Animal Internal Medicine)

IMAGING PERFORMED BY

Amy Mayhew, LVT

HOSPITAL NAME

SVS Imaging MI

REFERRING VET

Family Pet Practice

INVOICE

39942

DATE

7/28/22

- If not already done, consider pre and post prandial bile acids to evaluate liver function
- If the ALP is significantly elevated relative to the ALT and symptoms consistent with cushings are present, consider adrenal function testing (ACTH stim)
- Consider Fine needle aspirate if round cell neoplasia is on your differentia list (25 g needle, normal coags)
- If no response to medical care (denamarin, antibiotics,+/- ursodiol etc…) Consider liver biopsy with samples obtained for histopathology, culture, and copper levels.

If there is high concern for Leptospirosis in your area, you may consider screening for this now rather than waiting.

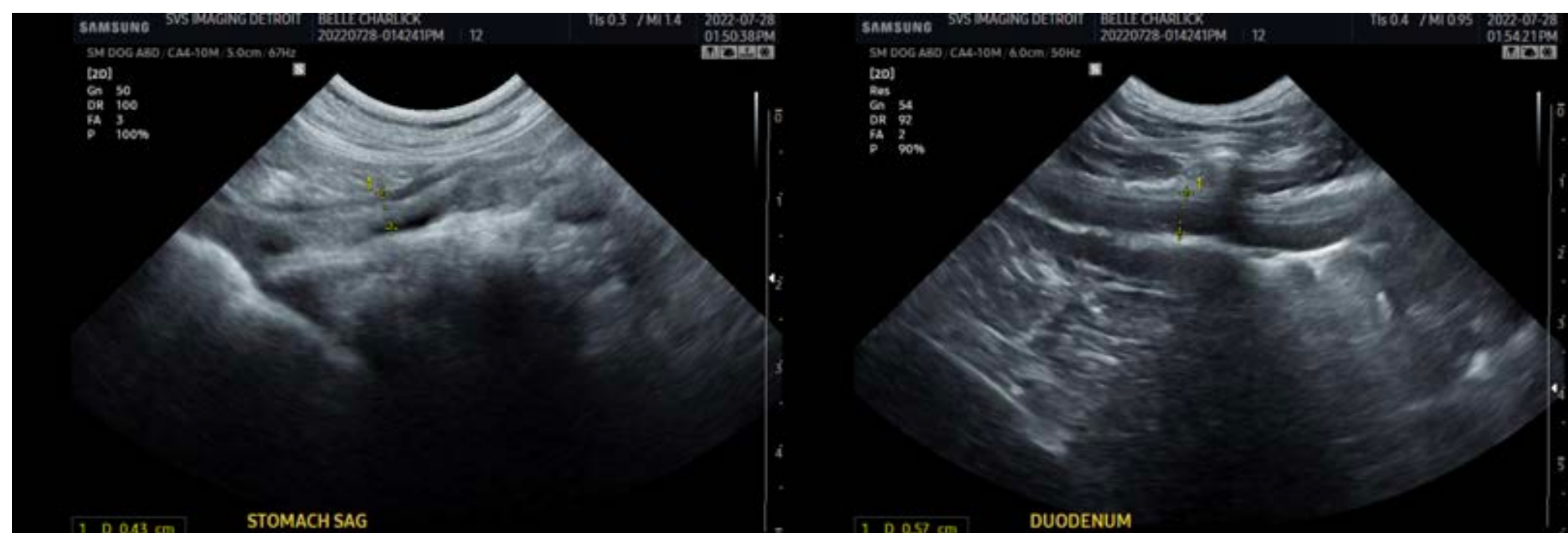

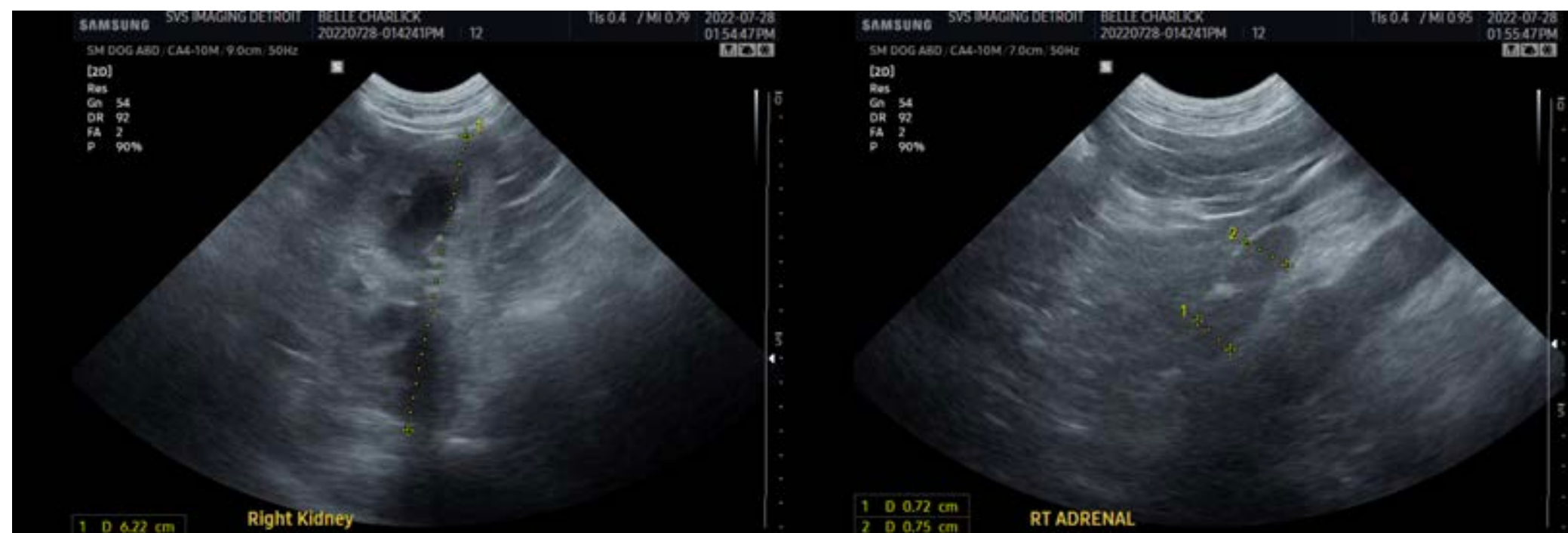

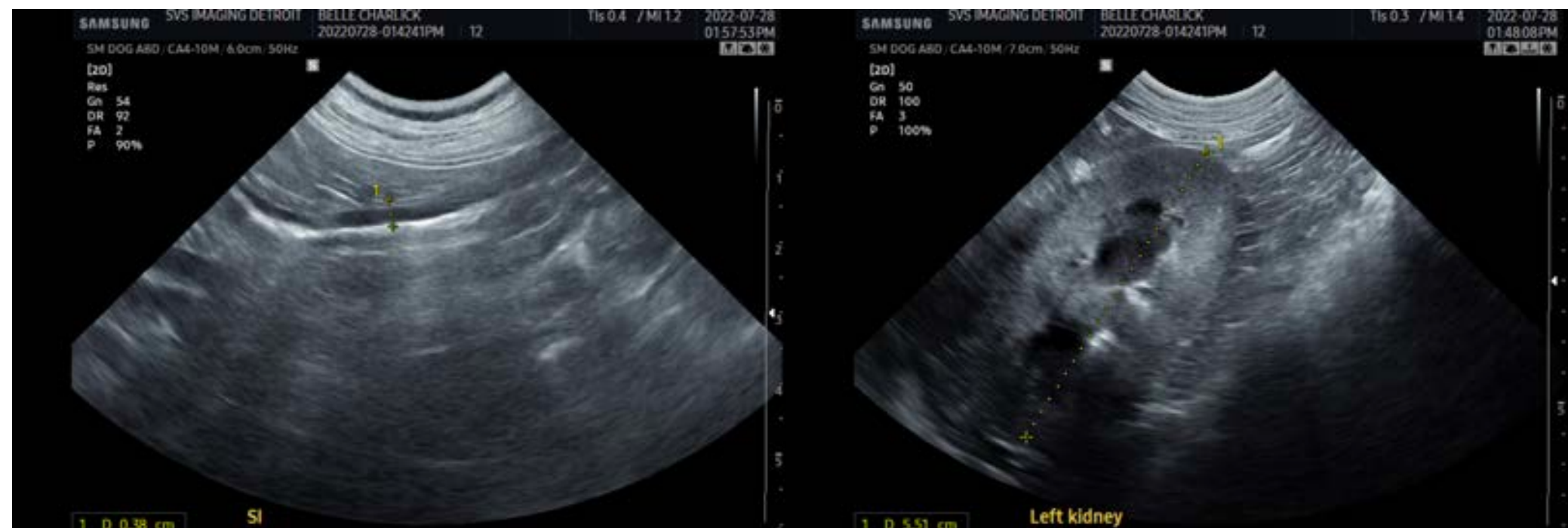

IMAGING PERFORMED BY

SVS Mobile Imaging MI 734 - 637 - 7711

svsimagingmi@gmail.com

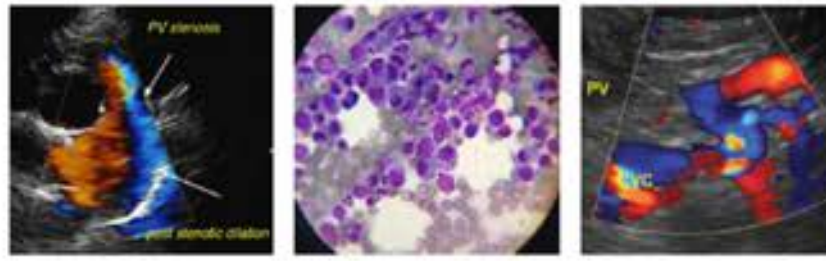

SonoPath

Clinical Sonography & Telecytology

EDUCATIONAL TELECONSULTATION SERVICES™

1-800-838-4268 info@sonopath.com SonoPath.com

PATIENT

Belle Charlick

SPECIES

Canine

BREED

English Springer Spaniel

SEX

Spayed Female

AGE

12 Years 10 Months

WEIGHT

45.6 Pounds

INTERPRETED BY

Kathleen Sennello DVM, MS, Diplomate ACVIM (Small Animal Internal Medicine)

IMAGING PERFORMED BY

Amy Mayhew, LVT

HOSPITAL NAME

SVS Imaging MI

REFERRING VET

Family Pet Practice

INVOICE

39942

DATE

7/28/22

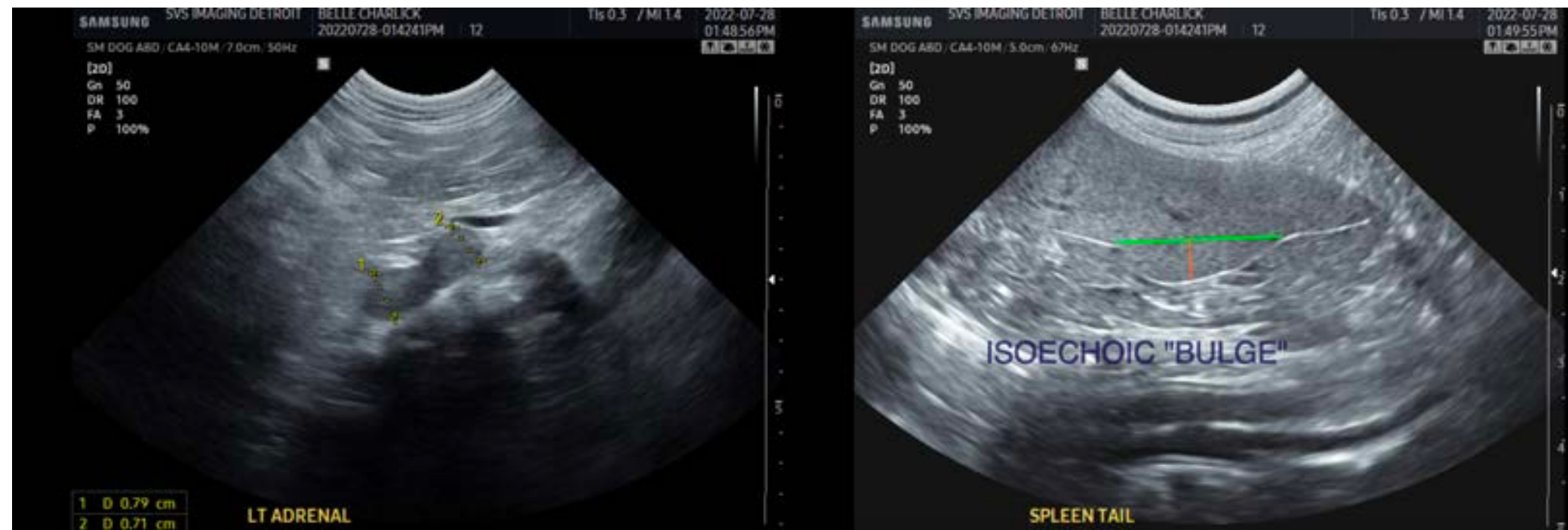

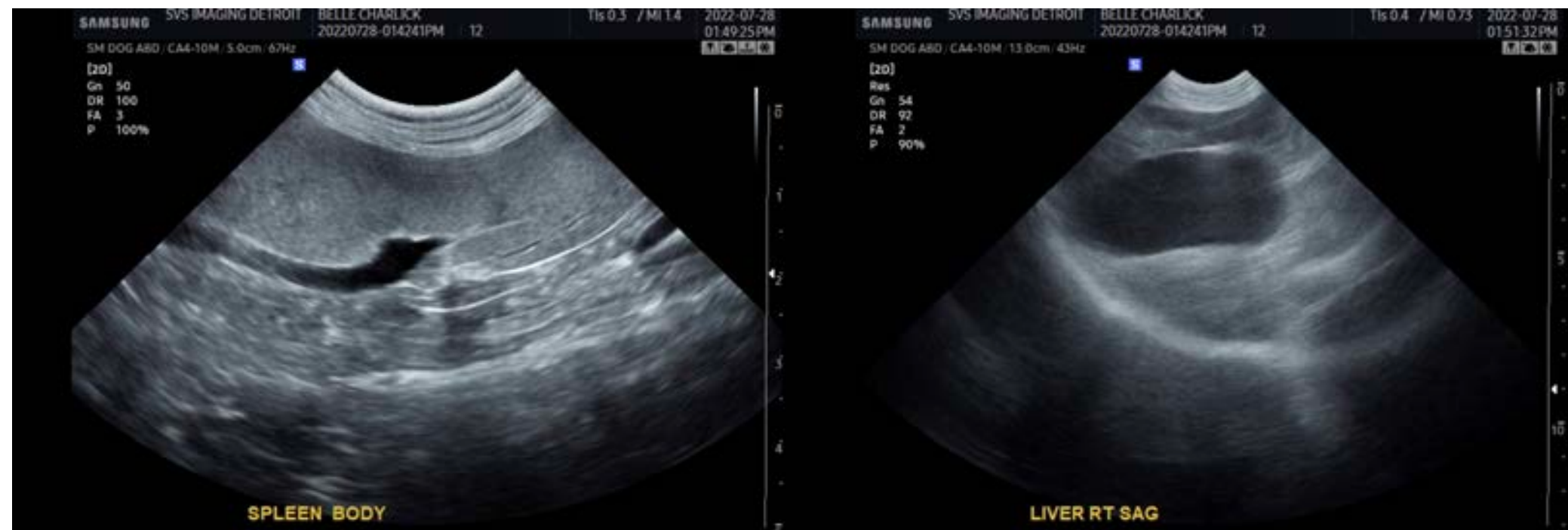

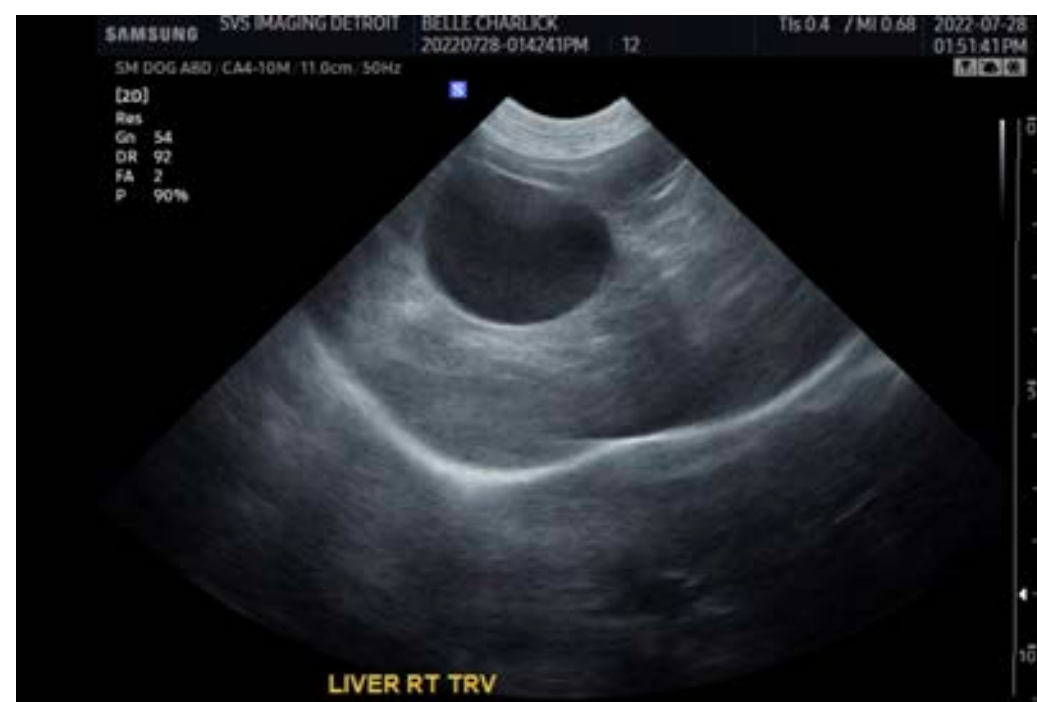

The information and recommendations provided are based on the images presented by the referring veterinarian/sonographer. No evaluation can be communicated regarding pathology that was not visible in the image/video clips provided.

Thank you for this referral. If the clinical or image interpretation does not parallel your findings or if I can be of any further assistance please contact me.

Kathleen Sennello DVM,MS, Diplomate ACVIM (Small animal Internal Medicine)

kathleen.sennello@sonopath.com