SonoPath www.carolinavetmobile.com
info@carolinavetmobile.com 800.808.5948

PATIENT

Ozzie Harrison

SPECIES

Canine

BREED

Border Collie

SEX

Neutered Male

AGE

9 Years

WEIGHT

73 lbs

INTERPRETED BY

Kathleen Sennello DVM, MS, Diplomate ACVIM (Small Animal Internal Medicine)

IMAGING PERFORMED BY

Kathleen Byrnes

HOSPITAL NAME

Americana Animal Hospital

REFERRING VET

Dr. Wood

INVOICE

74080

DATE

3/31/26

PRESENTING CLINICAL SIGNS

P presented for ultrasound due to elevation in ALKP, previously 800, now 1249 P has a dermal and SQ mass and may pursue surgical removal. P has appointment at NC state in June to continue workup on ALKP.

ULTRASONOGRAPHIC EXAMINATION OF THE ABDOMEN

Urinary System

The urinary bladder is moderately to mildly distended with anechoic urine. The Bladder wall appears mildly thickened at 0.74 cm in the apical region with a smooth mucosal surface. The region of the trigone, ureteral papillae and proximal urethra appear free of any mass lesions or calculi.

The visualized areas of prostate and surrounding tissue appear normal. Unfortunately, the prostate is not fully visualized likely due to its intrapelvic location. Correlate with rectal exam findings.

The left kidney has a normal shape and size (6.93 cm). Overall echogenicity is normal with adequate corticomedullary distinction and a typical 1:3 cortex:medulla ratio. There is no evidence of focal perinephric inflammation or effusion. There is no evidence of pyelectasia, nephroliths, infarcts or hydroureter. Renal vasculature is normal.

The right kidney has a normal shape and size (4.95 cm). Overall echogenicity is normal with adequate corticomedullary distinction and a typical 1:3 cortex:medulla ratio. There is no evidence of focal perinephric inflammation or effusion. There is no evidence of pyelectasia, nephroliths, infarcts or hydroureter. Renal vasculature is normal.

Adrenal Glands

The left adrenal gland is normal in size measuring 0.55 cm at the cranial pole and 0.48 cm at the caudal pole. It is observed in its normal position cranial to the left renal artery. It is normal in appearance (uniformly hypoechoic) and shape with no evidence of a mass effect.

The right adrenal gland is normal in size measuring 0.92 cm at the cranial pole and 0.58 cm at the caudal pole. It is observed in its normal position between the cranial aspect of the right kidney and the caudal vena cava. It is normal in appearance (uniformly hypoechoic) and shape with no evidence of a mass effect.

Spleen

The spleen is subjectively normal in size (1.71 cm), echotexture is homogenous, and the splenic capsule is smooth with no irregularities. The blood flow through the hilus and splenic parenchyma appears normal. No focal parenchymal abnormalities are visualized.

Liver

The liver is large in size, and normal in echogenicity with smooth peripheral margins. The parenchyma is heterogenous in echotexture with subtle, indistinct focal mottling. The visible portions of the vasculature and biliary tract appear normal. There are occasional ill-defined hypoechoic nodules visualized in the parenchyma. An example measures 0.68 cm.

The gall bladder lumen is moderately distended. The wall of the gall bladder is not thickened and has a smooth mucosal surface. There is a mild/moderate amount of non-organized echogenic debris. Some of

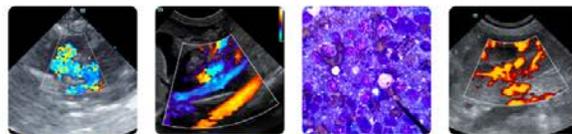

PATIENT

Ozzie Harrison

SPECIES

Canine

BREED

Border Collie

SEX

Neutered Male

AGE

9 Years

WEIGHT

73 lbs

INTERPRETED BY

Kathleen Sennello DVM, MS, Diplomate ACVIM (Small Animal Internal Medicine)

IMAGING PERFORMED BY

Kathleen Byrnes

HOSPITAL NAME

Americana Animal Hospital

REFERRING VET

Dr. Wood

INVOICE

74080

DATE

3/31/26

the debris appears mildly adhered to the gallbladder wall. The cystic and common bile ducts are normal/not visible.

Gastrointestinal

The stomach contains minimal luminal contents. It measures at a normal thickness of <0.7cm with some variability due to the presence of rugal folds. The distinction of the gastric wall layers is adequate and there is no impression of reduced peristaltic activity. No masses or focal lesions were observed.

The visualized areas of duodenum, jejunum and ileum have a relatively uniform diameter with minimal fluid distension. Wall thickness is normal. Bowel loops follow a curvilinear path with distinct wall layering maintaining the typical 1:3 muscularis:mucosa layer ratio. Jejunum wall measures 0.31 cm. Visualized peristalsis appears appropriate. There were no focal lesions consistent with obstruction or a mass effect observed.

Sections of colon are visualized with formed fecal material and gas shadowing distally. There is no observed focal or generalized colon wall thickening or loss of layering.

Pancreas

The area of the pancreas is normal and isoechoic to surrounding mesentery. There is no evidence of nodules or cystic lesions. There is no evidence of regional mesenteric inflammation or fluid.

Free Abdomen

Evaluation of the peritoneal cavity did not reveal any evidence of effusion. There is no significant lymphadenopathy. A visible mesenteric lymph node measures 0.80 cm. The omentum is of normal echogenicity.

ULTRASONOGRAPHIC FINDINGS

- Mildly thickened urinary bladder wall – The bladder mucosal changes could be consistent with cystitis or artifactual due to lack of adequate luminal distension. Bladder neoplasia cannot be ruled out but is considered unlikely in this patient.

- Large, heterogeneous liver with occasional ill-defined hypoechoic nodules – The diffuse hepatic changes are non-specific and could be consistent with vacuolar hepatopathy, nodular hyperplasia, inflammatory/immune-mediated disease, fibrosis, extramedullary hematopoiesis, toxic hepatopathy (e.g., copper), infiltrative neoplasia (less likely) or other hepatopathy. The hypoechoic nodules generally have the appearance most consistent with a benign lesion, although an early neoplastic lesion cannot be ruled out.

- Moderate gallbladder debris with mild debris adhered to the gallbladder wall – The significance of the aggregated gallbladder debris is unclear. This could represent an early mucocele, cholestasis, or may be secondary to fasting but seems unlikely to be causing a current issue. Recommend continued monitoring.

INTERPRETATION OF THE FINDINGS & FURTHER RECOMMENDATIONS

The liver is large and heterogeneous. The appearance could be consistent with a vacuolar hepatopathy, although other hepatopathies are possible. The occasional hypoechoic nodules are subtle and at this time have an appearance most consistent with a benign lesion, although continued monitoring is

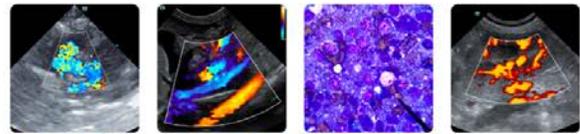

PATIENT

Ozzie Harrison

SPECIES

Canine

BREED

Border Collie

SEX

Neutered Male

AGE

9 Years

WEIGHT

73 lbs

INTERPRETED BY

Kathleen Sennello DVM, MS, Diplomate ACVIM (Small Animal Internal Medicine)

IMAGING PERFORMED BY

Kathleen Byrnes

HOSPITAL NAME

Americana Animal Hospital

REFERRING VET

Dr. Wood

INVOICE

74080

DATE

3/31/26

recommended.

There is a small amount of debris visualized within the gallbladder, adhered to the gallbladder wall. The significance of these changes is uncertain. If there is concern, you could consider treatment with Ursodiol and a course of antibiotics for possible cholecystitis. Additionally, you could consider a liver function test and a fine needle aspirate of the liver for further evaluation.

Carolina Veterinary Mobile
FUELED BY SONOPATH VETERINARY ULTRASOUND

SonoPath www.carolinavetmobile.com info@carolinavetmobile.com 800.808.5948

Clinical Sonography & Telecytology
Educational Teleconsultation Services™

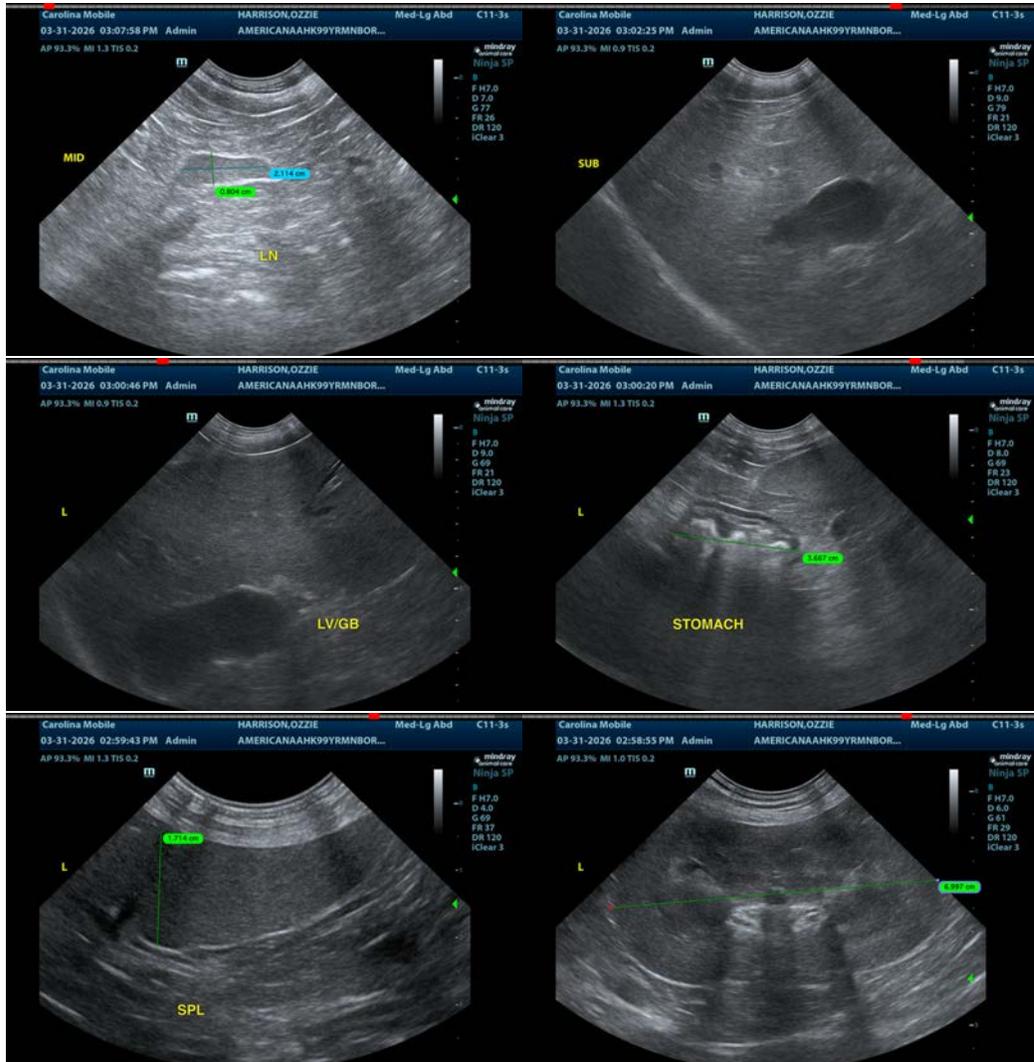

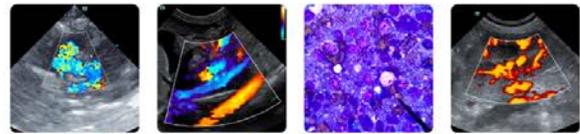

PATIENT

Ozzie Harrison

SPECIES

Canine

BREED

Border Collie

SEX

Neutered Male

AGE

9 Years

WEIGHT

73 lbs

INTERPRETED BY

Kathleen Sennello DVM, MS, Diplomate ACVIM (Small Animal Internal Medicine)

IMAGING PERFORMED BY

Kathleen Byrnes

HOSPITAL NAME

Americana Animal Hospital

REFERRING VET

Dr. Wood

INVOICE

74080

DATE

3/31/26

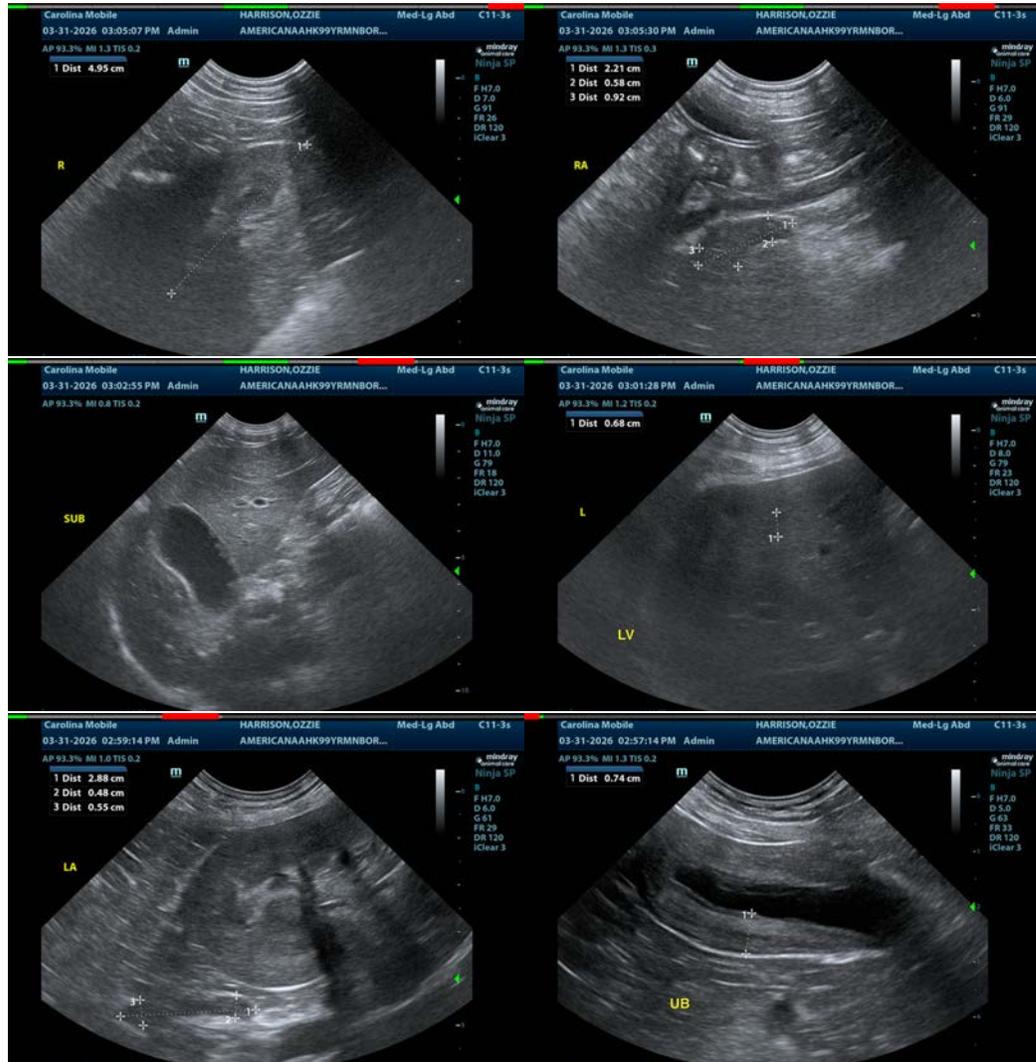

The information and recommendations provided are based on the images presented by the referring veterinarian/sonographer. No evaluation can be communicated regarding pathology that was not visible in the image/video clips provided.

Thank you for this referral. If the clinical or image interpretation does not parallel your findings or if I can be of any further assistance please contact me.

Kathleen Sennello DVM,MS, Diplomate ACVIM (Small animal Internal Medicine)

info@sonopath.com