



**PATIENT**

Spencer Schaefer

**SPECIES**

Canine

**BREED**

Hound x

**SEX**

Neutered Male

**AGE**

2 Years

**WEIGHT**

63.1 lbs

**INTERPRETED BY**

Kathleen Sennello DVM,  
MS, Diplomate ACVIM  
(Small Animal Internal  
Medicine)

**IMAGING PERFORMED BY**

Rebecca Hamilton

**HOSPITAL NAME**

Whippany Vet Hospital

**REFERRING VET**

Dr. Fuller

**INVOICE**

71535

**DATE**

11/4/25

**PRESENTING CLINICAL SIGNS**

Chronic nausea, was vomiting last week, suspicious rads, lip smacking. Meds: Cerenia 11/3/25  
Abnormal PE/Chem/CBC/UA Results: Rads from Monday 11/3/25

**ULTRASONOGRAPHIC EXAMINATION OF THE ABDOMEN**

**Urinary System**

The urinary bladder is moderately distended with anechoic urine. The Bladder wall, trigone, ureteral papillae and visible urethra (to a depth of 2cm) appear normal with no evidence of wall thickening, mucosal irregularities, masses or cystic calculi.

The visualized areas of prostate and surrounding tissue appear normal. Unfortunately, the prostate is not fully visualized likely due to its intrapelvic location. Correlate with rectal exam findings.

The left kidney has a normal shape and size (5.6 cm). Overall echogenicity is normal with adequate corticomedullary distinction and a typical 1:3 cortex:medulla ratio. There is no evidence of focal perinephric inflammation or effusion. There is no evidence of pyelectasia, nephroliths, infarcts or hydroureter. Renal vasculature is normal.

The right kidney has a normal shape and size (5.51 cm). Overall echogenicity is normal with adequate corticomedullary distinction and a typical 1:3 cortex:medulla ratio. There is no evidence of focal perinephric inflammation or effusion. There is no evidence of pyelectasia, nephroliths, infarcts or hydroureter. Renal vasculature is normal.

**Adrenal Glands**

The left adrenal gland is borderline "flat", measuring 0.23 cm at the cranial pole and 0.24 cm at the caudal pole. It is observed in its normal position cranial to the left renal artery. It is normal in appearance (uniformly hypoechoic) and shape with no evidence of a mass effect.

The right adrenal gland is normal/borderline "flat", measuring 0.27 cm at the cranial pole and 0.19 cm at the caudal pole. It is observed in its normal position between the cranial aspect of the right kidney and the caudal vena cava. It is normal in appearance (uniformly hypoechoic) and shape with no evidence of a mass effect.

**Spleen**

The spleen is subjectively normal in size (2.21 cm), echotexture is homogenous, and the splenic capsule is smooth with no irregularities. The blood flow through the hilus and splenic parenchyma appears normal. No focal parenchymal abnormalities are visualized.

**Liver**

The liver is subjectively normal in size, and echogenicity with smooth peripheral margins. The parenchyma is homogenous echotexture. The visible portions of the vasculature and biliary tract appear normal. No focal nodules or cystic lesions are observed.

The gall bladder lumen is moderately distended. The wall of the gall bladder is not thickened and has a smooth mucosal surface. Luminal contents are mild and likely incidental at this time. The cystic and common bile ducts are normal/not visible.



**PATIENT**

Spencer Schaefer

**SPECIES**

Canine

**BREED**

Hound x

**SEX**

Neutered Male

**AGE**

2 Years

**WEIGHT**

63.1 lbs

**INTERPRETED BY**

Kathleen Sennello DVM,  
 MS, Diplomate ACVIM  
 (Small Animal Internal  
 Medicine)

**IMAGING PERFORMED BY**

Rebecca Hamilton

**HOSPITAL NAME**

Whippany Vet Hospital

**REFERRING VET**

Dr. Fuller

**INVOICE**

71535

**DATE**

11/4/25

***Gastrointestinal***

The stomach contains minimal luminal contents. It measures at a normal thickness of 0.57 cm with some variability due to the presence of rugal folds. The distinction of the gastric wall layers is adequate and there is no impression of reduced peristaltic activity. No masses or focal lesions were observed.

The visualized areas of duodenum, jejunum and ileum have a relatively uniform diameter with minimal fluid distension. Wall thickness is normal. Bowel loops follow a curvilinear path with distinct wall layering maintaining the typical 1:3 muscularis:mucosa layer ratio. Duodenum wall measures 0.50 cm. Jejunum wall measures 0.26 cm. Visualized peristalsis appears appropriate. There were no focal lesions consistent with obstruction or a mass effect observed.

Sections of colon are visualized with formed fecal material and gas shadowing distally. There is no observed focal or generalized colon wall thickening or loss of layering.

***Pancreas***

The area of the pancreas is normal and isoechoic to surrounding mesentery. There is no evidence of nodules or cystic lesions. There is no evidence of regional mesenteric inflammation or fluid.

***Free Abdomen***

Evaluation of the peritoneal cavity did not reveal any evidence of effusion, or subjective lymphadenomegaly. The Medial iliac nodes appear normal and there was no evidence of a caudal aortic thrombus at the bifurcation. The omentum is of normal uniform echogenicity.

**ULTRASONOGRAPHIC FINDINGS**

- Borderline “flat” adrenal glands – Recommend screening for Addison’s disease.

**INTERPRETATION OF THE FINDINGS & FURTHER RECOMMENDATIONS**

No focal lesions are visualized associated with the GI tract to explain the nausea and vomiting reported. Unfortunately, there are many causes for nausea and vomiting that cannot be definitively diagnosed by ultrasound alone.

If not already done, recommend full lab work, urinalysis, etc., looking for metabolic causes of nausea as well as a baseline cortisol to screen for Addison’s disease.

If no systemic causes are identified, then consider primary gastrointestinal causes. You could consider a diet change to a hydrolyzed protein prescription diet. If symptoms are persistent, you could consider an upper GI endoscopy to further evaluate the stomach, as a small focal lesion of the stomach or small intestine cannot be definitively ruled out based on today’s exam. If symptoms are progressive, additionally you could consider repeat imaging, looking for the development of new lesions.



**PATIENT**

Spencer Schaefer

**SPECIES**

Canine

**BREED**

Hound x

**SEX**

Neutered Male

**AGE**

2 Years

**WEIGHT**

63.1 lbs

**INTERPRETED BY**

Kathleen Sennello DVM,  
 MS, Diplomate ACVIM  
 (Small Animal Internal  
 Medicine)

**IMAGING PERFORMED BY**

Rebecca Hamilton

**HOSPITAL NAME**

Whippany Vet Hospital

**REFERRING VET**

Dr. Fuller

**INVOICE**

71535

**DATE**

11/4/25



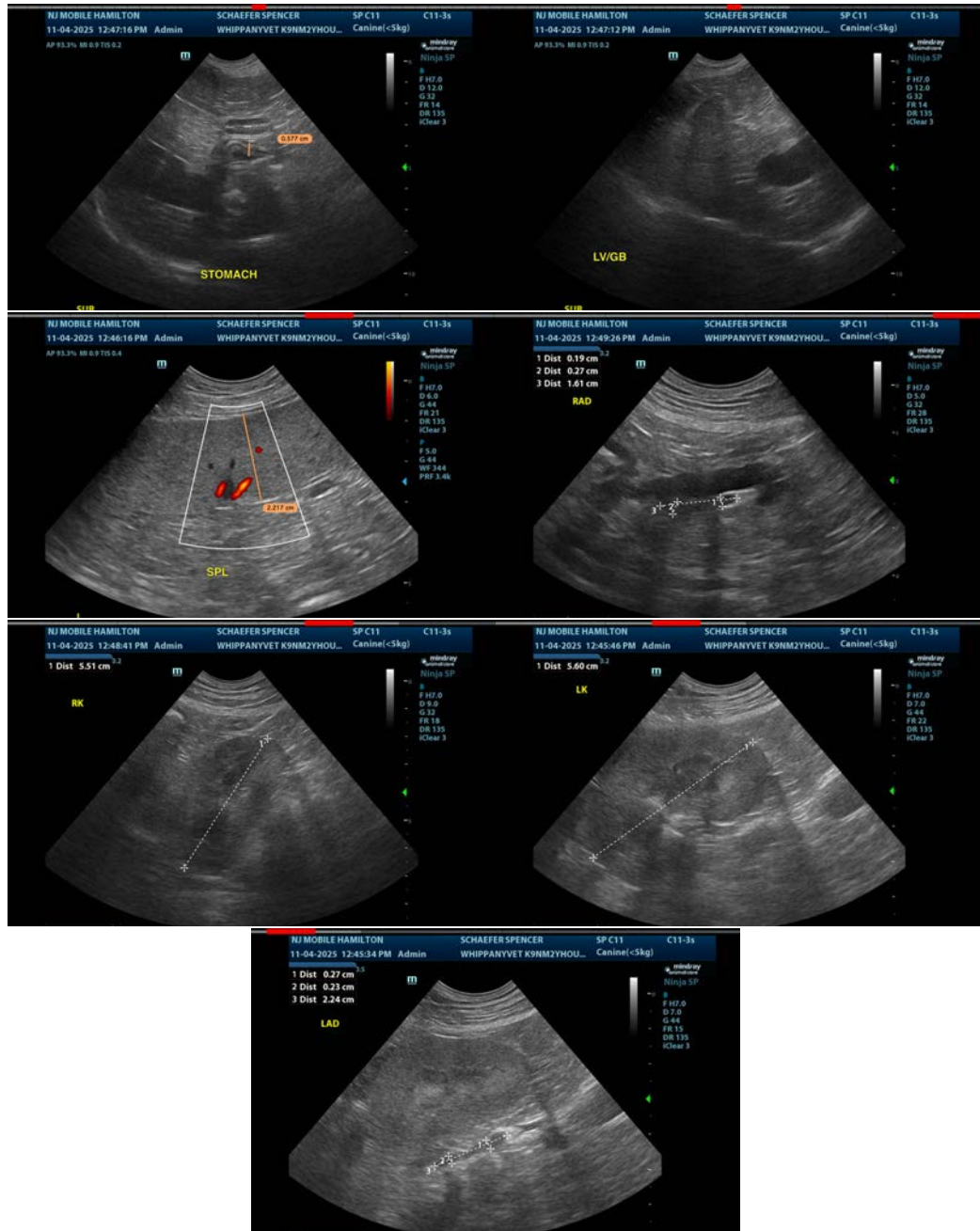

The information and recommendations provided are based on the images presented by the referring veterinarian/sonographer. No evaluation can be communicated regarding pathology that was not visible in the image/video clips provided.

Thank you for this referral. If the clinical or image interpretation does not parallel your findings or if I can be of any further assistance please contact me.

Kathleen Sennello DVM,MS, Diplomate ACVIM (Small animal Internal Medicine) info@sonopath.com