

PATIENT

Jackson Cabral

SPECIES

Feline

BREED

DSH

SEX

Neutered Male

AGE

15 years

WEIGHT

10.4 lbs

INTERPRETED BY

Kathleen Sennello DVM,
MS, Diplomate ACVIM
(Small Animal Internal
Medicine)

IMAGING PERFORMED BY

Pamela Harrigan, RDCS,
Ceterified Veterinary
Sonographer

HOSPITAL NAME

Norfolk County
Veterinary Service

REFERRING VET

Dr. Aurora Richards

INVOICE

10746

DATE

11/13/2025

PRESENTING CLINICAL SIGNS

Grade II/VI heart murmur. History hypertension controlled with Amlodipine 2.5 mg, 1/4 tab SID, Telmisartan 10 mg/ml - 0.7 mls q24h. Calcium 11.6, Trig 738, chol 231, amy 1652, PSL 43. Having bi-cavity ultrasound exams. BP: 111, 114, 119 mmHg.

ULTRASONOGRAPHIC EXAMINATION OF THE ABDOMEN

Urinary System

The urinary bladder is moderately distended with anechoic urine. The Bladder wall, trigone, ureteral papillae and visible urethra (to a depth of 2cm) appear normal with no evidence of wall thickening, mucosal irregularities, masses or cystic calculi.

The left kidney has a normal shape and size (4.34 cm). The cortex is of increased echogenicity with poor corticomedullary distinction and a typical 1:3 cortex:medulla ratio. There is no evidence of focal perinephric inflammation or effusion. There is no evidence of pyelectasia, nephroliths, infarcts or hydroureter. Renal vasculature is normal.

The right kidney has a normal shape and size (4.29 cm). The cortex is of increased echogenicity with poor corticomedullary distinction and a typical 1:3 cortex:medulla ratio. There is no evidence of focal perinephric inflammation or effusion. There is mild pyelectasia noted measuring 0.13 cm. There is no evidence of nephroliths, infarcts or hydroureter. Renal vasculature is normal.

Adrenal Glands

The left adrenal gland is normal in size measuring 0.35 cm at the caudal pole. It is observed in its normal position cranial to the left renal artery. It is normal in appearance (uniformly hypoechoic) and shape with no evidence of a mass effect.

The right adrenal gland is normal in size measuring 0.45 cm at the caudal pole. It is observed in its normal position between the cranial aspect of the right kidney and the caudal vena cava. It is normal in appearance (uniformly hypoechoic) and shape with no evidence of a mass effect.

Spleen

The spleen is subjectively normal in size (0.82 cm), echotexture is homogenous, and the splenic capsule is smooth with no irregularities. The blood flow through the hilus and splenic parenchyma appears normal. No focal parenchymal abnormalities are visualized.

Liver

The liver is subjectively normal in size, and echogenicity with smooth peripheral margins. The parenchyma is homogenous echotexture. The visible portions of the vasculature and biliary tract appear normal. No focal nodules or cystic lesions are observed.

The gall bladder lumen is moderately distended. The wall of the gall bladder is not thickened and has a smooth mucosal surface. Luminal contents are mild and likely incidental at this time. The cystic and common bile ducts are normal/not visible.

Gastrointestinal



PATIENT

Jackson Cabral

The stomach contains minimal luminal contents. It measures at a normal thickness of <0.36cm with some variability due to the presence of rugal folds. The distinction of the gastric wall layers is adequate and there is no impression of reduced peristaltic activity. No masses or focal lesions were observed.

SPECIES

Feline

The visualized areas of duodenum, jejunum and ileum have a relatively uniform diameter with minimal fluid distension. Wall thickness is normal. Bowel loops follow a curvilinear path with distinct wall layering maintaining the typical 1:3 muscularis:mucosa layer ratio. The duodenum measured as normal (0.24 cm in wall thickness) and the jejunum measured as normal (0.27 cm.) Visualized peristalsis appears appropriate. There were no focal lesions consistent with obstruction or a mass effect observed.

BREED

DSH

SEX

Neutered Male

The ileocecal junction was visualized and exhibited normal intact wall layering and is subjectively of normal thickness. Sections of colon are visualized with formed fecal material and gas shadowing distally. There is no observed focal or generalized colon wall thickening or loss of layering.

AGE

15 years

Pancreas

The pancreas is prominent and mottled in both limbs. There is no evidence of nodules or cystic lesions. There is no evidence of regional mesenteric inflammation or fluid.

WEIGHT

10.4 lbs

Free Abdomen

Evaluation of the peritoneal cavity did not reveal any evidence of effusion, or subjective lymphadenomegaly. The Medial iliac nodes appear normal and there was no evidence of a caudal aortic thrombus at the bifurcation. The omentum is of normal uniform echogenicity.

INTERPRETED BY

Kathleen Sennello DVM,
MS, Diplomate ACVIM
(Small Animal Internal
Medicine)

ULTRASONOGRAPHIC FINDINGS

- Pancreatic changes most consistent with chronic pancreatic remodeling.
- Bilateral renal changes consistent with chronic age related renal disease.

IMAGING PERFORMED BY

Pamela Harrigan, RDCS,
Ceterified Veterinary
Sonographer

INTERPRETATION OF THE FINDINGS & FURTHER RECOMMENDATIONS

Both kidneys are hyperechoic with reduced corticomedullary distinction. Findings are most consistent with chronic renal disease. Correlate with a urinalysis, and urine concentrating ability, as well as an SDMA level. Recommend continued monitoring of the renal values.

HOSPITAL NAME

Norfolk County
Veterinary Service

Both limbs of the pancreas are visible and mildly mottled most consistent with chronic pancreatic remodeling.

REFERRING VET

Dr. Aurora Richards

INVOICE

10746

DATE

11/13/2025





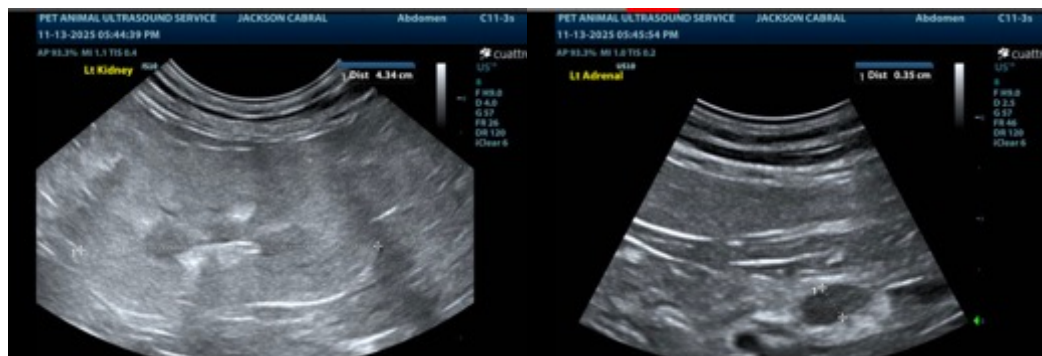

PATIENT

Jackson Cabral

SPECIES

Feline

BREED

DSH

SEX

Neutered Male

AGE

15 years

WEIGHT

10.4 lbs

INTERPRETED BY

Kathleen Sennello DVM,
MS, Diplomate ACVIM
(Small Animal Internal
Medicine)

IMAGING PERFORMED BY

Pamela Harrigan, RDCS,
Ceterified Veterinary
Sonographer

HOSPITAL NAME

Norfolk County
Veterinary Service

REFERRING VET

Dr. Aurora Richards

INVOICE

10746

DATE

11/13/2025



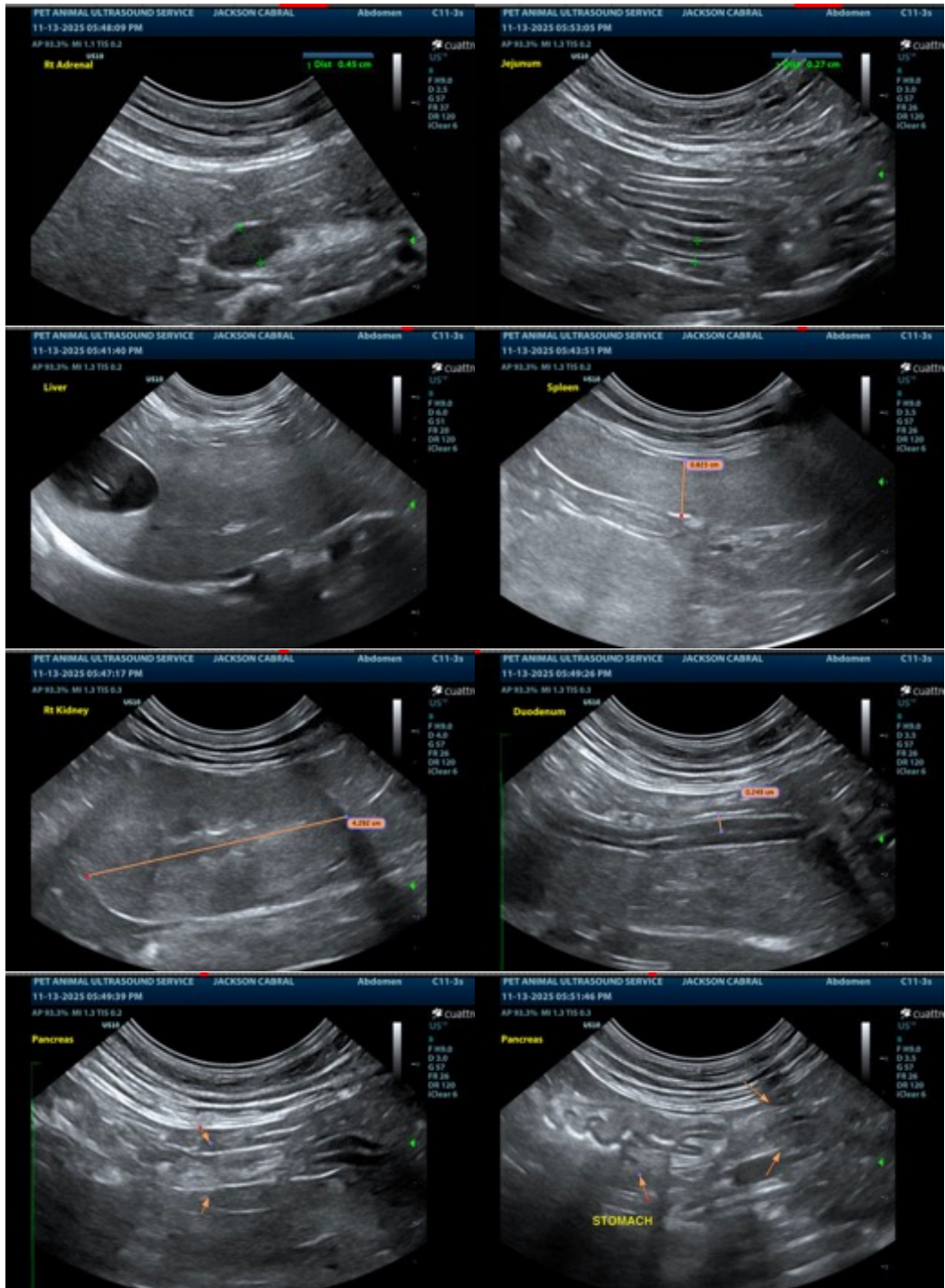

The information and recommendations provided are based on the images presented by the referring veterinarian/sonographer. No evaluation can be communicated regarding pathology that was not visible in the image/video clips provided.



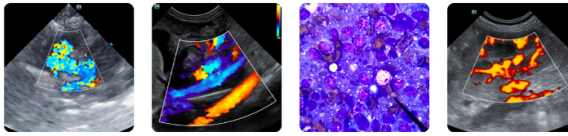

PATIENT

Jackson Cabral

SPECIES

Feline

BREED

DSH

SEX

Neutered Male

AGE

15 years

WEIGHT

10.4 lbs

INTERPRETED BY

Kathleen Sennello DVM,
MS, Diplomate ACVIM
(Small Animal Internal
Medicine)

**IMAGING
PERFORMED BY**

Pamela Harrigan, RDCS,
Ceterified Veterinary
Sonographer

HOSPITAL NAME

Norfolk County
Veterinary Service

REFERRING VET

Dr. Aurora Richards

INVOICE

10746

DATE

11/13/2025

Thank you for this referral. If the clinical or image interpretation does not parallel your findings or if I can be of any further assistance please contact me.

Kathleen Sennello DVM,MS, Diplomate ACVIM (Small animal Internal Medicine)

info@sonopath.com