



PATIENT

Blue Zaniewski

SPECIES

Canine

BREED

Doberman Pinscher

SEX

Intact Female

AGE

2 Years 3 Months

WEIGHT

73 lbs

INTERPRETED BY

Kathleen Sennello DVM,
 MS, Diplomate ACVIM
 (Small Animal Internal
 Medicine)

IMAGING PERFORMED BY

Dr. Ken Leal

HOSPITAL NAME

Newton Veterinary
 Hospital

REFERRING VET

Dr. Chan

INVOICE

72374

DATE

1/22/26

PRESENTING CLINICAL SIGNS

Suspected pyometra vs diestrus. Elevated liver enzymes. Medications: None.

Abnormal PE/Chem/CBC/UA Results: ALT = 648 AlkPhos = 1221

ULTRASONOGRAPHIC EXAMINATION OF THE ABDOMEN

Urinary System

The urinary bladder is moderately distended with anechoic urine. The Bladder wall, trigone, ureteral papillae and visible urethra (to a depth of 2cm) appear normal with no evidence of wall thickening, mucosal irregularities, masses or cystic calculi.

The left kidney has a normal shape and size (5.77 cm). Overall echogenicity is normal with adequate corticomedullary distinction and a typical 1:3 cortex:medulla ratio. There is no evidence of focal perinephric inflammation or effusion. There is no evidence of pyelectasia, nephroliths, infarcts or hydroureter. Renal vasculature is normal.

The right kidney has a normal shape and size (7.63 cm). Overall echogenicity is normal with adequate corticomedullary distinction and a typical 1:3 cortex:medulla ratio. There is no evidence of focal perinephric inflammation or effusion. There is no evidence of pyelectasia, nephroliths, infarcts or hydroureter. Renal vasculature is normal.

Adrenal Glands

The left adrenal gland is normal in size measuring 0.44 cm at the cranial pole and 0.56 cm at the caudal pole. It is observed in its normal position cranial to the left renal artery. It is normal in appearance (uniformly hypoechoic) and shape with no evidence of a mass effect.

The right adrenal gland is normal in size measuring 1.55 cm at the cranial pole and 0.69 cm at the caudal pole. It is observed in its normal position between the cranial aspect of the right kidney and the caudal vena cava. It is normal in appearance (uniformly hypoechoic) and shape with no evidence of a mass effect.

Spleen

The spleen is subjectively normal in size (2.47 cm), echotexture is homogenous, and the splenic capsule is smooth with no irregularities. The blood flow through the hilus and splenic parenchyma appears normal. No focal parenchymal abnormalities are visualized.

Liver

The liver is subjectively normal in size, and echogenicity with smooth peripheral margins. The parenchyma is homogenous echotexture. The visible portions of the vasculature and biliary tract appear normal. No focal nodules or cystic lesions are observed.

The gall bladder lumen is moderately distended. The wall of the gall bladder is not thickened and has a smooth mucosal surface. Luminal contents are mild and likely incidental at this time. The cystic and common bile ducts are normal/not visible.



PATIENT

Blue Zaniewski

SPECIES

Canine

BREED

Doberman Pinscher

SEX

Intact Female

AGE

2 Years 3 Months

WEIGHT

73 lbs

INTERPRETED BY

Kathleen Sennello DVM,
MS, Diplomate ACVIM
(Small Animal Internal
Medicine)

IMAGING PERFORMED BY

Dr. Ken Leal

HOSPITAL NAME

Newton Veterinary
Hospital

REFERRING VET

Dr. Chan

INVOICE

72374

DATE

1/22/26

Gastrointestinal

The stomach contains mild fluid and ingesta. It measures at a normal thickness of <0.7cm with some variability due to the presence of rugal folds. The distinction of the gastric wall layers is adequate and there is no impression of reduced peristaltic activity. No masses or focal lesions were observed.

The visualized areas of duodenum, jejunum and ileum have a relatively uniform diameter with minimal fluid distension. Wall thickness is normal. Bowel loops follow a curvilinear path with distinct wall layering maintaining the typical 1:3 muscularis:mucosa layer ratio. Duodenum wall measures 0.57 cm. Jejunum wall measures 0.35 cm. Visualized peristalsis appears appropriate. There were no focal lesions consistent with obstruction or a mass effect observed.

Sections of colon are visualized with formed fecal material and gas shadowing distally. There is no observed focal or generalized colon wall thickening or loss of layering.

Pancreas

The area of the pancreas is normal and isoechoic to surrounding mesentery. There is no evidence of nodules or cystic lesions. There is no evidence of regional mesenteric inflammation or fluid.

Free Abdomen

Evaluation of the peritoneal cavity did not reveal any evidence of effusion, or subjective lymphadenomegaly. The Medial iliac nodes appear normal and there was no evidence of a caudal aortic thrombus at the bifurcation. The omentum is of normal uniform echogenicity.

Other

No abnormalities are noted associated with the uterus (primarily visualized at the uterine body).

ULTRASONOGRAPHIC FINDINGS

- No significant ultrasonographic lesions visualized.

INTERPRETATION OF THE FINDINGS & FURTHER RECOMMENDATIONS

The liver and gallbladder appear normal with no focal lesions visualized. Unfortunately, there are many causes for elevations in liver enzymes that cannot be definitively diagnosed by ultrasound alone. These include inflammatory, infectious, toxic, and other primary hepatopathies. Consider the following:

- Recommend pre- and post-prandial bile acids to assess liver function.
- Consider screening for Leptospirosis if clinically appropriate.
- Review any medications, new treats, etc., or exposure to any chemical that could be contributing to liver enzyme elevations.
- A fine needle aspirate of the liver could be considered if there is concern for underlying round cell neoplasia.

If liver enzymes are persistently elevated and/or liver function testing is abnormal, then consider liver biopsies with samples for histopathology, culture and copper levels.

If desired, you could consider empirical therapy for acute liver injury with a course of Ursodiol, Denamarin and antibiotics prior to pursuing more invasive diagnostics.



PATIENT

Blue Zaniewski

SPECIES

Canine

BREED

Doberman Pinscher

SEX

Intact Female

AGE

2 Years 3 Months

WEIGHT

73 lbs

INTERPRETED BY

Kathleen Sennello DVM,
 MS, Diplomate ACVIM
 (Small Animal Internal
 Medicine)

**IMAGING
 PERFORMED BY**

Dr. Ken Leal

HOSPITAL NAME

Newton Veterinary
 Hospital

REFERRING VET

Dr. Chan

INVOICE

72374

DATE

1/22/26





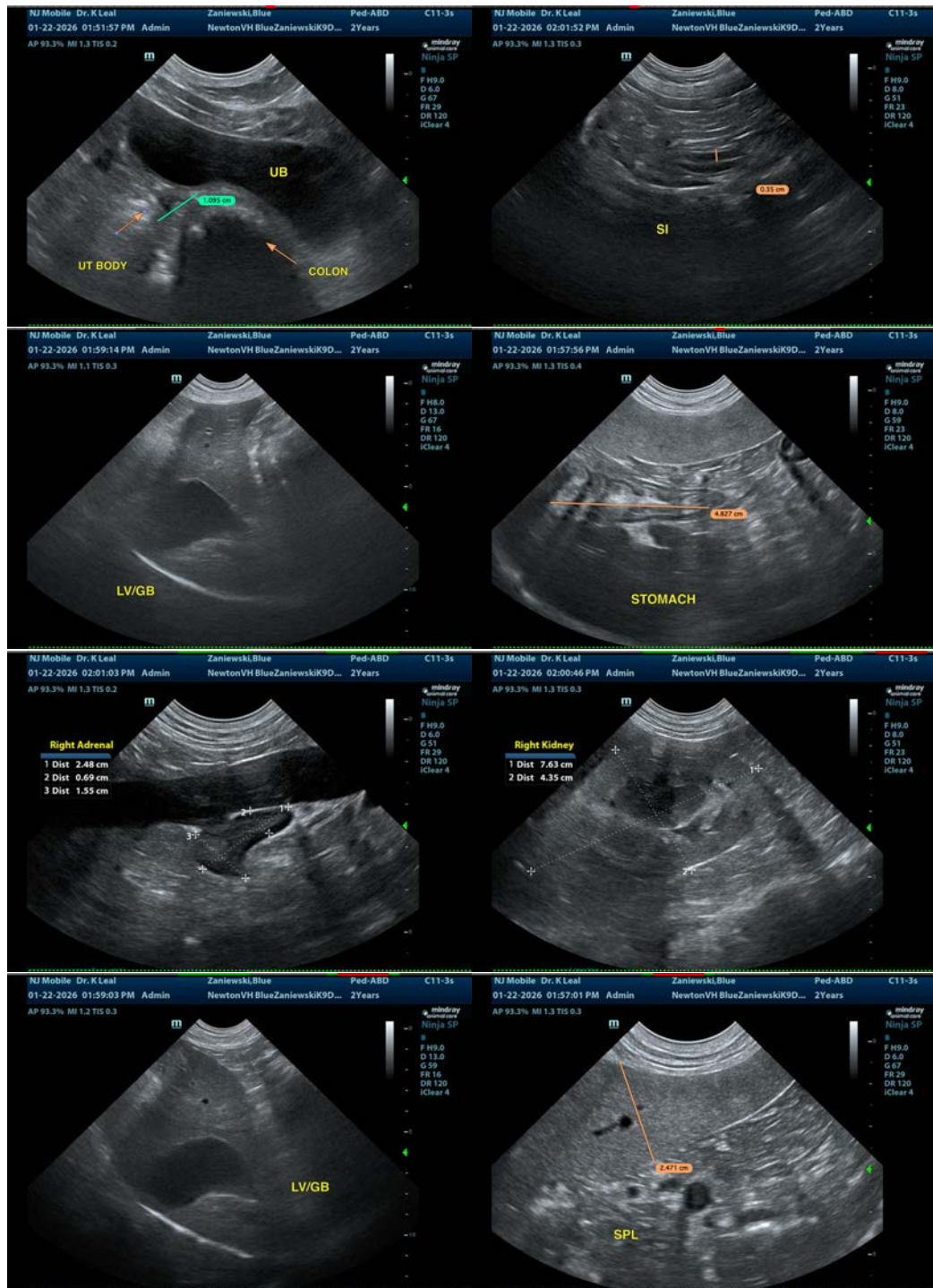

PATIENT

Blue Zaniewski

SPECIES

Canine

BREED

Doberman Pinscher

SEX

Intact Female

AGE

2 Years 3 Months

WEIGHT

73 lbs

INTERPRETED BY

Kathleen Sennello DVM,
 MS, Diplomate ACVIM
 (Small Animal Internal
 Medicine)

IMAGING PERFORMED BY

Dr. Ken Leal

HOSPITAL NAME

Newton Veterinary
 Hospital

REFERRING VET

Dr. Chan

INVOICE

72374

DATE

1/22/26



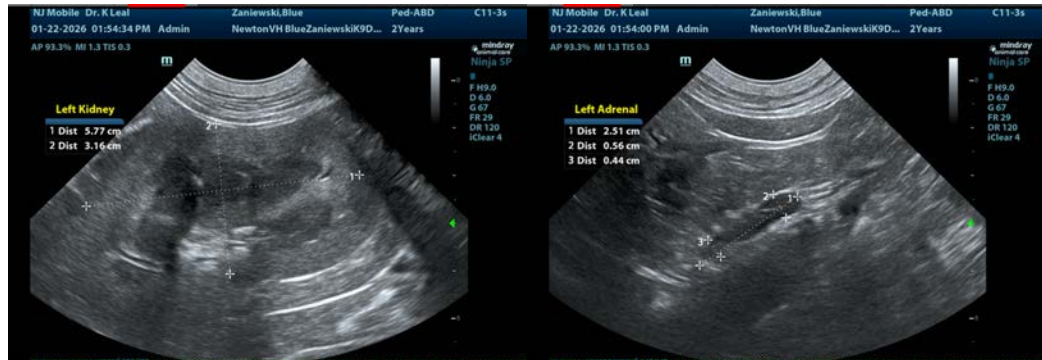

The information and recommendations provided are based on the images presented by the referring veterinarian/sonographer. No evaluation can be communicated regarding pathology that was not visible in the image/video clips provided.

Thank you for this referral. If the clinical or image interpretation does not parallel your findings or if I can be of any further assistance please contact me.

Kathleen Sennello DVM,MS, Diplomate ACVIM (Small animal Internal Medicine)

info@sonopath.com