



## PATIENT

Wendy Della Torre

## SPECIES

Feline

## BREED

DSH/Calico

## SEX

Spayed Female

## AGE

9 Years

## WEIGHT

16

## INTERPRETED BY

Karen Ebersole, DVM,  
DABVP (Canine and  
Feline practice)

## IMAGING PERFORMED BY

JK

## HOSPITAL NAME

Hamburg VC

## REFERRING VET

Dr. Branning

## INVOICE

35680

## DATE

11/28/25

## PRESENTING CLINICAL SIGNS

History: Hematuria  
Abnormal PE/Chem/CBC/UA Results: UA pending

## ULTRASONOGRAPHIC EXAMINATION OF THE ABDOMEN

### *Urinary System*

The bladder was a normal size and shape for level of filling. There was irregular thickening of the bladder wall that maintained normal wall layering. The mucosal surface was mildly irregular. There were luminal hyperechoic, focal densities, with distal acoustic shadowing. A grouping of likely smaller bladder stones and bladder sand measured 1.3 cm in length x 0.6 cm. The pelvic urethra was visualized to a depth of 2.0 cm past the cystourethral junction. There was mild intraurethral sand visible.

Both kidneys were normal in size with a mildly irregular capsule contour. There was a moderate increase in cortical echogenicity. The corticomedullary junction was mildly indistinct. There were variably sized, non-obstructive medullary mineralization present without pelvic dilation. The left kidney measured 4.3 cm in length. The right kidney measured 4.3 cm in length.

The iliac trifurcation was visualized and evaluated. There was normal vascular perfusion with no evidence of thrombus formation. There was no visible lymphadenopathy.

### *Adrenal Glands*

Both adrenal glands were normal in size, with a normal ovoid shape. The parenchyma was homogeneous. The left adrenal gland measured 0.3 cm in width. The right adrenal gland measured 0.3 cm in width.

### *Spleen*

The spleen was mildly increased in size with an irregular shape. The capsule contour was overall smooth. The spleen appeared to be folded upon itself in the body of the spleen, which may be an incidental finding. The parenchyma was diffusely homogenous with no overt nodules or masses. The vasculature showed good vascularity with power doppler at the hilus.

### *Liver/Gallbladder*

The liver was normal in size and shape, with a smooth capsule contour. The hepatic parenchyma displayed normal echotexture and normal portal markings. The hepatic vasculature was normal in volume and structure. The gall bladder was normal in size and contents. The cystic and common bile ducts were normal with no evidence of obstruction or inflammation.

### *Gastrointestinal*

The visible gastric walls were of normal thickness and layering. The stomach contained shadowing ingesta without overt evidence of obstruction to pyloric outflow. The small intestine displayed normal curvilinear patterns throughout. Subjectively normal wall thickness and layering was maintained. The visible colon wall was normal in thickness and layering. There were no visible masses or focal lesions in the GI tract.

### *Pancreas*



**PATIENT**

Wendy Della Torre

**SPECIES**

Feline

**BREED**

DSH/Calico

**SEX**

Spayed Female

**AGE**

9 Years

**WEIGHT**

16

**INTERPRETED BY**

Karen Ebersole, DVM,  
DABVP (Canine and  
Feline practice)

**IMAGING  
PERFORMED BY**

JK

**HOSPITAL NAME**

Hamburg VC

**REFERRING VET**

Dr. Branning

**INVOICE**

35680

**DATE**

11/28/25

The pancreas was isoechoic to the surrounding mesentery with normal size, shape and capsule contour. There was no evidence of inflammation or masses within the right and left limbs or body of the pancreas.

**Free Abdomen**

There was no visible free peritoneal fluid or mesenteric lymphadenopathy.

**ULTRASONOGRAPHIC FINDINGS**

- Bladder stones- suspect accumulation of small stones +/- bladder sand
- Urethral sand and urethritis
- Age-related renal changes with mineralization
- Folded spleen- suspect incidental finding (if no clinical signs)

**INTERPRETATION OF THE FINDINGS & FURTHER RECOMMENDATIONS**

Cystotomy with flushing of the bladder and urethra of the bladder sand and removal of any small stones is indicated.





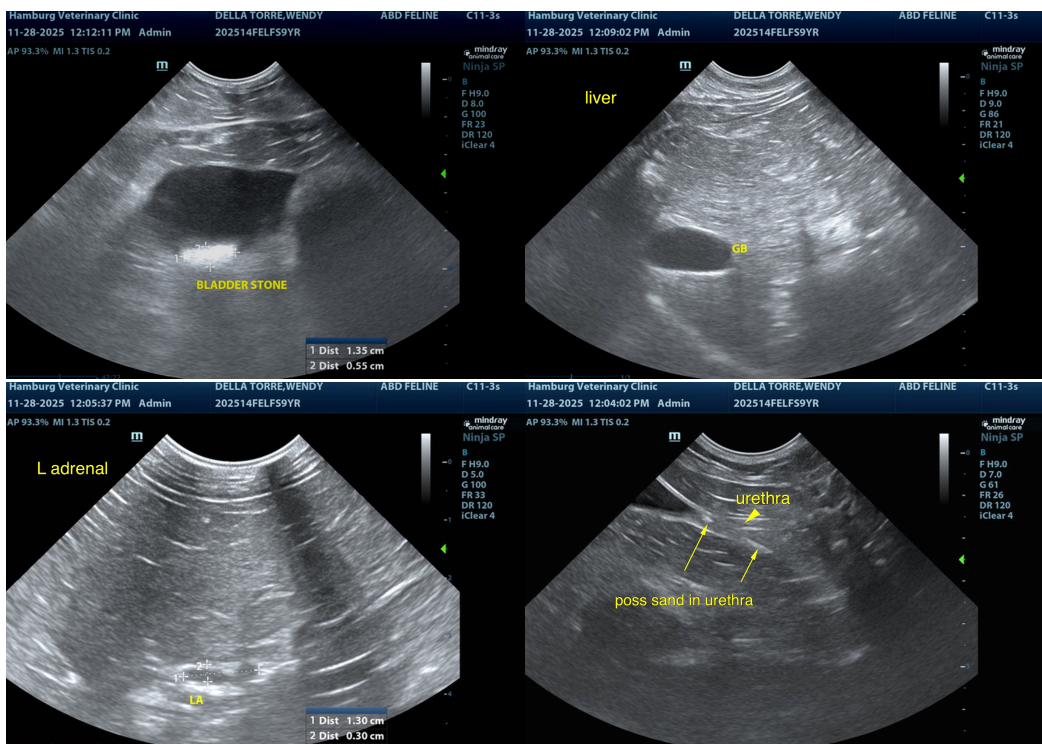

## PATIENT

Wendy Della Torre

## SPECIES

Feline

## BREED

DSH/Calico

## SEX

Spayed Female

## AGE

9 Years

## WEIGHT

16

## INTERPRETED BY

Karen Ebersole, DVM,  
DABVP (Canine and  
Feline practice)

## IMAGING PERFORMED BY

JK

## HOSPITAL NAME

Hamburg VC

## REFERRING VET

Dr. Branning

## INVOICE

35680

## DATE

11/28/25



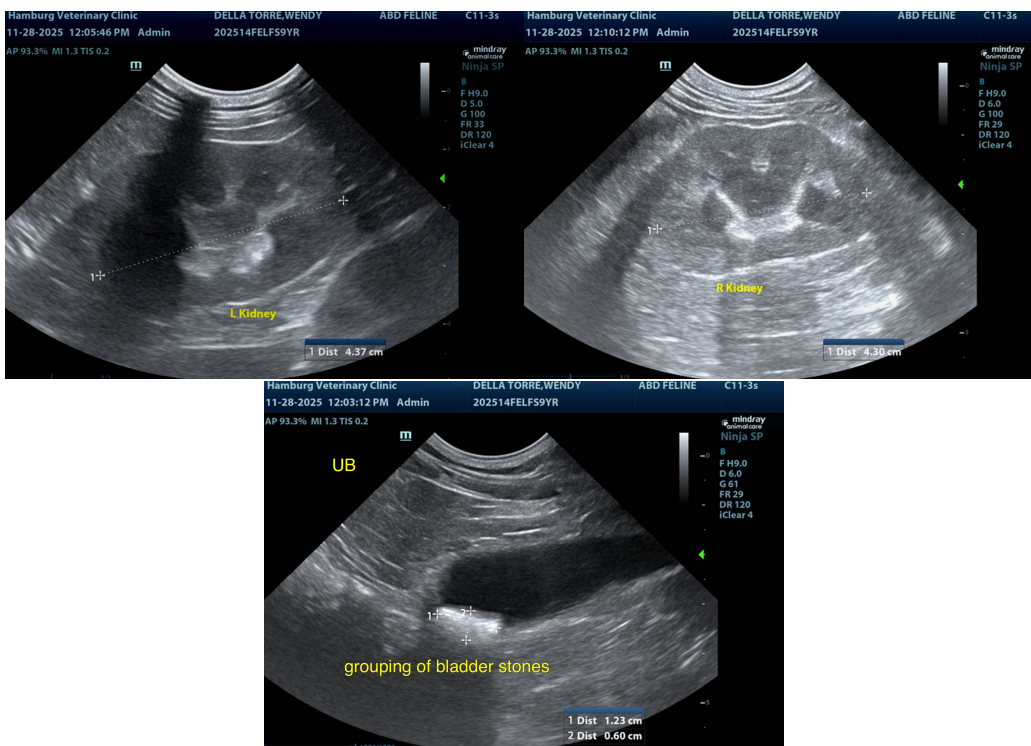

The information and recommendations provided are based on the images presented by the referring veterinarian/sonographer. No evaluation can be communicated regarding pathology that was not visible in the image/video clips provided.

Thank you for this referral. If the clinical or image interpretation does not parallel your findings or if I can be of any further assistance, please contact me.

Karen Ebersole, DVM, DABVP (Canine and Feline practice)

info@SonoPath.com