

**PATIENT**

Petunia Wink

**SPECIES**

Canine

**BREED**

French Bulldog

**SEX**

Spayed Female

**AGE**

6 Years

**WEIGHT**

26.8 Pounds

**INTERPRETED BY**

James Wood, DVM,  
 DACVIM (Cardiology)

**IMAGING PERFORMED BY**

Andrea Nicastro, DVM,  
 DACVIM

**HOSPITAL NAME**

Sun Dog Cat Moon

**REFERRING VET**

Dr. Abby Clayton

**INVOICE**

37415

**DATE**

6/8/26

**PRESENTING CLINICAL SIGNS**

History: New 1/6 murmur

Abnormal PE/Chem/CBC/UA Results: BPs: 145/107 (MAP - 125); 149/32 (MAP - 98)

**ULTRASONOGRAPHIC EXAMINATION OF THE HEART**

<b>CANINE CARDIAC PARAMETERS</b>	<b>LA long axis</b>	<b>LAmxN</b>	<b>Ao long axis</b>	<b>LA/AO (Heart Base; Swe, short axis)</b>	<b>LA/AO long axis</b>	<b>LVIDd</b>	<b>LVIDdN</b>
<b>NORMAL PARAMETER</b>		<1.57		<1.6	<2.5		<1.7
<b>PATIENT</b>	3.16	1.43	1.2	1.56	2.6	3.57	1.59
<b>CARDIAC PARAMETERS</b>	<b>Body Weight (kg)</b>	<b>AV VMAX (m/s)</b>	<b>PV MAX (m/s)</b>	<b>MR VMAX (m/s)</b>	<b>TR VMAX (m/s)</b>	<b>FS (%)</b>	<b>LVIDsN</b>
<b>NORMAL PARAMETER</b>		0.7-1.7	0.7-1.6			22 - 49%	<0.9
<b>PATIENT</b>	13	2.19	1.05	6.0	--	40.3	0.78
<b>CARDIAC PARAMETERS</b>	<b>HR (bpm)</b>	<b>MV E (m/s)</b>	<b>MV A (m/s)</b>	<b>MV E/A (m/s)</b>	<b>EF (%)</b>	<b>IVSdN</b>	<b>LVFWdN</b>
<b>NORMAL PARAMETER</b>						<0.6	<0.6
<b>PATIENT</b>	88	1.06	0.66	1.6	72.1	0.44	0.45

**Cardiac Presentation**

The mitral valve leaflets are mildly thickened with mild eccentric and posteriorly directed mitral valve insufficiency. There is no prolapse of the mitral valve leaflets. The left atrial size is normal. Left ventricular internal dimensions during diastole are within normal limits and the global left ventricular systolic function is normal. There is normal right atrial size with trace tricuspid regurgitation. There is no prolapse of the tricuspid valve leaflets and no evidence of pulmonary hypertension. The right ventricle subjectively appears normal in structure and function. The aortic and pulmonary valves have normal appearance and motion, and the corresponding outflow velocities are within normal limits (the aortic velocity is consistent with an audible murmur). There is no evidence of pulmonary or aortic valve



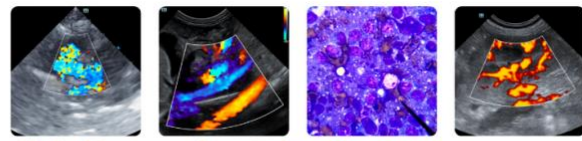

**PATIENT**

Petunia Wink

**SPECIES**

Canine

**BREED**

French Bulldog

**SEX**

Spayed Female

**AGE**

6 Years

**WEIGHT**

26.8 Pounds

**INTERPRETED BY**

James Wood, DVM,  
DACVIM (Cardiology)

**IMAGING PERFORMED BY**

Andrea Nicastro, DVM,  
DACVIM

**HOSPITAL NAME**

Sun Dog Cat Moon

**REFERRING VET**

Dr. Abby Clayton

**INVOICE**

37415

**DATE**

6/8/26

insufficiency. The aorta appears normal. The pulmonary artery and associated branches appear normal. There is no evidence of pleural effusion, pericardial effusion, or intracardiac masses.

**ULTRASONOGRAPHIC FINDINGS**

- MMVD- ACVIM stage B1
- Trace tricuspid insufficiency

**INTERPRETATION OF THE FINDINGS & FURTHER RECOMMENDATIONS**

The echocardiogram showed evidence of myxomatous mitral valve disease. Based on this echocardiogram, the left atrial and left ventricular chamber sizes do not meet the criteria for the initiation of pimobendan. No medications are recommended at this time. The overall risk of adverse cardiovascular outcomes is considered very low in the near future. This is, however, a progressive disease, and as such repeat echocardiogram in ~9-12 months is recommended to screen for progression. Recheck sooner if there is a new cough, increase in the resting RR, or other concern for progressive cardiac disease. Recheck for an echocardiogram in 9-12 months or sooner if concerns arise.

**Monitoring**

It is very important to catch any clinical signs concerning for emerging CHF as early as possible. The client should be closely monitoring and ideally tracking the sleeping respiratory rate. The sleeping RR should be between 10-30 breaths per minute or less (ideally in the teens or low 20s). **If the resting RR is trending upward**, consistently >35/min while resting/sleeping AND/OR there is a new or progressive cough, the patient should be seen urgent for evaluation to determine if CHF is developing. \*RECHECK ASAP for thoracic radiographs if there is a new cough or increase in RR to detect early CHF and avoid ER presentation\*\*



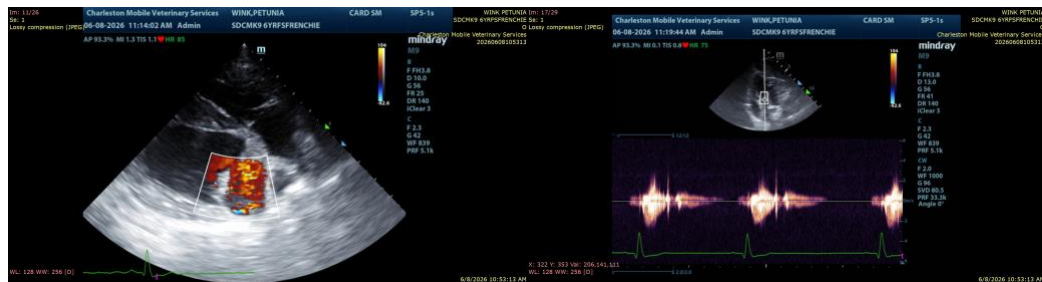

**The information and recommendations provided are based on the images presented by the referring veterinarian/sonographer. No evaluation can be communicated regarding pathology that was not visible in the image/video clips provided.**

Thank you for this referral. If the clinical or image interpretation does not parallel your findings or if I can be of any further assistance please contact me.

James Wood, DVM, DACVIM (Cardiology)



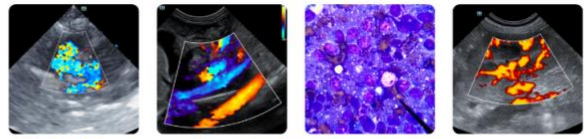

**PATIENT**

[info@SonoPath.com](mailto:info@SonoPath.com)

Petunia Wink

**SPECIES**

Canine

**BREED**

French Bulldog

**SEX**

Spayed Female

**AGE**

6 Years

**WEIGHT**

26.8 Pounds

**INTERPRETED BY**

James Wood, DVM,  
DACVIM (Cardiology)

**IMAGING  
PERFORMED BY**

Andrea Nicastro, DVM,  
DACVIM

**HOSPITAL NAME**

Sun Dog Cat Moon

**REFERRING VET**

Dr. Abby Clayton

**INVOICE**

37415

**DATE**

6/8/26