



PATIENT

Casey Caria

SPECIES

Canine

BREED

Mixed Breed

SEX

Neutered Male

AGE

12 Years

WEIGHT

16 Pounds

INTERPRETED BY

James Wood, DVM,
DACVIM (Cardiology)

IMAGING PERFORMED BY

Julia Bakker, DVM

HOSPITAL NAME

Orange Blossom VI

REFERRING VET

Shane Culp, DVM

INVOICE

37295

DATE

6/2/26

PRESENTING CLINICAL SIGNS

History: 6 month recheck for stage B1 MVD. Previous echo attached. No changes clinically, no murmur.

ULTRASONOGRAPHIC EXAMINATION OF THE HEART

| CANINE CARDIAC PARAMETERS | LA long axis | LAmxN | Ao long axis | LA/AO (Heart Base; Swe, short axis) | LA/AO long axis | LVIDd | LVIDdN |
|---------------------------|------------------|---------------|--------------|-------------------------------------|-----------------|----------|--------|
| NORMAL PARAMETER | | <1.57 | | <1.6 | <2.5 | | <1.7 |
| PATIENT | 2.39 | 1.3 | 1.03 | 1.58 | 2.32 | 2.65 | 1.42 |
| CARDIAC PARAMETERS | Body Weight (kg) | AV VMAX (m/s) | PV MAX (m/s) | MR VMAX (m/s) | TR VMAX (m/s) | FS (%) | LVIDsN |
| NORMAL PARAMETER | | 0.7-1.7 | 0.7-1.6 | | | 22 - 49% | <0.9 |
| PATIENT | 7.27 | 1.7 | 1.08 | 5.22 | -- | 45.5 | 0.61 |
| CARDIAC PARAMETERS | HR (bpm) | MV E (m/s) | MV A (m/s) | MV E/A (m/s) | EF (%) | IVSdN | LVFWdN |
| NORMAL PARAMETER | | | | | | <0.6 | <0.6 |
| PATIENT | 143 | -- | -- | -- | 78.9 | -- | -- |

Cardiac Presentation

The mitral valve leaflets are mildly thickened with mild eccentric and posteriorly directed mitral valve insufficiency. There is no prolapse of the mitral valve leaflets. The left atrial size is normal. Left ventricular internal dimensions during diastole are within normal limits and the global left ventricular systolic function is normal. There is normal right atrial size with no tricuspid regurgitation. There is no prolapse of the tricuspid valve leaflets and no evidence of pulmonary hypertension based upon tricuspid regurgitant velocities. The right ventricle subjectively appears normal in structure and function. The aortic and pulmonary valves have normal appearance and motion, and the corresponding outflow velocities are within normal limits. There is no evidence of pulmonary or aortic valve insufficiency. The aorta appears normal. The pulmonary artery and associated branches appear normal. There is no evidence of pleural effusion, pericardial effusion, or intracardiac masses.



PATIENT

Casey Caria

SPECIES

Canine

BREED

Mixed Breed

SEX

Neutered Male

AGE

12 Years

WEIGHT

16 Pounds

INTERPRETED BY

James Wood, DVM,
DACVIM (Cardiology)

IMAGING PERFORMED BY

Julia Bakker, DVM

HOSPITAL NAME

Orange Blossom VI

REFERRING VET

Shane Culp, DVM

INVOICE

37295

DATE

6/2/26

ULTRASONOGRAPHIC FINDINGS

- MMVD- ACVIM stage B1

INTERPRETATION OF THE FINDINGS & FURTHER RECOMMENDATIONS

The echocardiogram showed evidence of myxomatous mitral valve disease. Based on this echocardiogram, the left atrial and left ventricular chamber sizes do not meet the criteria for the initiation of pimobendan. No medications are recommended at this time. The overall risk of adverse cardiovascular outcomes is considered very low in the near future. This is, however, a progressive disease, and as such repeat echocardiogram in ~9-12 months is recommended to screen for progression. Recheck sooner if there is a new cough, increase in the resting RR, or other concern for progressive cardiac disease. Recheck for an echocardiogram in 9-12 months or sooner if concerns arise.

Monitoring

It is very important to catch any clinical signs concerning for emerging CHF as early as possible. The client should be closely monitoring and ideally tracking the sleeping respiratory rate. The sleeping RR should be between 10-30 breaths per minute or less (ideally in the teens or low 20s). **If the resting RR is trending upward, consistently >35/min while resting/sleeping AND/OR there is a new or progressive cough, the patient should be seen urgent for evaluation to determine if CHF is developing. *RECHECK ASAP for thoracic radiographs if there is a new cough or increase in RR to detect early CHF and avoid ER presentation****



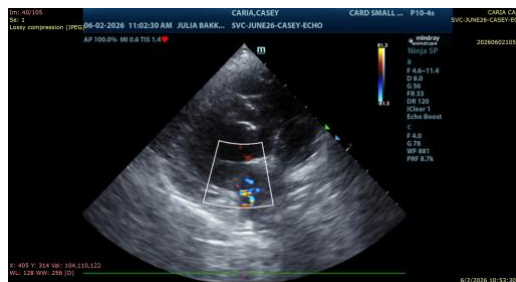

The information and recommendations provided are based on the images presented by the referring veterinarian/sonographer. No evaluation can be communicated regarding pathology that was not visible in the image/video clips provided.

Thank you for this referral. If the clinical or image interpretation does not parallel your findings or if I can be of any further assistance please contact me.

James Wood, DVM, DACVIM (Cardiology)

info@SonoPath.com