



PATIENT PRESENTING CLINICAL SIGNS

PATIENT Can Roman History: Patient came in for a routine wellness exam. No clinical signs associated to any condition seen at this time.

SPECIES Abnormal PE/Chem/CBC/UA Results: cbc - mild non regenerative anemia seen chem - alt mildly elevated SDMA mildly elevated In May, patient was dx with Ehrlichiosis and Anaplasmosis received a course of Tx minocycline and imizol
Canine

RADIOGRAPHIC STUDY OF THE THORAX

BREED

Labrador The body condition score is 6-7/9 with smooth alternating layers of fat and soft tissue opacity.
The bony structures appear physiological.

SEX

Neutered Male The degree of pulmonary expansion is good. The lungs are in contact with the thoracic boundaries and the tips are pointed. The lobar vessels are clearly visible to the tertiary branches. The bronchial tree is thin walled and tapers uniformly towards the periphery.

AGE

10 Years The cranial mediastinum is of physiological size and opacity. The trachea diverges from the thoracic vertebrae and the carina is located at T5.
The cardiac silhouette occupies 75% of the chest height and 2.5 intercostal spaces. No chamber or outflow tract enlargement is evident.

INTERPRETED BY

Heike Rudolf, DVM,
Dr. med. Vet.,
DipECVDI DVR

RADIOGRAPHIC DIAGNOSIS

- I can see no abnormalities

HOSPITAL NAME

Paseos VC

INTERPRETATION OF THE FINDINGS & FURTHER RECOMMENDATIONS

The submitted radiographs appear physiological.

REFERRING VET

Dr. Ortiz

INVOICE

12956

DATE

9/7/21



PATIENT

Can Roman

SPECIES

Canine

BREED

Labrador



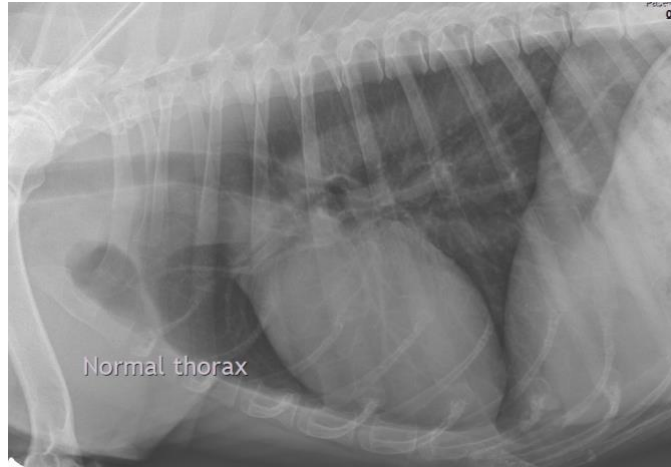

SEX

Neutered Male

The information and recommendations provided are based on the images presented by the referring veterinarian. No evaluation can be communicated regarding pathology that was not visible in the image/video clips provided.

AGE

10 Years

Thank you for this referral. If the clinical or image interpretation does not parallel your findings or if I can be of any further assistance please contact me.

Heike Rudorf, DVM, Dr. med. vet., DipECVDI, DVR
dr.h.rudorf@gmail.com

INTERPRETED BY

Heike Rudorf, DVM,
Dr. med. Vet.,
DipECVDI DVR

HOSPITAL NAME

Paseos VC

REFERRING VET

Dr. Ortiz

INVOICE

12956

DATE

9/7/21