



PATIENT PRESENTING CLINICAL SIGNS

Stella Schuh History: Left thoracic limb Intermittent limping 2 months

RADIOGRAPHIC STUDY OF LEFT ELBOW AND CARPI

SPECIES

The soft tissue structures appear to be symmetrically developed.

Canine

The proximal humeral growth plate is open.

BREED

The bones are well mineralized, have a normal trabecular structure and smooth, continuous surfaces.

Mixed

Cortical-medullary development and differentiation of the long bones are physiological.

SEX

The elbow joints show smooth subchondral bone surfaces. The anconeal process is not clearly outlined but there may be new bone formation on its dorsal aspect. Joint swelling is not apparent.

Spayed Female

RADIOGRAPHIC DIAGNOSIS

- Possible new bone anconeal process

AGE

INTERPRETATION OF THE FINDINGS & FURTHER RECOMMENDATIONS

13 Months

Should pain be present in the elbow joint, a CT examination is necessary to rule out a fragmented coronoid process.

INTERPRETED BY

Heike Rudorf, DVM,
Dr. med. Vet.,
DipECVDI DVR

HOSPITAL NAME

New Bridge VP

REFERRING VET

Dr. Abina Glennon



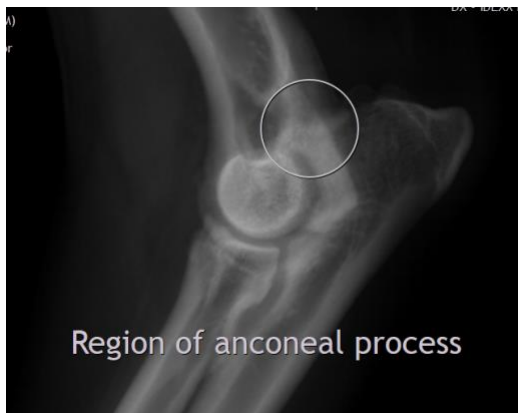

The information and recommendations provided are based on the images presented by the referring veterinarian/sonographer. No evaluation can be communicated regarding pathology that was not visible in the image/video clips provided.

INVOICE

16466

Thank you for this referral. If the clinical or image interpretation does not parallel your findings or if I can be of any further assistance please contact me.

DATE

7/1/22



PATIENT Heike Rudolf, DVM, Dr. med. vet., DipECVDI, DVR
dr.h.rudorf@gmail.com

Stella Schuh

SPECIES

Canine

BREED

Mixed

SEX

Spayed Female

AGE

13 Months

INTERPRETED BY

Heike Rudolf, DVM,
Dr. med. Vet.,
DipECVDI DVR

HOSPITAL NAME

New Bridge VP

REFERRING VET

Dr. Abina Glennon

INVOICE

16466

DATE

7/1/22