



PATIENT PRESENTING CLINICAL SIGNS

JJ Schmidlin Indoor/ Outdoor kitty, owner noted small sore on chin.
 Abnormal PE/Chem/CBC/UA Results: Oral Cavity: moderate to heavy dental tartar present, mild gingivitis Skin: Good hair coat. Erythema on chin, when squeezed, blood and thick white material comes out, area somewhat firm to touch Abd/GI: no abnormalities on abdominal palpation

SPECIES

Feline

RADIOGRAPHIC STUDY OF THE ABDOMEN

BREED

2 orthogonal views

DSH

RADIOGRAPHIC FINDINGS

The body condition score is 7/9 .

SEX

The bony structures appear physiological.

NM

A large amount of intraabdominal and retroperitoneal fat is present; a semicircular, mineral opacity is visible on the lateral view between the caudal abdominal wall and a jejunal loop.

AGE

The liver is located within the costal arch and the caudo-ventral lobe is pointed.

8 Years, 5 Months

The spleen appears physiological.

INTERPRETED BY

Heike Rudolf, DVM,
 Dr. med. Vet.,
 DipECVDI DVR

The stomach contains a small amount of food and air; distribution and size of the small intestinal loop appear physiological. Colon and rectum contain a moderate amount of terminally forms fecal matter.

Gastro-intestinal and urinary tract appear physiological.

HOSPITAL NAME

DPC Veterinary
 Hospital

The sublumbar region appears physiological.

RADIOGRAPHIC DIAGNOSIS

- Mineral opacity, lateral view only
- Obesity

REFERRING VET

Dr. White

INTERPRETATION OF THE FINDINGS & FURTHER RECOMMENDATIONS

The mineral opacity may be located on the table and thus represent an artefact. Intra-abdominally it most likely represent fat calcification

INVOICE

50067

DATE

2-4-22



PATIENT

JJ Schmidlin

SPECIES

Feline

BREED

DSH

SEX

NM

AGE

8 Years, 5 Months

INTERPRETED BY

Heike Rudolf, DVM,
Dr. med. Vet.,
DipECVDI DVR

HOSPITAL NAME

DPC Veterinary
Hospital

REFERRING VET

Dr. White

INVOICE

50067

DATE

2-4-22



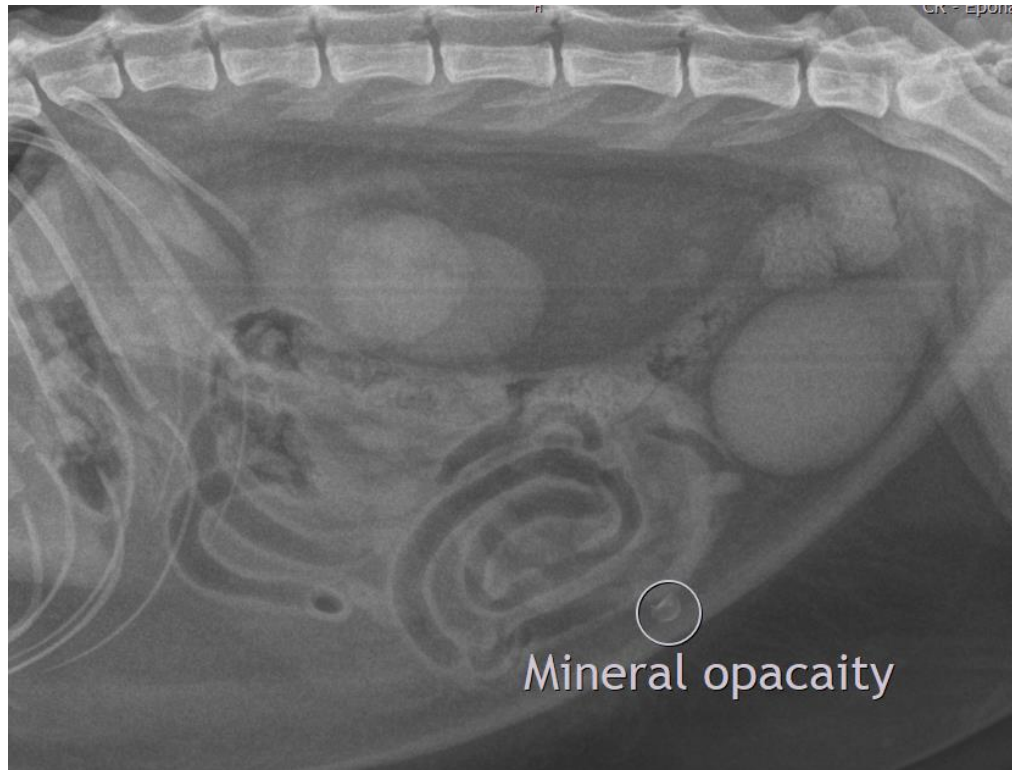

The information and recommendations provided are based on the images presented by the referring veterinarian/sonographer. No evaluation can be communicated regarding pathology that was not visible in the image/video clips provided.

Thank you for this referral. If the clinical or image interpretation does not parallel your findings or if I can be of any further assistance please contact me.

Heike Rudolf, DVM, Dr. med. vet., DipECVDI, DVR
Dr.H.Rudorf@gmail.com