



PATIENT PRESENTING CLINICAL SIGNS

Perry Love History: Abdominal Ultrasound revealed left adrenal mass, checking today for Metastasis. Upper airway stridor/sterdor noted.

SPECIES RADIOGRAPHIC STUDY OF THE THORAX

Canine The body condition score is 6/9 with smooth alternating layers of fat and soft tissue opacity.

A moderate amount of new bone is present on both elbow joints.

BREED

Canine The bony structures appear physiological.

SEX

Neutered Male The degree of pulmonary expansion on the lateral views is fair at best. The lungs are in contact with the thoracic boundaries and the tips are pointed. The lobar vessels are visible and have a physiological size. The cranial mediastinum is of physiological size and opacity. The trachea runs parallel to the thoracic vertebrae and acutely dips at the carina.

AGE

8 Years The cardiac silhouette occupies 90% of the chest height and 3.5 intercostal spaces (VHS 12). No chamber or outflow tract enlargement is evident. The gastric axis is rotated caudally

INTERPRETED BY

RADIOGRAPHIC DIAGNOSIS

Heike Rudolf, DVM,
Dr. med. Vet.,
DipECVDI DVR

- I can see no lung metastases
- Hepatomegaly

INTERPRETATION OF THE FINDINGS & FURTHER RECOMMENDATIONS

HOSPITAL NAME

Belvedere VC The hepatomegaly is most likely related to the adrenal gland enlargement found on ultrasound and would then be compatible with Cushing's disease. Depending on the breed a VHS of 12 can still be normal. However, echocardiography is recommended if a murmur is present. Small metastases and mild lymphadenomegaly are best imaged with CT.

REFERRING VET

Lawrence Eden BVSc

INVOICE

12728

DATE

2/3/22



PATIENT

Perry Love

SPECIES

Canine

BREED

Canine

SEX

Neutered Male

AGE

8 Years

INTERPRETED BY

Heike Rudolf, DVM,
Dr. med. Vet.,
DipECVDI DVR

HOSPITAL NAME

Belvedere VC

REFERRING VET

Lawrence Eden BVSc

INVOICE

12728

DATE

2/3/22



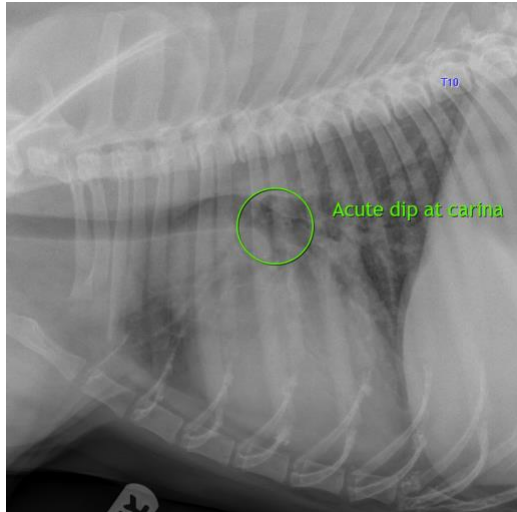

The information and recommendations provided are based on the images presented by the referring veterinarian/sonographer. No evaluation can be communicated regarding pathology that was not visible in the image/video clips provided.

Thank you for this referral. If the clinical or image interpretation does not parallel your findings or if I can be of any further assistance please contact me.

Heike Rudolf, DVM, Dr. med. vet., DipECVDI, DVR
dr.h.rudorf@gmail.com