



PATIENT PRESENTING CLINICAL SIGNS

Patient: Peanut Koop
History: Lethargic, not eating well for the last few days, ate some food this morning, no vomiting or diarrhea present. A few months ago, had some acute kidney issue at another clinic. Little bit aggressive, the owner stated she had never been aggressive at home, looks like being in a pain.

SPECIES: Abnormal PE/Chem/CBC/UA Results: WBC 6.36 (5.50-19.50); NEU 3.69 (3.12 - 12.58); RBC 10.03 (4.60-10.20); BUN 12.31 (5.36 - 11.42) high; TP 81 (60 - 80) high; ALB 39 (23- 35) high; GLU 9.0 (3.9 - 7.2) high; GGT 19 (0 - 10) high; TBIL 23 (0 - 9) HIGH; URINE: pH - 6.0; USG-1.026; No other urinary abnormalities.
Feline

BREED RADIOGRAPHIC STUDY OF THE ABDOMEN

DSH: The body condition score is 5/9 with smooth alternating layers of fat and soft tissue opacity.

Rib 13 on the left is incompletely calcified. Humeral growth plates are still partially open.

SEX

Spayed Female: The abdominal detail is good; diaphragm and abdominal wall are intact.

The liver is located within the costal arch and the caudo-ventral lobe is pointed.

AGE

2 Years

The spleen appears physiological.
 The stomach contains food boluses and air. Distribution and size of the small intestinal loops appear physiological. Colon and rectum contain a moderate amount of formed feces and gas.

INTERPRETED BY

Heike Rudolf, DVM,
 Dr. med. Vet.,
 DipECVDI DVR

Both renal shadows have a physiological size, shape and opacity. The bladder is located in the abdominal cavity and contains a small amount of homogeneous fluid opacity.

The sublumbar region appears physiological.

RADIOGRAPHIC DIAGNOSIS

- I can see nor abnormalities

HOSPITAL NAME

St. Catharine's AH

INTERPRETATION OF THE FINDINGS & FURTHER RECOMMENDATIONS

REFERRING VET

Dr. Dragan

Biochemical parameters of liver and kidneys are altered, thus abdominal ultrasound is recommended. Lymph nodes should be checked for lymphadenitis. In case anatomical changes be present, samples should be obtained. Thyroid function should be checked.

INVOICE

20452

DATE

1/6/23



PATIENT

Peanut Koop

SPECIES

Feline

BREED

DSH

SEX

Spayed Female

AGE

2 Years



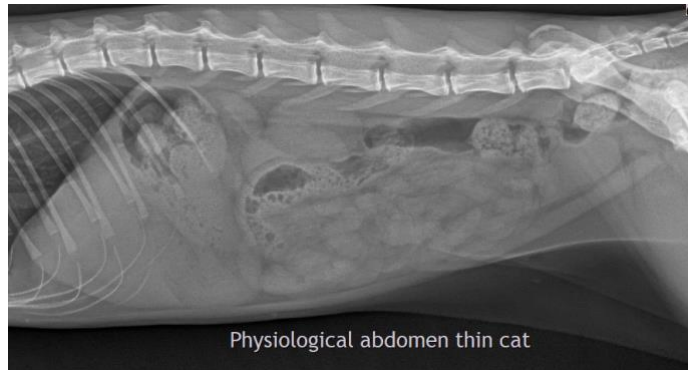

The information and recommendations provided are based on the images presented by the referring veterinarian/sonographer. No evaluation can be communicated regarding pathology that was not visible in the image/video clips provided.

Thank you for this referral. If the clinical or image interpretation does not parallel your findings or if I can be of any further assistance please contact me.

Heike Rudorf, DVM, Dr. med. vet., DipECVDI, DVR
dr.h.rudorf@gmail.com

INTERPRETED BY

Heike Rudorf, DVM,
Dr. med. Vet.,
DipECVDI DVR

HOSPITAL NAME

St. Catharine's AH

REFERRING VET

Dr. Dragan

INVOICE

20452

DATE

1/6/23