



PATIENT

Nosey Leies

PRESENTING CLINICAL SIGNS

Quick growing oral gingival mass that owner first saw December 2020. Chest radiographs taken to check for Mets.

SPECIES

Canine

RADIOGRAPH OF THORAX

RLR, LLR, VD

BREED

Springer Spaniel

RADIOGRAPHIC FINDINGS

The body condition score is 7/9 with smooth alternating layers of fat and soft tissue opacity.

A moderate amount of new bone formation is present in both elbow joints

SEX

FS

The lungs are in contact with the thoracic boundaries and the tips are pointed. On the VD view the lobar vessels are clearly visible to the tertiary branches. The bronchial tree is thin walled and tapers uniformly towards the periphery. The degree of pulmonary expansion is fair at best on the lateral views.

AGE

11

The cranial mediastinum is of physiological size and opacity.

The cardiac silhouette appears physiological on the VD view.

INTERPRETED BY

Heike Rudolf, DVM,
Dr. med. Vet.,
DipECVDDI DVR

RADIOGRAPHIC DIAGNOSIS

- Elbow OA

HOSPITAL NAME

POCONO PEAK
VETERINARY
CENTER

INTERPRETATION OF THE FINDINGS & FURTHER RECOMMENDATIONS

I can see no metastases. Lymph node enlargement and small pulmonary nodules can be imaged best with CT. This will also allow assessment of mandibular and retropharyngeal lymph nodes.

TECHNICAL COMMENTS

Rotated lateral views

REFERRING VET

Dr. Nicole Carney

INVOICE

49903

DATE

1-27-22



PATIENT

Nosey Leies

SPECIES

Canine

BREED

Springer Spaniel

SEX

FS

AGE

11

INTERPRETED BY

Heike Rudorf, DVM,
Dr. med. Vet.,
DipECVDDI DVR

HOSPITAL NAME

POCONO PEAK
VETERINARY
CENTER

REFERRING VET

Dr. Nicole Carney

INVOICE

49903

DATE

1-27-22



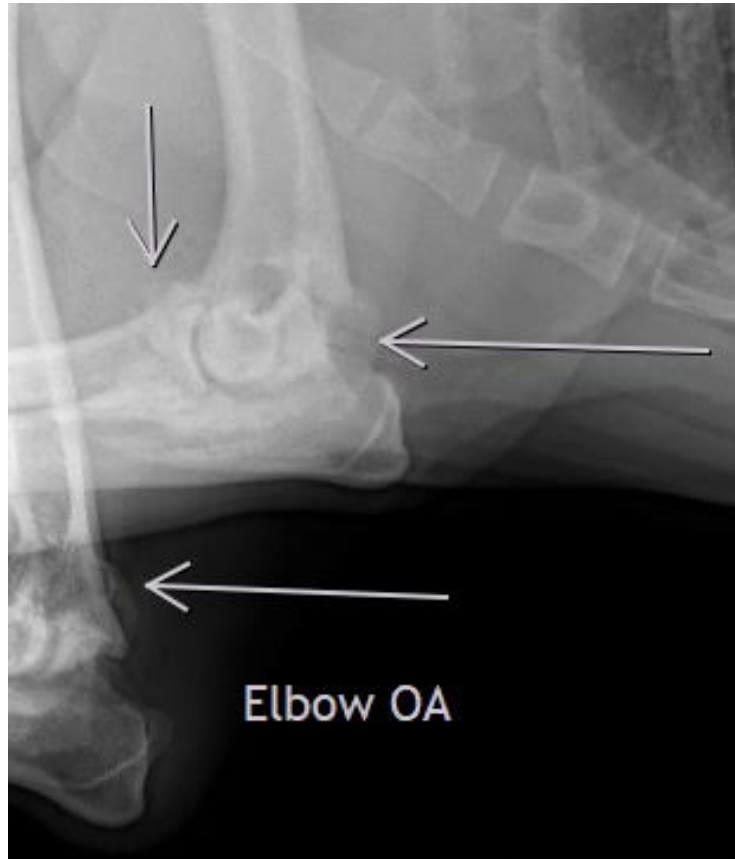

The information and recommendations provided are based on the images presented by the referring veterinarian/sonographer. No evaluation can be communicated regarding pathology that was not visible in the image/video clips provided.

Thank you for this referral. If the clinical or image interpretation does not parallel your findings or if I can be of any further assistance please contact me.

Heike Rudorf, DVM, Dr. med. vet., DipECVDDI, DVR
Dr.H.Rudorf@gmail.com