



PATIENT

Leo Romero

SPECIES

Feline

BREED

Bengal

SEX

Neutered Male

AGE

5 Years

WEIGHT

9.5 Pounds

INTERPRETED BY

Greg Kuhlman, DVM,
DACVIM (SAIM)

IMAGING PERFORMED BY

Dr. Lara Cabugawan

HOSPITAL NAME

Kew Gardens AH

REFERRING VET

Dr. Ghobrial

INVOICE

37401

DATE

6/6/26

PRESENTING CLINICAL SIGNS

History: Presented for anorexia and vomiting since Monday. Abnormal PE/Chem/CBC/UA Results: PE : fractious, gas sedated, fell hard mass like mid-abdominal (possible FB).

ULTRASONOGRAPHIC EXAMINATION OF THE ABDOMEN

Urinary System

The bladder is moderately distended with anechoic urine. No uroliths are seen. The bladder wall is normal in appearance and thickness. No masses are seen.

The visible kidneys appear normal, but the entire length of the kidneys was not seen, and therefore they are not able to be measured.

Adrenal Glands

The right adrenal gland presents normal shape and homogenous parenchyma. The phrenic vasculature is unremarkable. The cranial right adrenal gland measured 3.0 mm in width.

The left adrenal gland presents normal shape and homogenous parenchyma. The phrenic vasculature is unremarkable. The left adrenal gland measured 4.0 mm in width.

Spleen

The spleen is normal in size, shape, margination and echogenicity. No masses are seen.

Liver

The liver presents normal size and shape with smooth lobar margins. The parenchyma has normal echogenicity with normal echotexture. No focal lesions are seen. Intrahepatic bile ducts are normal. Normal vascular pattern.

Gallbladder is moderately distended with anechoic bile as well as mild suspended and gravity dependent echogenic debris. The wall is smooth without visible thickening. There is no evidence of cystic or CBD dilation. There is no evidence of effusion or inflammation.

Gastrointestinal

The stomach and intestines have normal wall layering and thickness. Colon contains normal contents with normal wall thickness.

Pancreas

The visible pancreas is normal in size with normal echogenic parenchyma and surrounded by normal peri-pancreatic mesentery.

Free Abdomen

There are no enlarged abdominal lymph nodes seen on this exam. No free abdominal fluid is seen.

ULTRASONOGRAPHIC FINDINGS



PATIENT

- Mild gallbladder debris – most likely an incidental finding
- Normal ultrasound otherwise

Leo Romero

SPECIES

Feline

BREED

Bengal

SEX

Neutered Male

AGE

5 Years

WEIGHT

9.5 Pounds

INTERPRETED BY

Greg Kuhlman, DVM,
DACVIM (SAIM)

IMAGING PERFORMED BY

Dr. Lara Cabugawan

HOSPITAL NAME

Kew Gardens AH

REFERRING VET

Dr. Ghobrial

INVOICE

37401

DATE

6/6/26

INTERPRETATION OF THE FINDINGS & FURTHER RECOMMENDATIONS

On the images provided, no mass in the mid abdomen was seen. There are no free fluid and no enlarged abdominal lymph nodes on this scan.

No cause of vomiting and anorexia was seen on this exam. It is possible it is due to the Clostridium infection found on fecal parasite screen. Consider treatment with metronidazole to determine if this improved patient's clinical signs. If not, recommend GI panel to screen for occult GI or pancreatic disease.



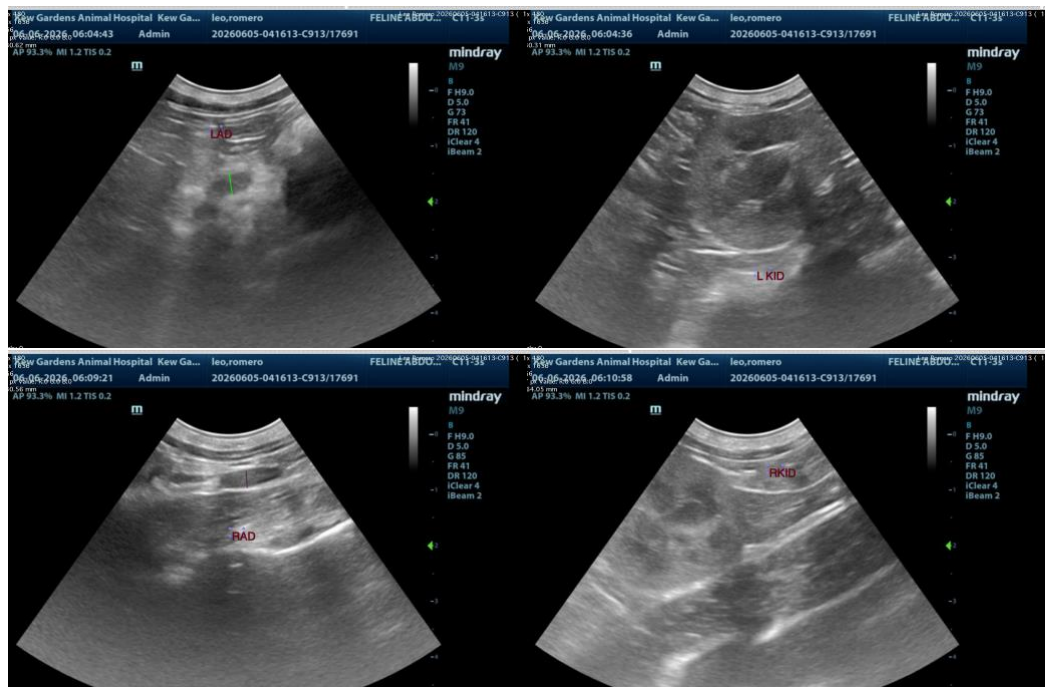

The information and recommendations provided are based on the images presented by the referring veterinarian/sonographer. No evaluation can be communicated regarding pathology that was not visible in the image/video clips provided.

Thank you for this referral. If the clinical or image interpretation does not parallel your findings or if I can be of any further assistance please contact me.

Greg Kuhlman, DVM, DACVIM (SAIM)

Veterinary Internal Medicine Specialist
info@SonoPath.com