



<b>PATIENT</b>	<b>PRESENTING CLINICAL SIGNS</b>
Fronzie Mohr	Vomiting. r/o delayed gastric emptying, foreign body, pancreatitis
<b>SPECIES</b>	<b>ULTRASONOGRAPHIC EXAMINATION OF THE ABDOMEN</b>
Canine	<b>Urinary System</b>
<b>BREED</b>	The bladder is moderately distended with minimal urine. No uroliths are seen. The bladder wall is normal in appearance and thickness. No masses are seen.
Mixed	The left kidney presents normal size with normal shape and architecture. Normal corticomedullary distinction. Non-obstructive linear multifocal hyperechoic diverticular foci with acoustic shadowing are noted. The left kidney measured 4.5 cm in length.
<b>SEX</b>	
Neutered Male	The right kidney was not fully observed. The visible right kidney appears normal and appears to be normal in size.
<b>AGE</b>	<b>Adrenal Glands</b>
10	
<b>WEIGHT</b>	The left adrenal gland presents normal shape and homogenous parenchyma. The phrenic vasculature is unremarkable. The cranial pole measures 4.8 mm and the caudal pole measures 3.9 mm.
24	The right adrenal gland presents normal shape and homogenous parenchyma. The phrenic vasculature is unremarkable. The cranial pole measures 4.9 mm and the caudal pole measures 5.0 mm.
<b>INTERPRETED BY</b>	<b>Spleen</b>
Greg Kuhlman, DVM, DACVIM (SAIM)	The spleen is normal in size, shape, margination and echogenicity. No masses are seen.
<b>IMAGING PERFORMED BY</b>	<b>Liver</b>
Melissa Pascucci	The liver presents normal size and shape with smooth lobar margins. The parenchyma has normal echogenicity with normal echotexture. No focal lesions are seen. Intrahepatic bile ducts are normal. Normal vascular pattern.
<b>HOSPITAL NAME</b>	<b>Gastrointestinal</b>
American Animal Hospital	Gallbladder is moderately distended with anechoic bile as well as suspended and gravity dependent echogenic debris. The wall is smooth without visible thickening. There is no evidence of cystic or CBD dilation. There is no evidence of effusion or inflammation.
<b>REFERRING VET</b>	
Dr. Michele Arculli	<b>Intestines</b>
<b>INVOICE</b>	The intestines have normal wall layering and thickness. Colon contains normal contents with normal wall thickness.
16429	<b>Stomach</b>
<b>DATE</b>	Stomach is moderately distended with hypoechoic fluid. Within the lumen, there is a hyperechoic shadowing object present within the gastric lumen suspected to be gastric foreign material.
06/06/26	<b>Pancreas</b>
	The visible left and right pancreas is normal in size with normal echogenic parenchyma and surrounded by normal peri-pancreatic mesentery.



## PATIENT

Fronzie Mohr

## SPECIES

Canine

## BREED

Mixed

## SEX

Neutered Male

## AGE

10

## WEIGHT

24

## INTERPRETED BY

Greg Kuhlman, DVM,  
DACVIM (SAIM)

## IMAGING PERFORMED BY

Melissa Pascucci

## HOSPITAL NAME

American Animal  
Hospital

## REFERRING VET

Dr. Michele Arculli

## INVOICE

16429

## DATE

06/06/26

## Free Abdomen

There are no enlarged abdominal lymph nodes seen on this exam. No free abdominal fluid is seen.

## ULTRASONOGRAPHIC FINDINGS

- Left renal mineralizations.
- Gastric foreign material.

## INTERPRETATION OF THE FINDINGS & FURTHER RECOMMENDATIONS

Consider fasting patient for additional 12 hours with re-imaging. If this hyperechoic shadowing lesion is still present, then recommend either exploratory laparotomy for possible gastrotomy or endoscopic evaluation of stomach.





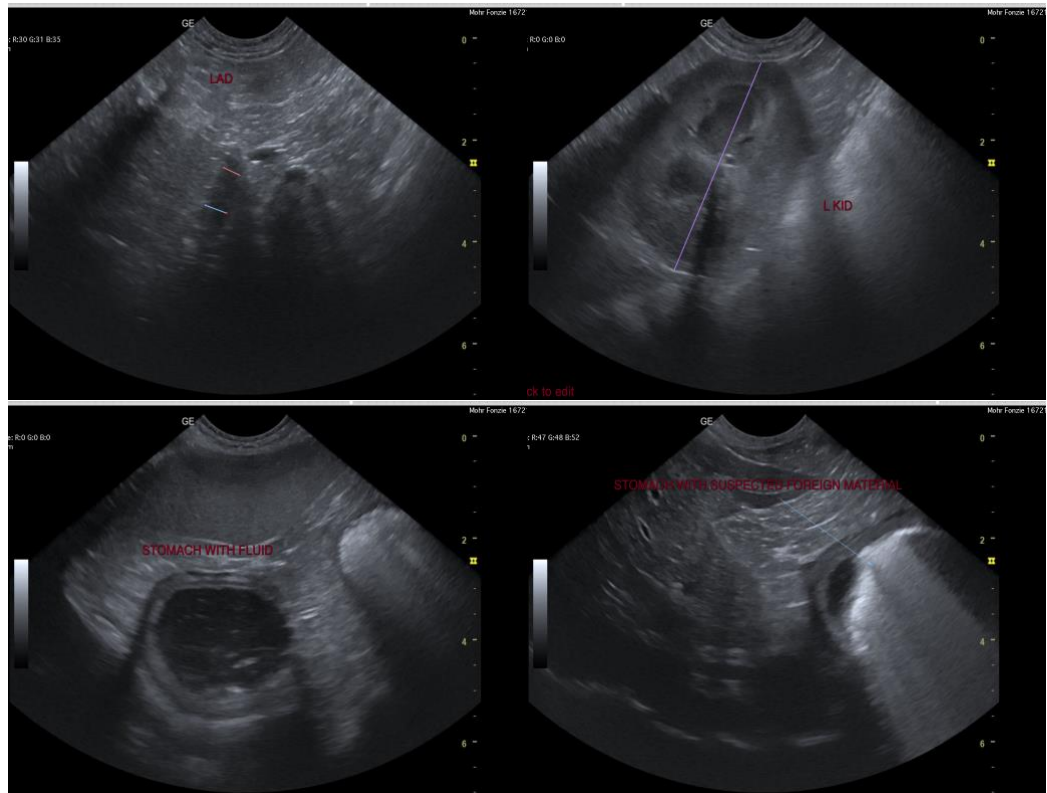

## PATIENT

Fronzie Mohr

## SPECIES

Canine

## BREED

Mixed

## SEX

Neutered Male

## AGE

10

## WEIGHT

24

## INTERPRETED BY

Greg Kuhlman, DVM,  
DACVIM (SAIM)

## IMAGING PERFORMED BY

Melissa Pascucci

## HOSPITAL NAME

American Animal  
Hospital

## REFERRING VET

Dr. Michele Arculli

## INVOICE

16429

## DATE

06/06/26



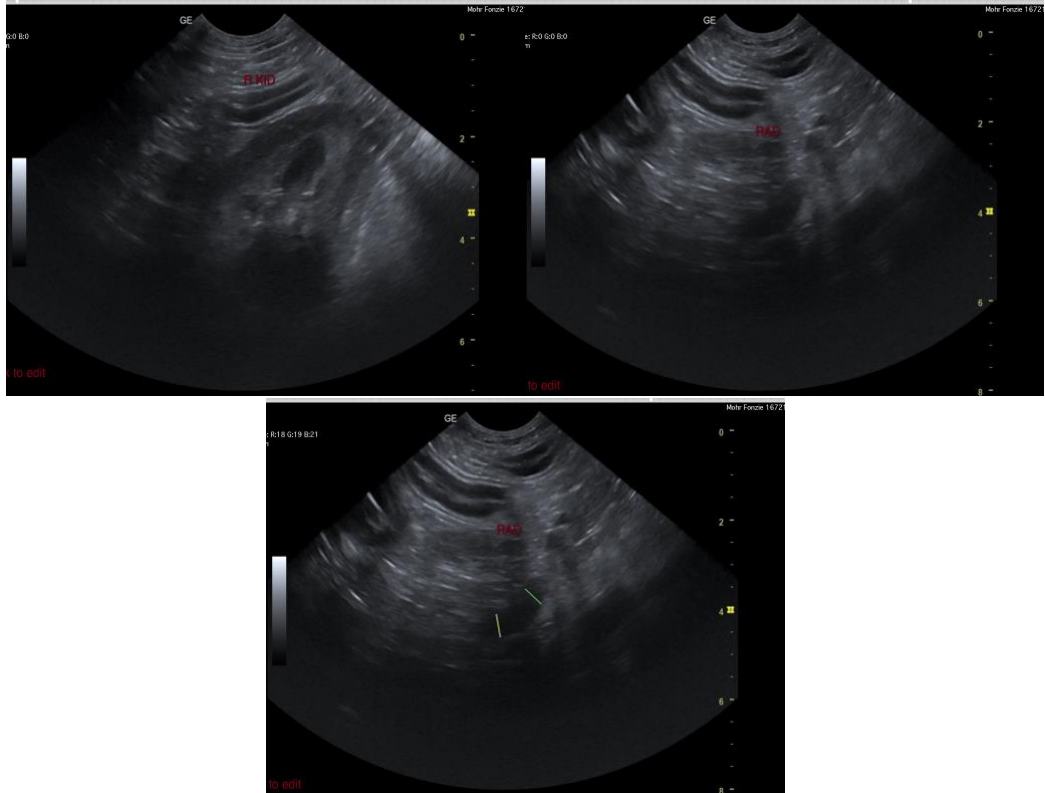

The information and recommendations provided are based on the images presented by the referring veterinarian/sonographer. No evaluation can be communicated regarding pathology that was not visible in the image/video clips provided.

Thank you for this referral. If the clinical or image interpretation does not parallel your findings or if I can be of any further assistance, please contact me.

**Greg Kuhlman, DVM, DACVIM (SAIM)**  
Veterinary Internal Medicine Specialist  
[info@SonoPath.com](mailto:info@SonoPath.com)