



PATIENT

Archi Fitzgerald

SPECIES

Feline

BREED

DLH

SEX

Neutered Male

AGE

15 Years 7 Months

WEIGHT

12 lbs

INTERPRETED BY

Greg Kuhlman, DVM,
DACVIM (SAIM)

IMAGING PERFORMED BY

Dr. Lexi Naylor

HOSPITAL NAME

Malletts Bay
Veterinary Hospital

REFERRING VET

Dr. Lexi Naylor

INVOICE

75676

DATE

6/4/26

PRESENTING CLINICAL SIGNS

Hx MCTs, Os want full screening before sx removal of masses.
Abnormal PE/Chem/CBC/UA Results: Recent BW showed early CKD, UA results pending

ULTRASONOGRAPHIC EXAMINATION OF THE ABDOMEN

Urinary System

The bladder is moderately distended with anechoic urine. No uroliths are seen. The bladder wall is normal in appearance and thickness. No masses are seen.

The right kidney presents normal size (3.5 cm) with normal shape and architecture. There is moderate loss of corticomedullary distinction. No pyelectasia, ureteral dilation or nephrolithiasis.

The left kidney presents normal size (3.5 cm) with normal shape and architecture. There is moderate loss of corticomedullary distinction. Very mild pelvic dilation noted at 1.3 mm in width. No ureteral dilation or nephrolithiasis.

Adrenal Glands

The right adrenal gland is not clearly seen.

The left adrenal gland presents normal shape and homogenous parenchyma. The phrenic vasculature is unremarkable. The left adrenal gland measures 2.9 mm in width.

Spleen

The visible spleen appears normal.

Liver

Liver is subjectively enlarged with mildly irregular margins. Parenchyma is heterogenous characterized by multiple poorly defined hypoechoic nodules within otherwise hyperechoic liver parenchyma. Visible vasculature and biliary tree appear normal without distension or congestion

Gallbladder is moderately distended with anechoic bile as well as suspended and gravity dependent echogenic debris. The wall is smooth without visible thickening. There is no evidence of cystic or CBD dilation. There is no evidence of effusion or inflammation.

Gastrointestinal

The stomach and intestines have normal wall layering and thickness. Colon contains normal contents with normal wall thickness.

Pancreas

The visible pancreas is normal in size with normal echogenic parenchyma and surrounded by normal peri-pancreatic mesentery.

Free Abdomen

There are no enlarged abdominal lymph nodes seen on this exam. No free abdominal fluid is seen.



PATIENT

Archi Fitzgerald

SPECIES

Feline

BREED

DLH

SEX

Neutered Male

AGE

15 Years 7 Months

WEIGHT

12 lbs

INTERPRETED BY

Greg Kuhlman, DVM,
DACVIM (SAIM)

IMAGING PERFORMED BY

Dr. Lexi Naylor

HOSPITAL NAME

Malletts Bay
Veterinary Hospital

REFERRING VET

Dr. Lexi Naylor

ULTRASONOGRAPHIC FINDINGS

- Very mild left renal pelvic dilation.
- Heterogeneous liver.
- Gallbladder debris.

INTERPRETATION OF THE FINDINGS & FURTHER RECOMMENDATIONS

Given the appearance of both kidneys and the reported recent lab work, recommend full staging, monitoring and managing the patient for chronic kidney disease per IRIS guidelines.

The mild left kidney pelvic dilation is suspected to be due to PU/PD. Recommend discussing patient's water intake habits with owners. If PU/PD is not suspected, then recommend urine culture to rule out pyelonephritis as cause of the mild pelvic dilation of the left kidney.

Recommend fine needle aspirate of the liver with submission for cytology to rule out infiltrative mast cell disease prior to any surgery to remove patient's mast cell tumor.



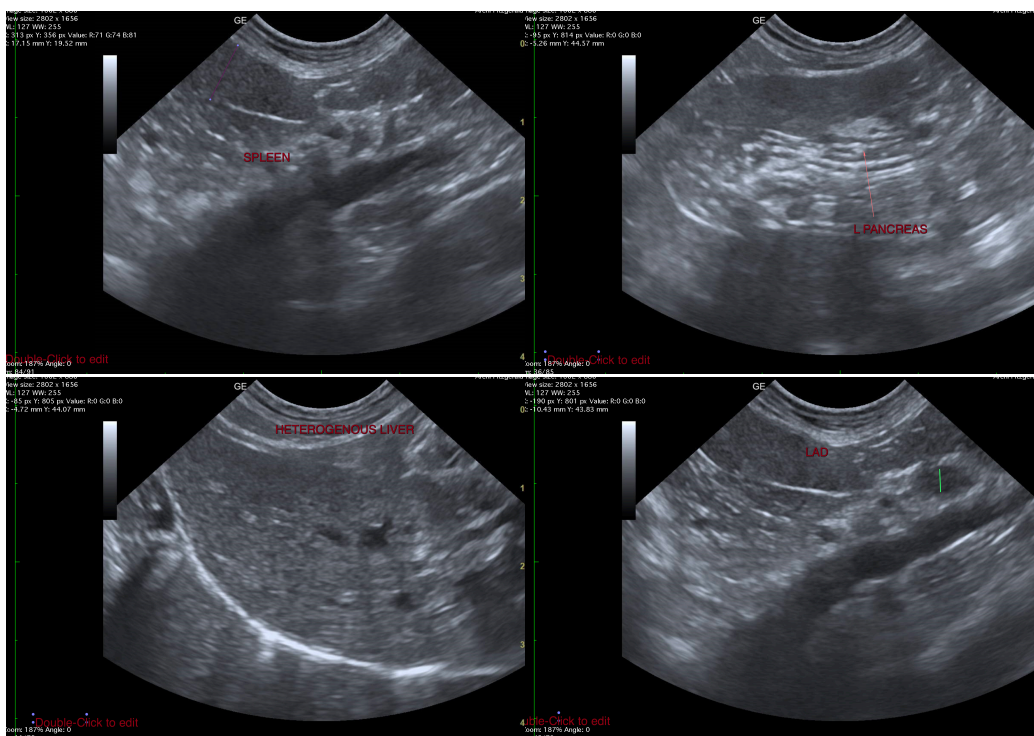

INVOICE

75676

DATE

6/4/26



PATIENT

Archi Fitzgerald

SPECIES

Feline

BREED

DLH

SEX

Neutered Male

AGE

15 Years 7 Months

WEIGHT

12 lbs

INTERPRETED BY

Greg Kuhlman, DVM,
DACVIM (SAIM)

IMAGING PERFORMED BY

Dr. Lexi Naylor

HOSPITAL NAME

Malletts Bay
Veterinary Hospital

REFERRING VET

Dr. Lexi Naylor

INVOICE

75676

DATE

6/4/26



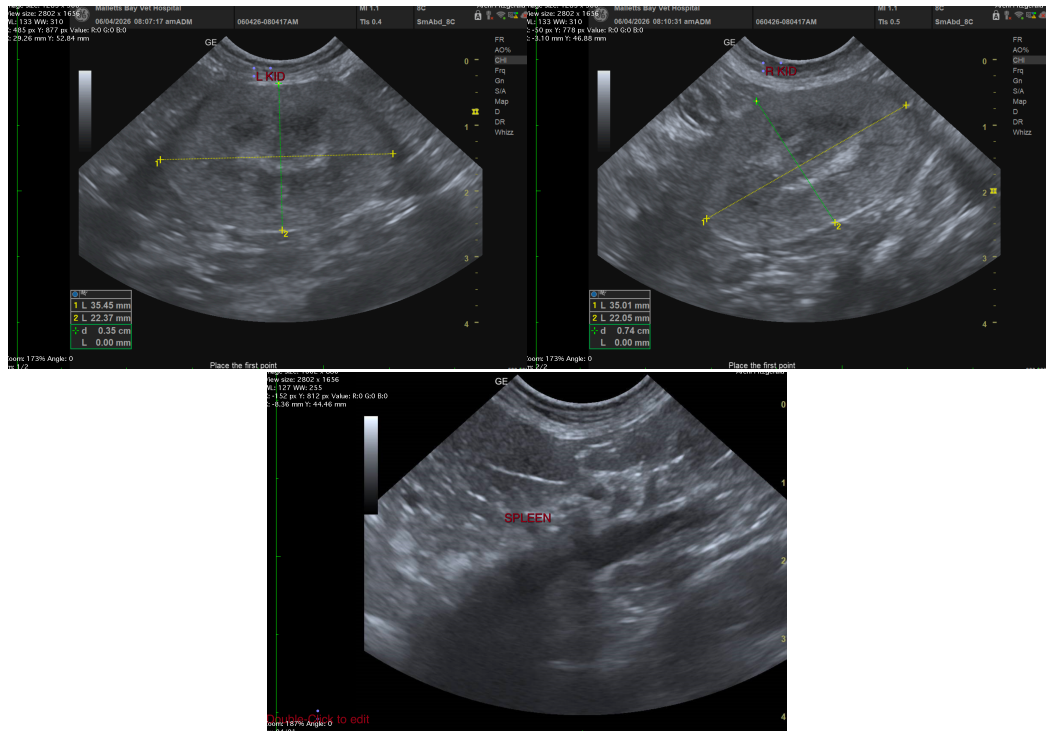

The information and recommendations provided are based on the images presented by the referring veterinarian/sonographer. No evaluation can be communicated regarding pathology that was not visible in the image/video clips provided.

Thank you for this referral. If the clinical or image interpretation does not parallel your findings or if I can be of any further assistance please contact me.

Greg Kuhlman, DVM, DACVIM (SAIM)

Veterinary Internal Medicine Specialist

info@SonoPath.com