

PATIENT

Cameo Hodge

SPECIES

Feline

BREED

DSH

SEX

Spayed Female

AGE

14 Years 11 Months

WEIGHT

7.4 lbs

INTERPRETED BY

Greg Kuhlman, DVM,
DACVIM (SAIM)

IMAGING PERFORMED BY

Kathleen Byrnes

HOSPITAL NAME

Animal Clinic of
Madison-Mayodan

REFERRING VET

Dr. McKinlay

INVOICE

74077

DATE

3/31/26

PRESENTING CLINICAL SIGNS

P presented for US due to low albumin, UPC 0.2, Elevated SDMA, Crea 2.1, Weight loss

ULTRASONOGRAPHIC EXAMINATION OF THE ABDOMEN

Urinary System

The bladder is moderately distended with anechoic urine. No uroliths are seen. The bladder wall is normal in appearance and thickness. No masses are seen.

The right kidney presents normal size (3.8 cm). Within the caudal pole, a 1.6 cm x 1.5 cm hypoechoic mass lesion is present.

The left kidney presents normal size (3.1 cm) with normal shape and architecture. Normal corticomedullary distinction. Mild pelvic dilation noted at 2.7 mm. No ureteral dilation or nephrolithiasis.

Adrenal Glands

The right adrenal gland presents normal shape and homogenous parenchyma. The phrenic vasculature is unremarkable. The right adrenal gland measures 3.6 mm in width.

The left adrenal gland presents normal shape and homogenous parenchyma. The phrenic vasculature is unremarkable. The left adrenal gland measures 2.4 mm in width.

Spleen

The spleen is normal in size, shape, margination and echogenicity. No masses are seen.

Liver

Within the right caudal aspect of the liver there is a 2.1 cm in diameter hypoechoic cyst. No mass lesion associated.

The gallbladder presents normal size with anechoic contents. Normal gallbladder wall. No evidence of bile duct distention or obstruction.

Gastrointestinal

The stomach and intestines have normal wall layering and thickness. At the ileocecal junction there is a hypoechoic mass lesion that measures 2.7 cm x 1.3 cm in size. The GI tract does not appear obstructed due to this mass lesion. Colon contains normal contents with normal wall thickness.

Pancreas

The visible pancreas is normal in size with normal echogenic parenchyma and surrounded by normal peri-pancreatic mesentery.

Free Abdomen

There are no enlarged abdominal lymph nodes seen on this exam. No free abdominal fluid is seen.



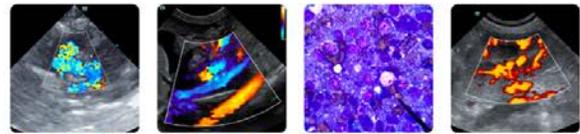

PATIENT

Cameo Hodge

SPECIES

Feline

BREED

DSH

SEX

Spayed Female

AGE

14 Years 11 Months

WEIGHT

7.4 lbs

INTERPRETED BY

Greg Kuhlman, DVM,
 DACVIM (SAIM)

IMAGING PERFORMED BY

Kathleen Byrnes

HOSPITAL NAME

Animal Clinic of
 Madison-Mayodan

REFERRING VET

Dr. McKinlay

INVOICE

74077

DATE

3/31/26

ULTRASONOGRAPHIC FINDINGS

- Left kidney mild pelvic dilation – Normal variation versus possible pyelonephritis.
- Hypoechoic mass lesion caudal pole right kidney – Possible renal carcinoma, less likely hemangiosarcoma.
- Suspect possible cecal mass - Differentials include leiomyosarcoma versus gastrointestinal stromal tumor.
- Liver cyst – Most likely a benign lesion such as a biliary adenoma.

INTERPRETATION OF THE FINDINGS & FURTHER RECOMMENDATIONS

If not already done, recommend submitting urine culture to rule out pyelonephritis.

Recommend fine needle aspirate of the right kidney mass to determine etiology.

Recommend fine needle aspirate of the possible cecal mass with submission for cytology to help determine etiology of the mass lesion and formulate an appropriate treatment plan.

Consider aspiration of the hepatic cystic fluid, submitting for fluid analysis and cytology to help determine etiology. If etiology cannot be determined on cytology, then periodic rechecking via ultrasound to determine if changes are occurring would be recommended.





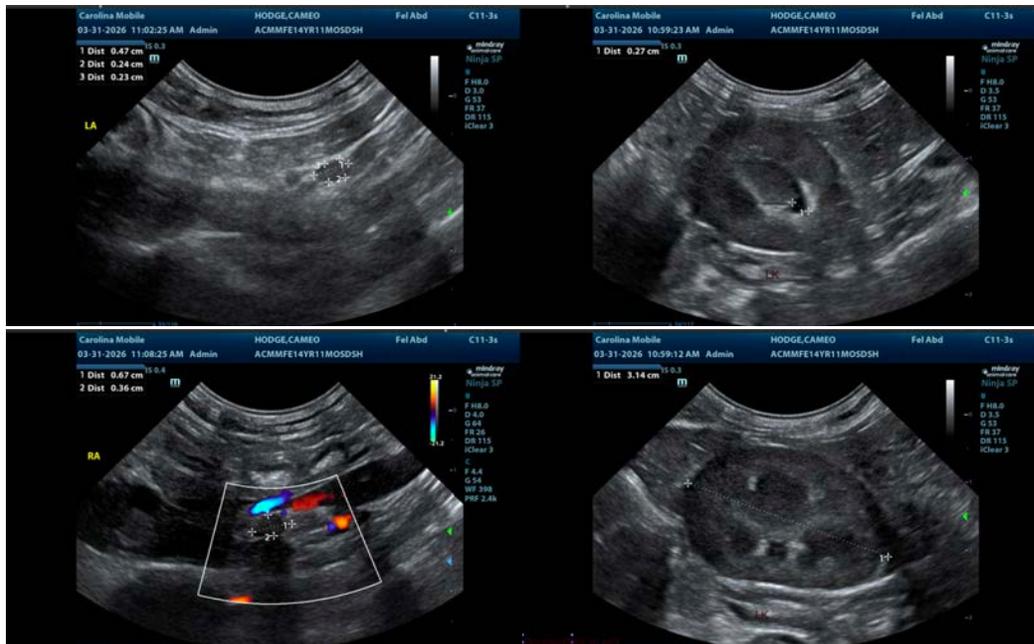

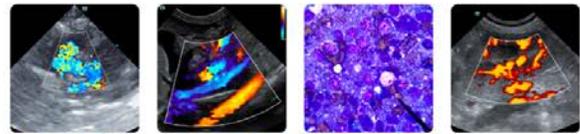

PATIENT

Cameo Hodge

SPECIES

Feline

BREED

DSH

SEX

Spayed Female

AGE

14 Years 11 Months

WEIGHT

7.4 lbs

INTERPRETED BY

Greg Kuhlman, DVM,
 DACVIM (SAIM)

IMAGING PERFORMED BY

Kathleen Byrnes

HOSPITAL NAME

Animal Clinic of
 Madison-Mayodan

REFERRING VET

Dr. McKinlay

INVOICE

74077

DATE

3/31/26



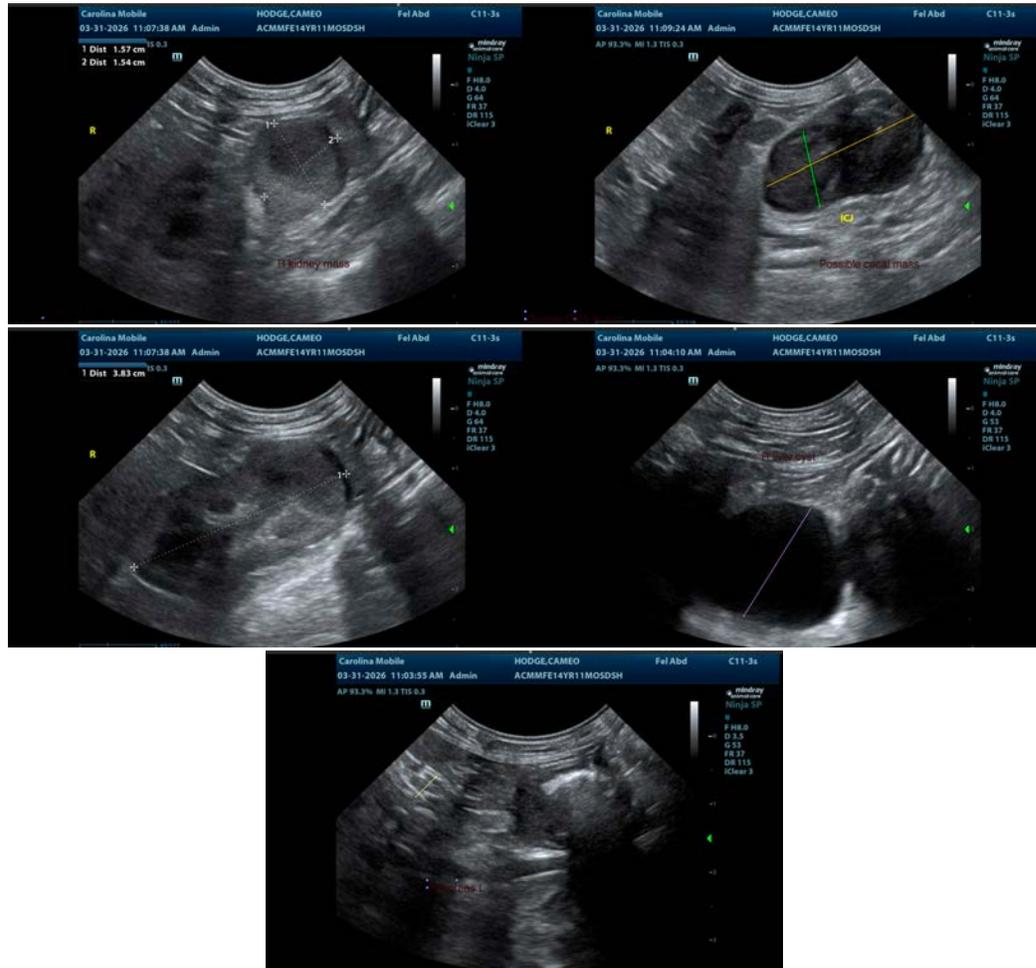

The information and recommendations provided are based on the images presented by the referring veterinarian/sonographer. No evaluation can be communicated regarding pathology that was not visible in the image/video clips provided.

Thank you for this referral. If the clinical or image interpretation does not parallel your findings or if I can be of any further assistance please contact me.

Greg Kuhlman, DVM, DACVIM (SAIM)

Veterinary Internal Medicine Specialist
info@SonoPath.com