



PATIENT

Peanut Griffin

SPECIES

Canine

BREED

Mini Goldendoodle

SEX

Spayed Female

AGE

10 Years

WEIGHT

30 lbs

INTERPRETED BY

Greg Kuhlman, DVM,
DACVIM (SAIM)

IMAGING PERFORMED BY

Julia Bakker, DVM

HOSPITAL NAME

Orange Blossom
Veterinary Imaging

REFERRING VET

Kristie Johns, DVM

INVOICE

73341

DATE

3/3/26

PRESENTING CLINICAL SIGNS

Progressive anorexia and weakness. Radiographs suspicious of cranial abdominal mass effect

Abnormal PE/Chem/CBC/UA Results: Anemia, thrombocytopenia

ULTRASONOGRAPHIC EXAMINATION OF THE ABDOMEN

Urinary System

The bladder is moderately distended with anechoic urine. There is a mild amount of suspended echogenic debris within the urine. No uroliths are seen. The bladder wall is normal in appearance and thickness. No masses are seen.

The right kidney presents normal size (4.8 cm) with normal shape and architecture. Normal corticomedullary distinction. No pyelectasia, ureteral dilation or nephrolithiasis.

The left kidney presents normal size (6.01 cm) with normal shape and architecture. Normal corticomedullary distinction. No pyelectasia, ureteral dilation or nephrolithiasis.

Adrenal Glands

The right adrenal gland presents normal shape and homogenous parenchyma. The phrenic vasculature is unremarkable. Cranial pole measures 5.0 mm. Caudal pole measures 4.4 mm.

The left adrenal gland presents normal shape and homogenous parenchyma. The phrenic vasculature is unremarkable. Caudal pole measures 3.5 mm. Cranial pole measures 4.5 mm.

Spleen

The spleen is normal in size, shape, margination and echogenicity. No masses are seen. Normal blood flow.

Liver

The liver presents multifocal irregularly shaped lesions of various echotextures throughout. Some of the lesions are hypoechoic, some are more hyperechoic. Several of these lesions appear cystic. Two lesions measured 1.5 cm x 2.7 cm and 2.0 cm x 1.8 cm. There are several dozens of these lesions.

The gallbladder presents normal size with anechoic contents. Normal gallbladder wall. No evidence of bile duct distention or obstruction.

Gastrointestinal

The stomach and intestines have normal wall layering and thickness. Colon contains normal contents with normal wall thickness.

Pancreas

In the caudal aspect of the left limb of the pancreas there is a hypoechoic, heterogeneous mass lesion present that measures 5.0 cm x 3.0 cm with mild surrounding hyperechoic fat.

Free Abdomen

There are no enlarged abdominal lymph nodes seen on this exam. No free abdominal fluid is seen.



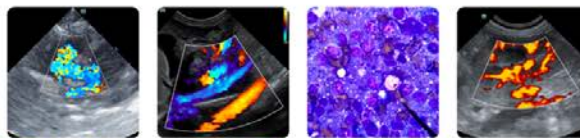

PATIENT

Peanut Griffin

SPECIES

Canine

BREED

Mini Goldendoodle

SEX

Spayed Female

AGE

10 Years

WEIGHT

30 lbs

INTERPRETED BY

Greg Kuhlman, DVM,
DACVIM (SAIM)

IMAGING PERFORMED BY

Julia Bakker, DVM

HOSPITAL NAME

Orange Blossom
Veterinary Imaging

REFERRING VET

Kristie Johns, DVM

INVOICE

73341

DATE

3/3/26

ULTRASONOGRAPHIC FINDINGS

- Pancreatic mass lesion – Most likely pancreatic neoplasia. Pancreatic abscess is possible but seems unlikely given the appearance of the pancreatic lesion.
- Hypo- and hyperechoic hepatic lesions – Highly suggestive of metastatic neoplasia, given the presence of the mass lesion in the left limb of the pancreas.

INTERPRETATION OF THE FINDINGS & FURTHER RECOMMENDATIONS

Recommend urinalysis and urine culture if not already performed.

Recommend fine needle aspirate of the pancreatic mass lesion for cytology.

Recommend aspiration of one or several of the lesions within the liver for cytology.

Recommend 3-view chest radiographs to evaluate for the possibility of metastatic pulmonary disease.

Patient's prognosis appears guarded to poor at this time pending results of pancreatic and hepatic cytology.





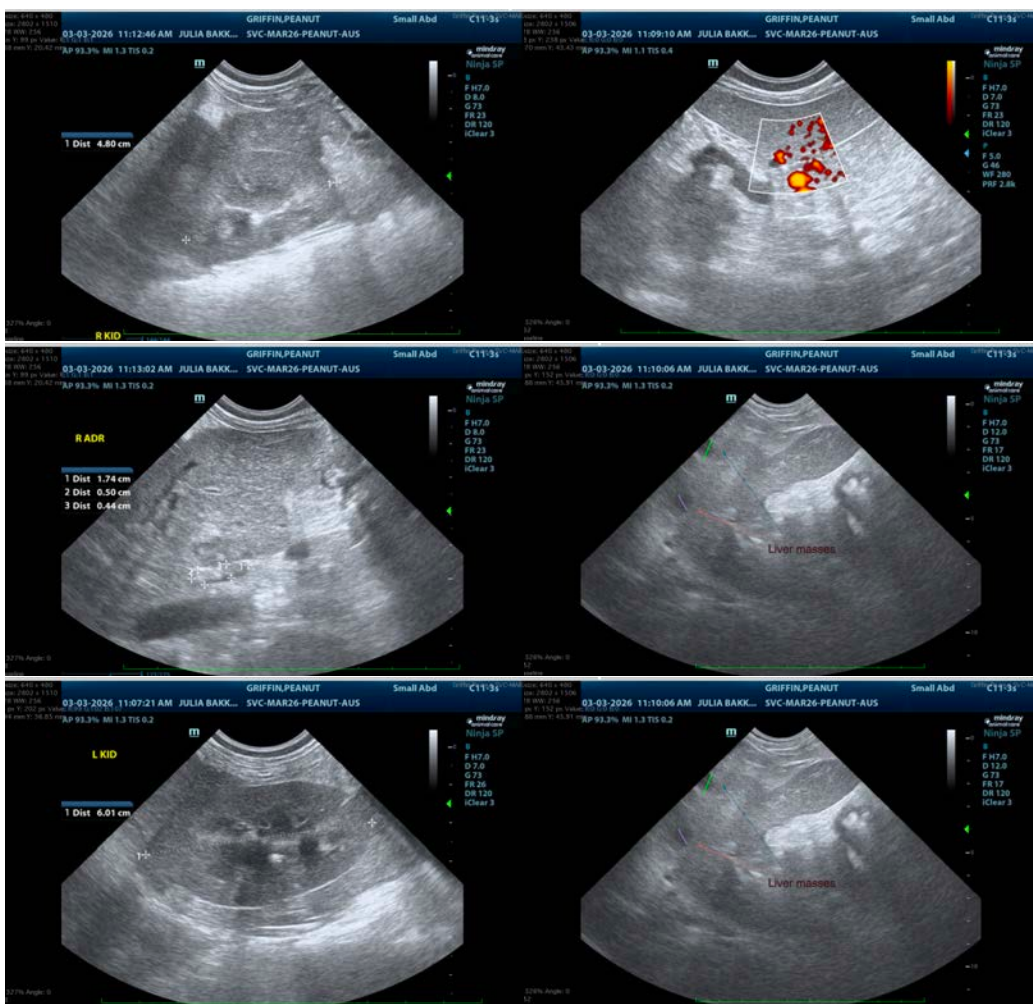

PATIENT

Peanut Griffin

SPECIES

Canine

BREED

Mini Goldendoodle

SEX

Spayed Female

AGE

10 Years

WEIGHT

30 lbs

INTERPRETED BY

Greg Kuhlman, DVM,
DACVIM (SAIM)

IMAGING PERFORMED BY

Julia Bakker, DVM

HOSPITAL NAME

Orange Blossom
Veterinary Imaging

REFERRING VET

Kristie Johns, DVM

INVOICE

73341

DATE

3/3/26



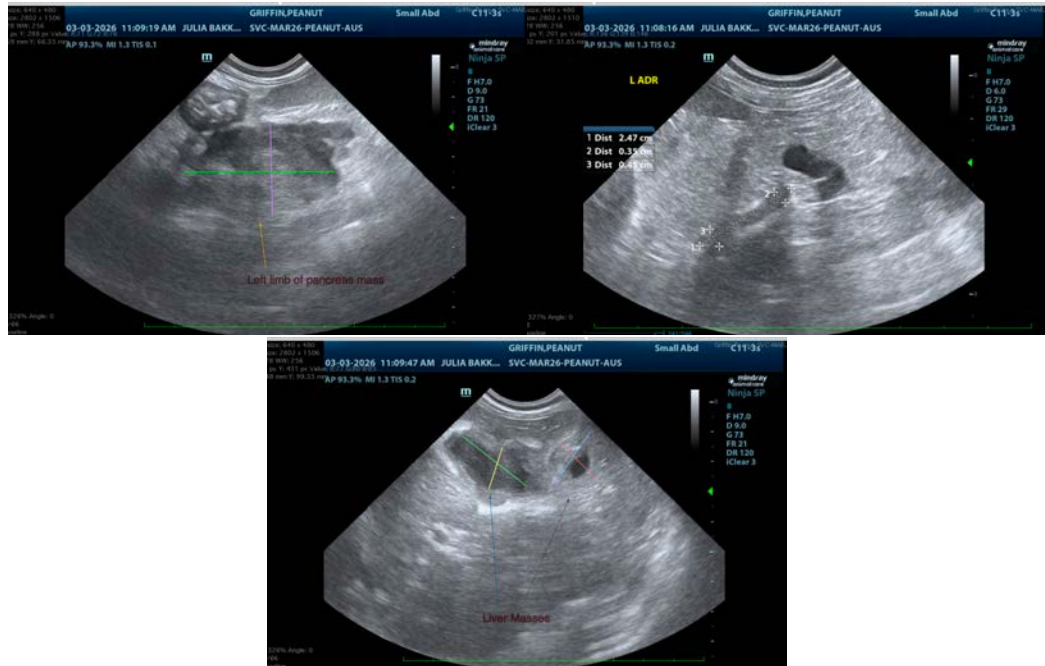

The information and recommendations provided are based on the images presented by the referring veterinarian/sonographer. No evaluation can be communicated regarding pathology that was not visible in the image/video clips provided.

Thank you for this referral. If the clinical or image interpretation does not parallel your findings or if I can be of any further assistance please contact me.

Greg Kuhlman, DVM, DACVIM (SAIM)

Veterinary Internal Medicine Specialist
info@SonoPath.com