



PATIENT

Grandma Banister

SPECIES

Feline

BREED

DSH

SEX

Spayed Female

AGE

9 Years

WEIGHT

9.95 lbs

INTERPRETED BY

Greg Kuhlman, DVM,
DACVIM (SAIM)

IMAGING PERFORMED BY

Sara Hansen

HOSPITAL NAME

Willakenzie Animal
Clinic

REFERRING VET

Dr. Poquette

INVOICE

73992

DATE

3/25/26

PRESENTING CLINICAL SIGNS

No vomiting until started with blood on 3/3, cerenia/maropitant reduced vomit from 8-10 times a day to 2-3 times a day, this has continued but there is no blood in vomit. eats then vomits. Patient has gone 48 hours without vomiting but as of yesterday has stopped eating.

Current Medications: Maropitant 16mg PRN

ULTRASONOGRAPHIC EXAMINATION OF THE ABDOMEN

Urinary System

Urinary bladder is only mildly distended (empty). Visible contents are anechoic. Urinary bladder wall is unable to be fully assessed for pathology without further distension. No visible masses or definitive cystoliths are observed. The trigone and visible pelvic urethra are normal thickness with a smooth mucosal surface. In the face of urinary signs and/or suspected urinary bladder pathology, reassessment after complete filling is recommended.

The right kidney presents normal size (3.82 cm) with normal shape and architecture. Loss of corticomedullary distinction present. An infarct was noted at the cranial pole. No pyelectasia, ureteral dilation or nephrolithiasis.

The left kidney presents normal size (3.4 cm) with irregular shape. It is diffusely hypoechoic with loss of corticomedullary distinction. No pyelectasia, ureteral dilation or nephrolithiasis.

Adrenal Glands

The right adrenal gland presents normal shape and homogenous parenchyma. The phrenic vasculature is unremarkable. The right adrenal gland measures 3.5 mm in width.

The left adrenal gland presents normal shape and homogenous parenchyma. The phrenic vasculature is unremarkable. The left adrenal gland measures 3.9 mm in width.

Spleen

The spleen is normal in size, shape, margination and echogenicity. No masses are seen. Normal blood flow.

Liver

The liver presents normal size and shape with smooth lobar margins. The parenchyma has normal echogenicity with normal echotexture. No focal lesions are seen. Intrahepatic bile ducts are normal. Normal vascular pattern.

Gallbladder is moderately distended with anechoic bile as well as suspended and gravity dependent echogenic debris. The wall is smooth without visible thickening. There is no evidence of cystic or CBD dilation. There is no evidence of effusion or inflammation.

Gastrointestinal

The stomach is small/not distended, with normal wall layering and thickness. There is a segment of jejunum caudal to the stomach that has lost normal layering. This focal segment of jejunal wall is hypoechoic, and within this segment there is a hard shadowing object in the lumen. The remainder of the jejunum appears normal. Colon contains normal contents with normal wall thickness.



PATIENT

Grandma Banister

SPECIES

Feline

BREED

DSH

SEX

Spayed Female

AGE

9 Years

WEIGHT

9.95 lbs

INTERPRETED BY

Greg Kuhlman, DVM,
DACVIM (SAIM)

IMAGING PERFORMED BY

Sara Hansen

HOSPITAL NAME

Willakenzie Animal
Clinic

REFERRING VET

Dr. Poquette

INVOICE

73992

DATE

3/25/26

Pancreas

The visible pancreas is normal in size with normal echogenic parenchyma and surrounded by normal peri-pancreatic mesentery.

Free Abdomen

There are no enlarged abdominal lymph nodes seen on this exam. No free abdominal fluid is seen.

ULTRASONOGRAPHIC FINDINGS

- Bilateral chronic kidney disease.
- Focal segment of jejunum with loss of layering and hard shadowing object within the lumen – Concerning for partially obstructing foreign object.

INTERPRETATION OF THE FINDINGS & FURTHER RECOMMENDATIONS

There is concern for a possible partially obstructing GI foreign body as the cause of the patient’s vomiting. Given the chronicity of this problem, recommend abdominal exploratory to evaluate further for an obstructing lesion. If exploratory surgery is performed, also recommend obtaining GI biopsies for histopathology and submit these samples if clinically warranted.

Recommend full staging, monitoring and managing of the patient’s renal disease per IRIS guidelines.





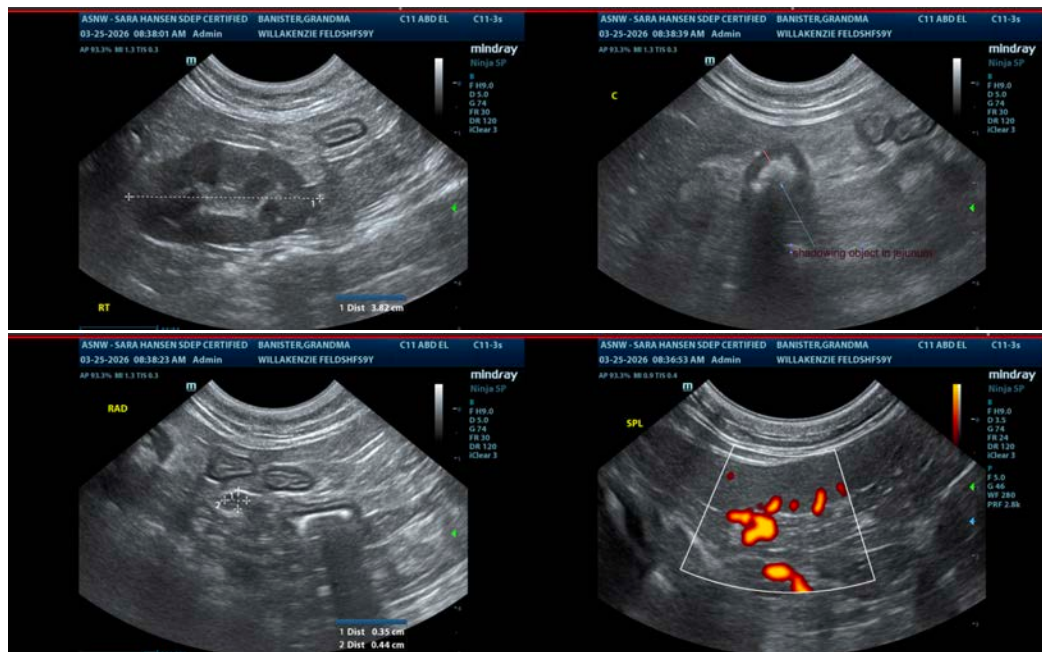

PATIENT

Grandma Banister

SPECIES

Feline

BREED

DSH

SEX

Spayed Female

AGE

9 Years

WEIGHT

9.95 lbs

INTERPRETED BY

Greg Kuhlman, DVM,
DACVIM (SAIM)

IMAGING PERFORMED BY

Sara Hansen

HOSPITAL NAME

Willakenzie Animal
Clinic

REFERRING VET

Dr. Poquette

INVOICE

73992

DATE

3/25/26



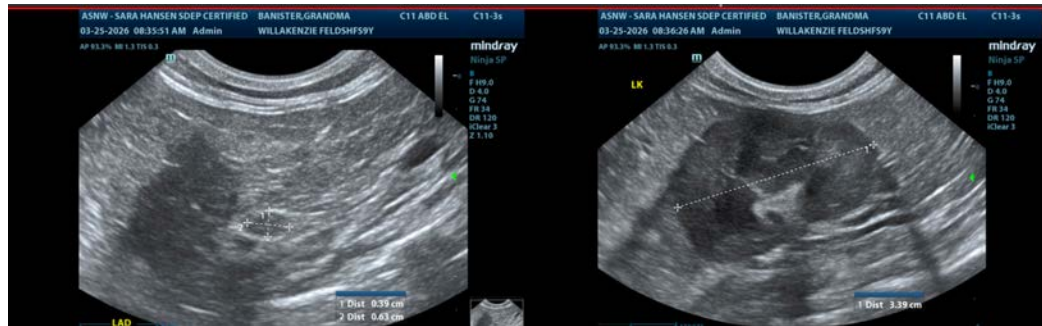

The information and recommendations provided are based on the images presented by the referring veterinarian/sonographer. No evaluation can be communicated regarding pathology that was not visible in the image/video clips provided.

Thank you for this referral. If the clinical or image interpretation does not parallel your findings or if I can be of any further assistance please contact me.

Greg Kuhlman, DVM, DACVIM (SAIM)

Veterinary Internal Medicine Specialist
info@SonoPath.com