



PATIENT

Ebony Morgan

SPECIES

Feline

BREED

Domestic Longhair

SEX

Spayed Female

AGE

13 Years

WEIGHT

10 lbs

INTERPRETED BY

Greg Kuhlman, DVM,
DACVIM (SAIM)

IMAGING PERFORMED BY

Vincent Ravancho, CVT

HOSPITAL NAME

Millburn Veterinary
Hospital

REFERRING VET

Dr. Turowsky

INVOICE

74000

DATE

3/25/26

PRESENTING CLINICAL SIGNS

Originally presented for behavioral changes and decreased appetite, BW revealed mild regen anemia + significant decreased platelets.

Possible abd mass on palpation.

Abnormal PE/Chem/CBC/UA Results: Platelets 35, HCT 32.5, Retic 177, Tbili 0.5

ULTRASONOGRAPHIC EXAMINATION OF THE ABDOMEN

Urinary System

The bladder is small in size. Within the cranial lumen of the urinary bladder there is a 1.4 cm x 8.5 cm mixed echoic, lobulated mass lesion present.

The right kidney presents normal size (4.1 cm) with normal shape and architecture. Normal corticomedullary distinction. No pyelectasia, ureteral dilation or nephrolithiasis.

The left kidney presents normal size (3.3 cm) with normal shape and architecture. Normal corticomedullary distinction. No pyelectasia, ureteral dilation or nephrolithiasis.

Adrenal Glands

The right adrenal gland presents normal shape and homogenous parenchyma. The phrenic vasculature is unremarkable. The right adrenal gland measures 3.5 mm in width.

The left adrenal gland presents normal shape and homogenous parenchyma. The phrenic vasculature is unremarkable. The left adrenal gland measures 4.0 mm in width.

Spleen

The spleen is normal in size, shape, margination and echogenicity. No masses are seen. Normal blood flow.

Liver

In the right aspect of the liver there are multiple cystic lesions present. A representative lesion measures 1.7 cm x 1.3 cm. These cysts have no masses associated with them and are most likely benign.

The gallbladder is bilobed but otherwise presents normal size with anechoic contents. Normal gallbladder wall. No evidence of bile duct distention or obstruction.

Gastrointestinal

The stomach has normal wall layering and thickness. Diffusely the jejunum is thickened due to a thickened muscularis layer, measuring 3.2 mm in width (normal feline jejunum measures 2.8 mm or less). Colon contains normal contents with normal wall thickness.

Pancreas

The visible pancreas is normal in size with normal echogenic parenchyma and surrounded by normal peri-pancreatic mesentery.



PATIENT

Ebony Morgan

SPECIES

Feline

BREED

Domestic Longhair

SEX

Spayed Female

AGE

13 Years

WEIGHT

10 lbs

INTERPRETED BY

Greg Kuhlman, DVM,
DACVIM (SAIM)

IMAGING PERFORMED BY

Vincent Ravancho, CVT

HOSPITAL NAME

Millburn Veterinary
Hospital

REFERRING VET

Dr. Turowsky

INVOICE

74000

DATE

3/25/26

Free Abdomen

There are no enlarged abdominal lymph nodes seen on this exam. No free abdominal fluid is seen.

ULTRASONOGRAPHIC FINDINGS

- Urinary bladder mass - This lesion may represent neoplasia such as lymphoma or transitional cell carcinoma, or possibly hematoma.
- Thickened jejunum- Chronic inflammatory enteropathy such as inflammatory bowel disease, small cell lymphoma, mast cell disease, less likely infectious diseases such as histoplasmosis.
- Likely benign cystic hepatic lesions and bilobed gallbladder.

INTERPRETATION OF THE FINDINGS & FURTHER RECOMMENDATIONS

Consider using doppler imaging to determine if the bladder mass has blood flow present. If it does, a neoplastic mass is most likely. If no blood flow is present, then hematoma is possible. If neoplasia is suspected, recommend fine needle aspirate of the mass lesion and submission for cytology.

Recommend submitting an enteropathy panel including cobalamin, folate, TLI, and fPLI. If enteropathy confirms chronic enteropathy, recommend GI biopsies either surgically or endoscopically (endoscopically preferred as it is less invasive).

No cause for the patient's anemia or thrombocytopenia seen on this exam.





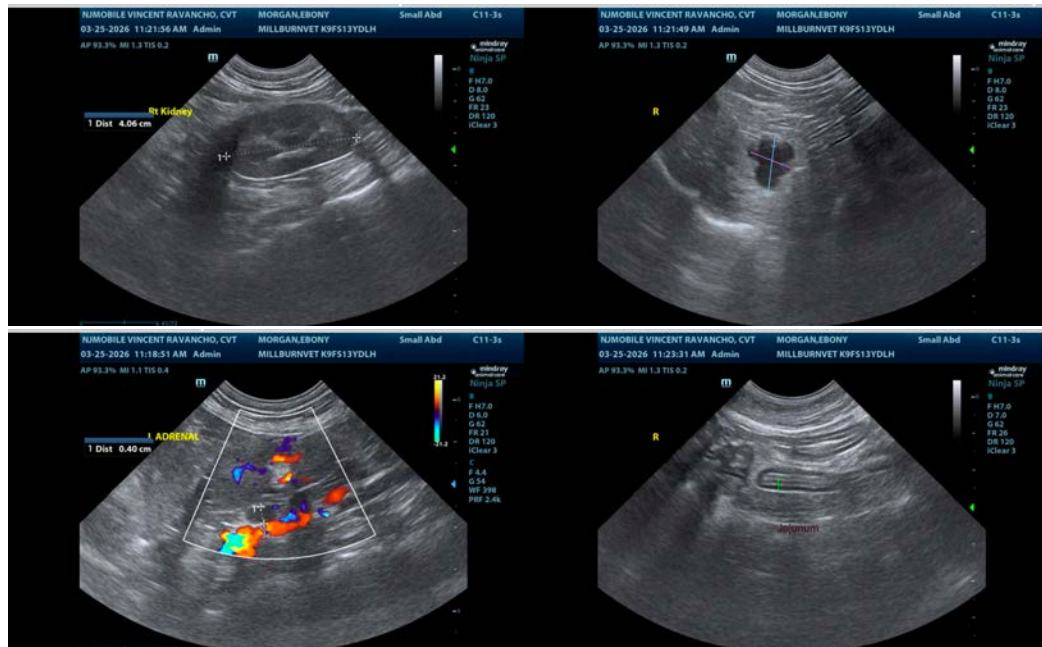

PATIENT

Ebony Morgan

SPECIES

Feline

BREED

Domestic Longhair

SEX

Spayed Female

AGE

13 Years

WEIGHT

10 lbs

INTERPRETED BY

Greg Kuhlman, DVM,
DACVIM (SAIM)

IMAGING PERFORMED BY

Vincent Ravancho, CVT

HOSPITAL NAME

Millburn Veterinary
Hospital

REFERRING VET

Dr. Turowsky

INVOICE

74000

DATE

3/25/26



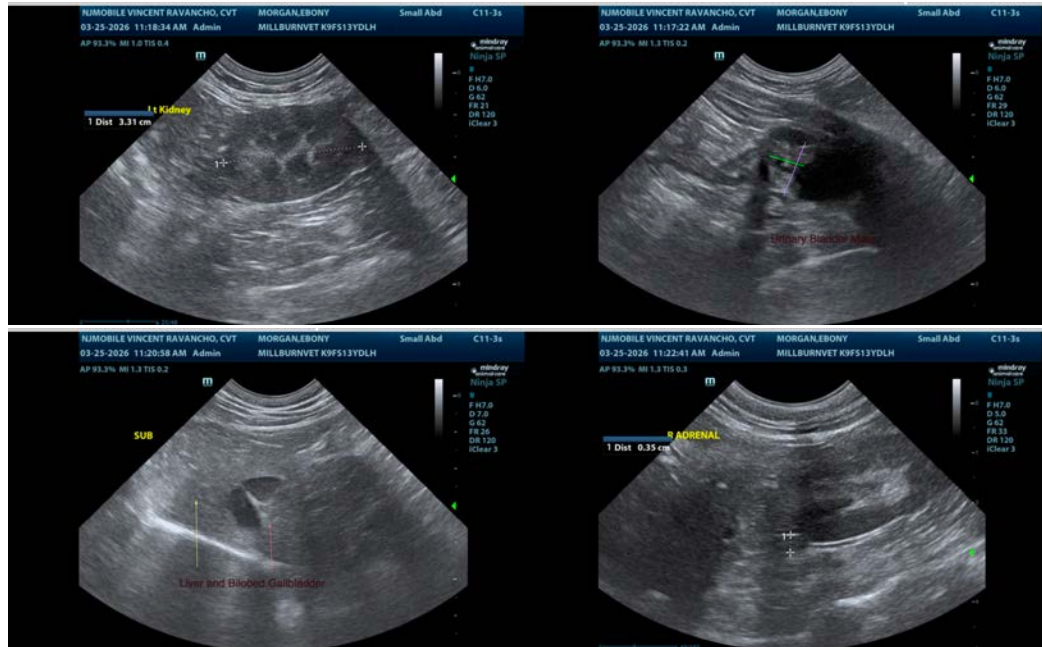

The information and recommendations provided are based on the images presented by the referring veterinarian/sonographer. No evaluation can be communicated regarding pathology that was not visible in the image/video clips provided.

Thank you for this referral. If the clinical or image interpretation does not parallel your findings or if I can be of any further assistance please contact me.

Greg Kuhlman, DVM, DACVIM (SAIM)

Veterinary Internal Medicine Specialist
info@SonoPath.com