PATIENT

Hamet Huang

SPECIES

Canine

BREED

Husky

SEX

Spayed Female

AGE

9 Years

WEIGHT

40 lbs

INTERPRETED BY

Greg Kuhlman, DVM, DACVIM (SAIM)

IMAGING PERFORMED BY

Dr. Shen Li

HOSPITAL NAME

Dr. Shen Li Veterinary Service

REFERRING VET

Dr. Shen Li

INVOICE

73329

DATE

2/27/26

PRESENTING CLINICAL SIGNS

Hamet is presented for evaluation of intermittent episodes characterized by slight weakness with nystagmus or frequent blinking.

History: Episodes described as brief weakness with ocular movements/blinking. Evaluated by neurology previously. MRI: No intracranial lesion identified. CSF analysis: Negative for infectious/inflammatory disease

Recent bloodwork (past 2 months): Glucose normal, Ionized calcium mildly elevated (1.41), Sodium and potassium normal, No stress leukogram.

Neurologist recommended blood pressure monitoring to rule out intermittent hypertension

Owner administered: Trazodone 100 mg at ~10 AM, Phenobarbital (regular dose) at 11 AM

Diagnosed with glaucoma (left eye IOP ~50 mmHg). Visible buphthalmia OS. Receiving topical ocular pressure medications OU. Owner reports shaking/blinking episodes began prior to glaucoma diagnosis. No persistent lethargy, collapse, or systemic illness reported.

ULTRASONOGRAPHIC EXAMINATION OF THE ABDOMEN

Urinary System

The bladder is moderately distended with anechoic urine. No uroliths are seen. The bladder wall is normal in appearance and thickness. No masses are seen. Urethral papillae were not clearly seen.

The right kidney presents normal size (5.2 cm) with normal shape and architecture. Normal corticomedullary distinction. No pyelectasia, ureteral dilation or nephrolithiasis.

The left kidney presents normal size (4.6 cm) with normal shape and architecture. Normal corticomedullary distinction. No pyelectasia, ureteral dilation or nephrolithiasis.

Adrenal Glands

The right adrenal gland presents normal shape and homogenous parenchyma. The phrenic vasculature is unremarkable. The caudal pole measures 5.0 mm. The cranial pole is not seen.

The left adrenal gland presents normal shape and homogenous parenchyma. The phrenic vasculature is unremarkable. The cranial pole measures 3.9 mm and the caudal pole measures 4.1 mm.

Spleen

The spleen is normal in size, shape, margination and echogenicity. No masses are seen. Normal blood flow is present.

Liver

The liver presents normal size and shape with smooth lobar margins. The parenchyma has normal echogenicity with normal echotexture. No focal lesions are seen. Intrahepatic bile ducts are normal. Normal vascular pattern.

The gallbladder presents normal size with anechoic contents. Normal gallbladder wall. No evidence of bile duct distention or obstruction.

PATIENT

Hamet Huang

SPECIES

Canine

BREED

Husky

SEX

Spayed Female

AGE

9 Years

WEIGHT

40 lbs

INTERPRETED BY

Greg Kuhlman, DVM, DACVIM (SAIM)

IMAGING PERFORMED BY

Dr. Shen Li

HOSPITAL NAME

Dr. Shen Li Veterinary Service

REFERRING VET

Dr. Shen Li

INVOICE

73329

DATE

2/27/26

Gastrointestinal

The stomach and intestines have normal wall layering and thickness. Colon contains normal contents with normal wall thickness.

Pancreas

The visible pancreas is normal in size with normal echogenic parenchyma and surrounded by normal peri-pancreatic mesentery.

Free Abdomen

There are no enlarged abdominal lymph nodes seen on this exam. No free abdominal fluid is seen.

ULTRASONOGRAPHIC FINDINGS

- There is no cause seen on this exam for the patient's reported clinical signs.

INTERPRETATION OF THE FINDINGS & FURTHER RECOMMENDATIONS

This is an apparently normal abdominal ultrasound. Consider consult or recheck exam with ophthalmologist to determine if ocular pain may still potentially be the cause of the patient's clinical signs.

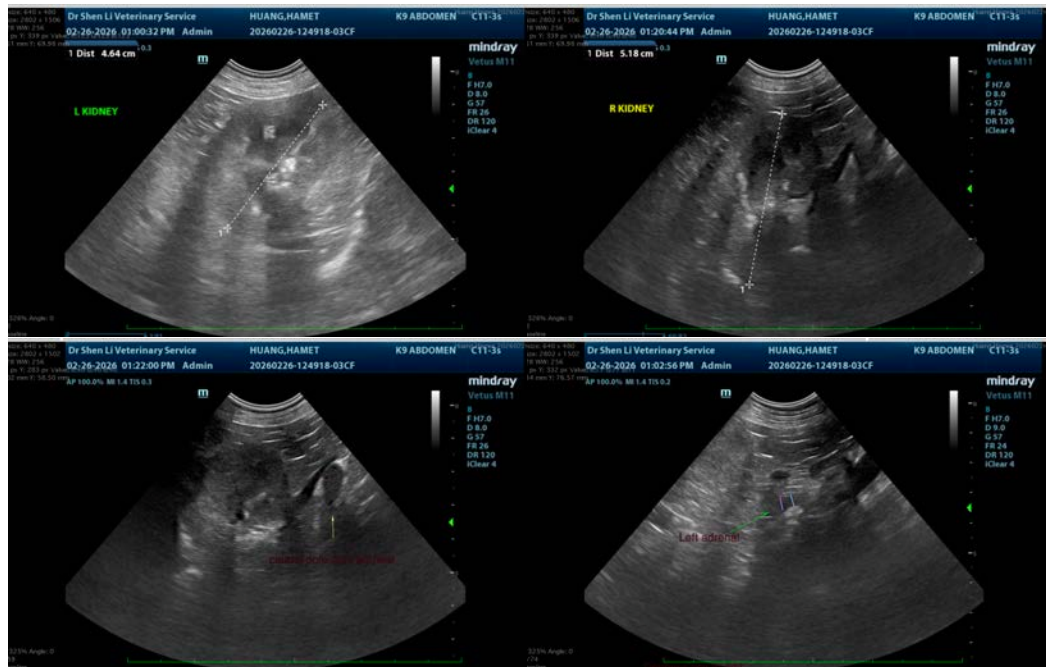

PATIENT

Hamet Huang

SPECIES

Canine

BREED

Husky

SEX

Spayed Female

AGE

9 Years

WEIGHT

40 lbs

INTERPRETED BY

Greg Kuhlman, DVM, DACVIM (SAIM)

IMAGING PERFORMED BY

Dr. Shen Li

HOSPITAL NAME

Dr. Shen Li Veterinary Service

REFERRING VET

Dr. Shen Li

INVOICE

73329

DATE

2/27/26

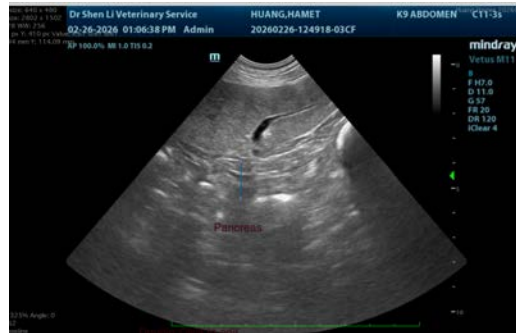

The information and recommendations provided are based on the images presented by the referring veterinarian/sonographer. No evaluation can be communicated regarding pathology that was not visible in the image/video clips provided.

Thank you for this referral. If the clinical or image interpretation does not parallel your findings or if I can be of any further assistance please contact me.

Greg Kuhlman, DVM, DACVIM (SAIM)

Veterinary Internal Medicine Specialist
info@SonoPath.com