



## PATIENT

Benjamin Franklin  
Kaage

## SPECIES

Canine

## BREED

Pomeranian x

## SEX

Neutered Male

## AGE

13

## WEIGHT

17.4

## INTERPRETED BY

Greg Kuhlman, DVM,  
DACVIM (SAIM)

## IMAGING PERFORMED BY

Dr. Cecilia Fisher

## HOSPITAL NAME

Cape Coral Pet Vet

## REFERRING VET

Dr. Cecilia Fisher

## INVOICE

72832

## DATE

2/10/26

## PRESENTING CLINICAL SIGNS

Senior Screening.

## ULTRASONOGRAPHIC EXAMINATION OF THE ABDOMEN

### *Urinary System*

The bladder is moderately distended with anechoic urine. No uroliths are seen. The bladder wall is normal in appearance and thickness. No masses are seen.

The prostate appears normal and measures 9.3 mm in width. It is symmetrical and has uniform echogenicity.

The right kidney presents normal size (3.9 cm) with normal shape and architecture. Normal corticomedullary distinction. No pyelectasia, ureteral dilation or nephrolithiasis.

The left kidney presents normal size (4.2 cm) with normal shape and architecture. Normal corticomedullary distinction. No pyelectasia, ureteral dilation or nephrolithiasis.

### *Adrenal Glands*

The right adrenal gland presents normal shape and homogenous parenchyma. The phrenic vasculature is unremarkable. The cranial pole measures 4.7 mm and the caudal pole measures 4.5 mm.

The left adrenal gland is not seen on this exam.

### *Spleen*

The spleen is normal in size, shape, margination and echogenicity. No masses are seen.

### *Liver*

The liver presents normal size and shape with smooth lobar margins. The parenchyma has normal echogenicity with normal echotexture. No focal lesions are seen. Intrahepatic bile ducts are normal. Normal vascular pattern.

The gallbladder presents normal size with anechoic contents. Normal gallbladder wall. No evidence of bile duct distention or obstruction.

### *Gastrointestinal*

The stomach and intestines have normal wall layering and thickness. Colon contains normal contents with normal wall thickness.

### *Pancreas*

The visible pancreas is normal in size with normal echogenic parenchyma and surrounded by normal peri-pancreatic mesentery.

### *Free Abdomen*

There are no enlarged abdominal lymph nodes seen on this exam. No free abdominal fluid is seen.



## PATIENT

Benjamin Franklin  
Kaage

## SPECIES

Canine

## BREED

Pomeranian x

## SEX

Neutered Male

## AGE

13

## WEIGHT

17.4

## INTERPRETED BY

Greg Kuhlman, DVM,  
DACVIM (SAIM)

## IMAGING PERFORMED BY

Dr. Cecilia Fisher

## HOSPITAL NAME

Cape Coral Pet Vet

## REFERRING VET

Dr. Cecilia Fisher

## INVOICE

72832

## DATE

2/10/26

## ULTRASONOGRAPHIC FINDINGS

- Apparently normal abdominal ultrasound with no pathology seen.

## INTERPRETATION OF THE FINDINGS & FURTHER RECOMMENDATIONS

No specific recommendations are made at this time.



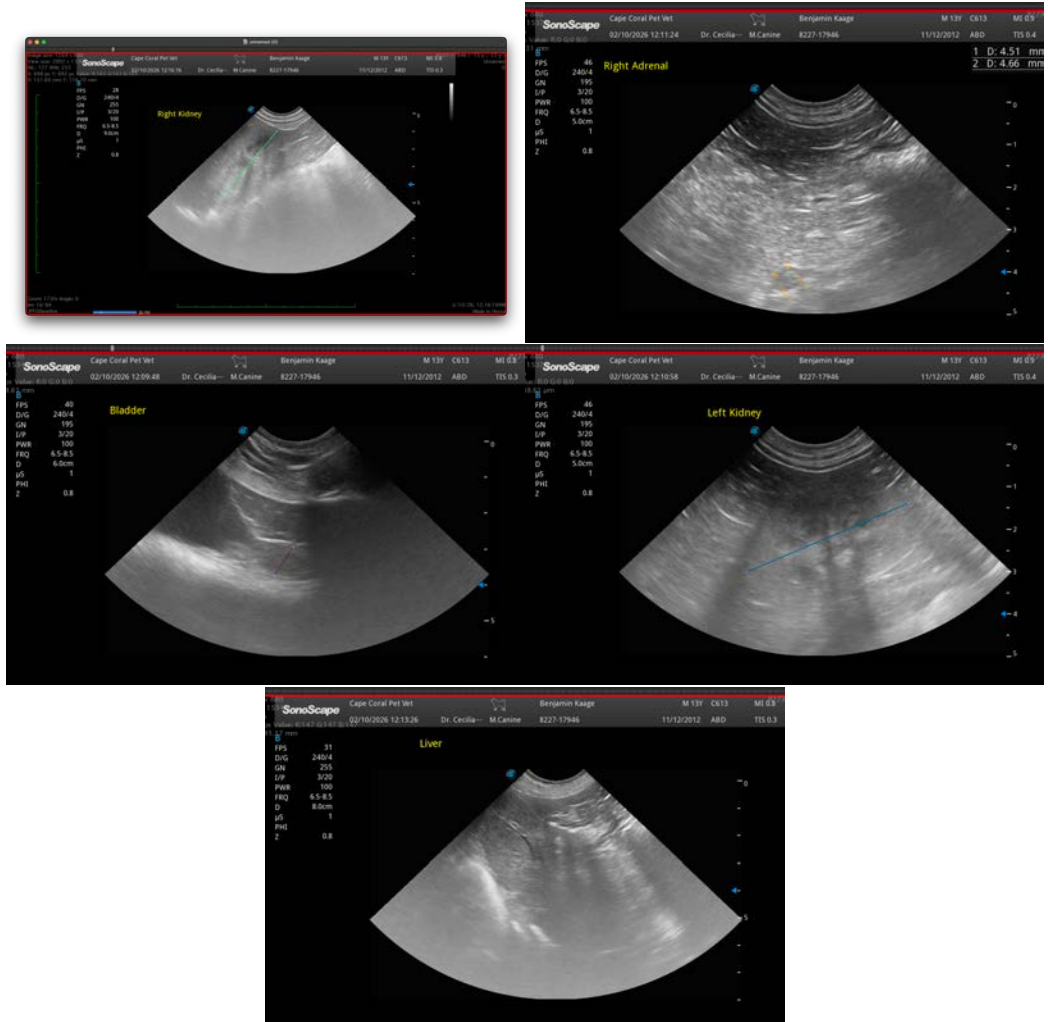

The information and recommendations provided are based on the images presented by the referring veterinarian/sonographer. No evaluation can be communicated regarding pathology that was not visible in the image/video clips provided.

Thank you for this referral. If the clinical or image interpretation does not parallel your findings or if I can be of any further assistance please contact me.

Greg Kuhlman, DVM, DACVIM (SAIM) Veterinary Internal Medicine Specialist  
[info@SonoPath.com](mailto:info@SonoPath.com)