

PATIENT

Marge Meyer

PRESENTING CLINICAL SIGNS

Jaundice, anorexic, weight loss.
ALP 268, total bilirubin 3.1, HCT 26.9 %.

SPECIES

Feline

ULTRASONOGRAPHIC EXAMINATION OF THE ABDOMEN

BREED

Domestic Shorthair

Urinary System

The **urinary bladder**, trigone, and pelvic urethra presented normal thicknesses and normal tone. The ureters were not visible which is normal. A large amount of bladder sand and calculi were noted. Grouping of which measured 2.5 cm with a minimal of urine present at the time of the sonogram. No evidence of inflammatory or neoplastic changes was noted. Ureteral papillae were normal.

SEX

Spayed female

The **kidneys** revealed normal size and structure, corticomedullary definition and ratio for this age. The cortices presented largely uniform texture with normal echogenic relationship to liver and spleen. Medullary structure differed distinctly from the cortex and no evidence of pelvic dilation was present. The capsules were acceptably uniform without significant irregularities. The left kidney measured 4.39 cm with slight pinpoint mineralization. The right kidney measured 4.47 cm.

AGE

6 years

INTERPRETED BY

Eric Lindquist, DMV
DABVP, Cert. IVUSS

Adrenal Glands

Both **adrenal glands** were visualized and recognized as having normal shape, size, position and echogenicity for this breed. The phrenic vasculature, glandular echogenicity and detail were unremarkable. Capsule, cortex, and medullary definition were normal for this age patient.

IMAGING PERFORMED BY

Eric Lindquist, DMV
DABVP, Cert. IVUSS

Spleen

The **spleen** in this patient was uniform, yet volume contracted. Hydration status should be assessed.

HOSPITAL NAME

Franklin Lakes AH

Liver

The **liver** was diffusely hyperechoic to the falciform fat with attenuating sound beam. The gallbladder and common bile duct were unremarkable. A slight amount of free fluid was noted between the liver lobes. This is suggestive for lipidosis.

REFERRING VET

Dr. Hudson

INVOICE

42169

Gastrointestinal

Examination of the **gastrointestinal tract** revealed a stomach and intestine free of stasis, of normal wall thickness, acceptable curvilinear mural detail, and peristaltic activity. Small and large intestine demonstrated normal luminal chyme and stool consistency respectively. No obstructive or overt infiltrative disease was noted. No associated abnormal lymphatic activity was noted.

DATE

10/25/22



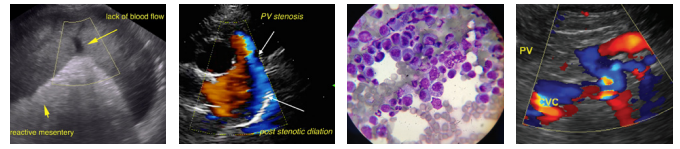

PATIENT

Pancreas

Marge Meyer

The **pancreas** revealed heterogenous, hypoechoic irregular contour to the caudal aspect of the left limb. The remainder of the pancreas was unremarkable.

SPECIES

Feline

Free Abdomen

BREED

Domestic Shorthair

A mixed, hypoechoic lymph node mass was noted near the iliac trifurcation in the sublumber space measuring 4.2 x 2.0 cm. A large amount of abdominal fat was noted in this patient. Other smaller, iliac lymph nodes were also present.

SEX

Spayed female

ULTRASONOGRAPHIC FINDINGS

Liver is suggestive for lipidosis.

Iliac lymph node mass with other iliac lymphadenopathy.

AGE

6 years

Minor renal mineralization.

INTERPRETATION OF THE FINDINGS & FURTHER RECOMMENDATIONS

Underlying lymphoma is a strong potential given the iliac lymph node mass. Cholangiohepatitis and suppurative hepatitis is possible, yet less likely. Full coagulation panel, FNA of the lymph node mass and liver is indicated.

INTERPRETED BY

Eric Lindquist, DMV
DABVP, Cert. IVUSS

IMAGING PERFORMED BY

Eric Lindquist, DMV
DABVP, Cert. IVUSS

HOSPITAL NAME

Franklin Lakes AH

REFERRING VET

Dr. Hudson

INVOICE

42169

DATE

10/25/22





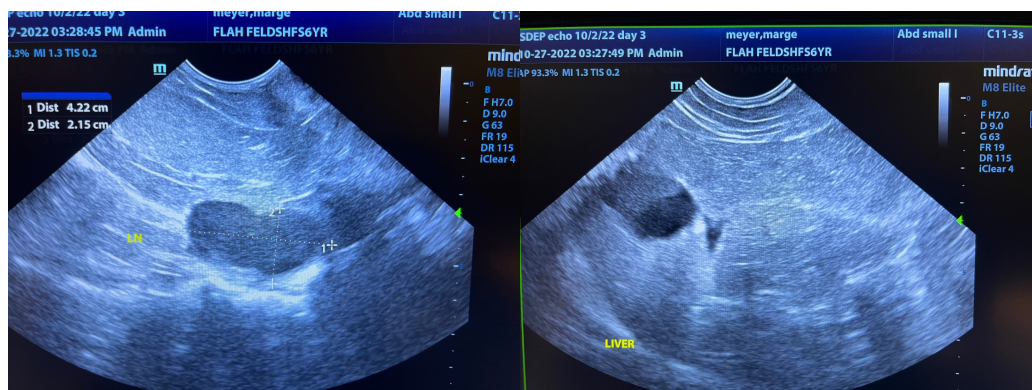

PATIENT

Marge Meyer

SPECIES

Feline

BREED

Domestic Shorthair

SEX

Spayed female

AGE

6 years

INTERPRETED BY

Eric Lindquist, DMV
DABVP, Cert. IVUSS

IMAGING PERFORMED BY

Eric Lindquist, DMV
DABVP, Cert. IVUSS

HOSPITAL NAME

Franklin Lakes AH

REFERRING VET

Dr. Hudson

INVOICE

42169

DATE

10/25/22



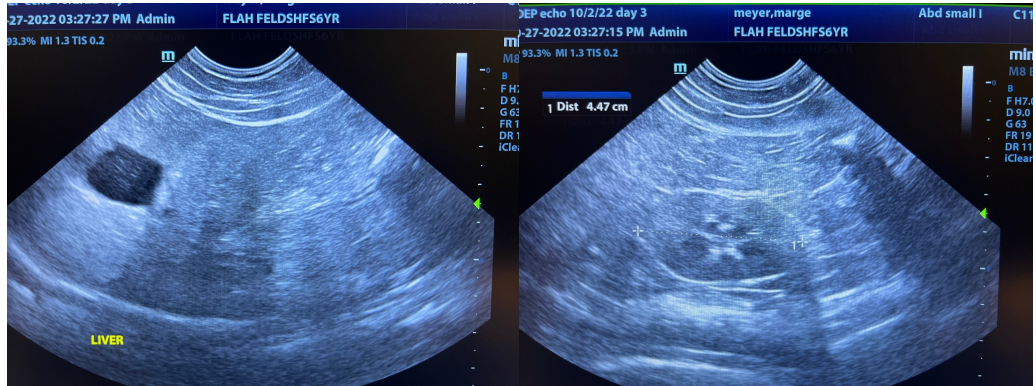

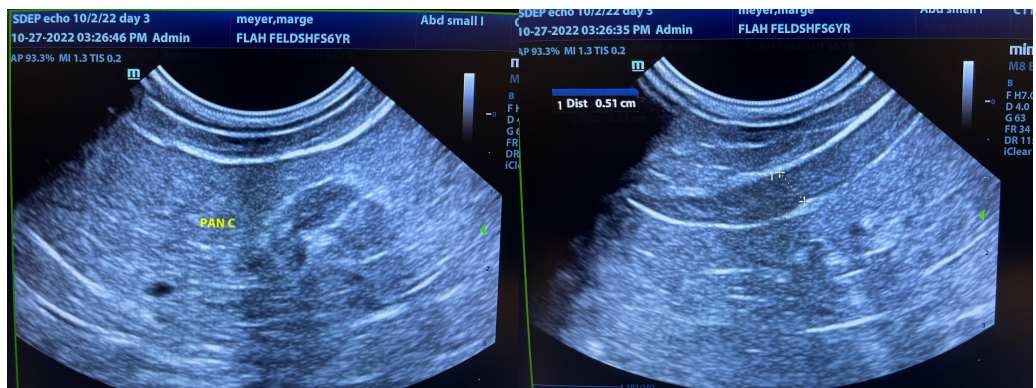

The information and recommendations provided are based on the images presented by the referring veterinarian/sonographer. No evaluation can be communicated regarding pathology that was not visible in the image/video clips provided.

Thank you for this referral. If the clinical or image interpretation does not parallel your findings or if I can be of any further assistance please contact me.

Eric Lindquist, DMV, DABVP, Cert. IVUSS, CEO of SonoPath.com
Info@SonoPath.com