

PATIENT

Bailey Elsele

SPECIES

Canine

BREED

Mix

SEX

Spayed female

AGE

8 years

WEIGHT

10 lbs

INTERPRETED BY

Eric Lindquist, DMV,
 DABVP, Cert. IVUSS,
 CEO of SonoPath.com

IMAGING PERFORMED BY

Shari Reffi, CVT

HOSPITAL NAME

Harmony AH

REFERRING VET

Dr. Keefe

INVOICE

73948

DATE

3/31/26

PRESENTING CLINICAL SIGNS

- BCS 5 /9
- Recheck from 9/8/25 (report attached)-DMVD dx
- No clinical signs of heart dz
- No current medications

ULTRASONOGRAPHIC EXAMINATION OF THE HEART

The echocardiogram presented **mitral** and **tricuspid** insufficiency. There was no evidence of volume overload. The contractility was adequate. There was no pericardial or pleural effusion noted.

| CANINE CARDIAC PARAMETERS | MR VMAX (m/s) | TR VMAX (m/s) | LA/AO | LA/AO (Heart Base) | FS (%) | EF (%) | EPSS (cm) |
|---------------------------|---------------|---------------|--------------|--------------------|---------------------------------|--|--|
| NORMAL PARAMETER | 4.5-5.5 | <2.7 | 1.3 | <1.6 | 28-40 | 40-100 | <0.6 |
| PATIENT | 5.04 | 2.74 | 1.07 | 1.14 | 30 | 60 | 0.18 |
| CANINE CARDIAC PARAMETERS | HR (BPM) | AV VMAX (m/s) | PV MAX (m/s) | BODY WEIGHT | LA 2D short axis Base view (cm) | LVIDd Avg; 2D and m-mode short axis (cm) | LVIDs Avg; 2D and m-mode short axis (cm) |
| NORMAL PARAMETER | 50-100 | 0.7-1.7 | 0.7-1.6 | BELOW | BELOW | BELOW | BELOW |
| PATIENT | 99 | 1.02 | 0.99 | 10 lbs | 2.12 | 2.42 | |

ULTRASONOGRAPHIC FINDINGS

Stable valvular disease.

Stage B1.

INTERPRETATION OF THE FINDINGS & FURTHER RECOMMENDATIONS

No therapy is recommended. There was no progression from the prior sonogram.



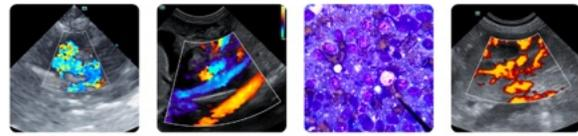

PATIENT

Bailey Elsele

SPECIES

Canine

BREED

Mix

SEX

Spayed female

AGE

8 years

WEIGHT

10 lbs

INTERPRETED BY

Eric Lindquist, DMV,
 DABVP, Cert. IVUSS,
 CEO of SonoPath.com

IMAGING PERFORMED BY

Shari Reffi, CVT

HOSPITAL NAME

Harmony AH

REFERRING VET

Dr. Keefe

INVOICE

73948

DATE

3/31/26





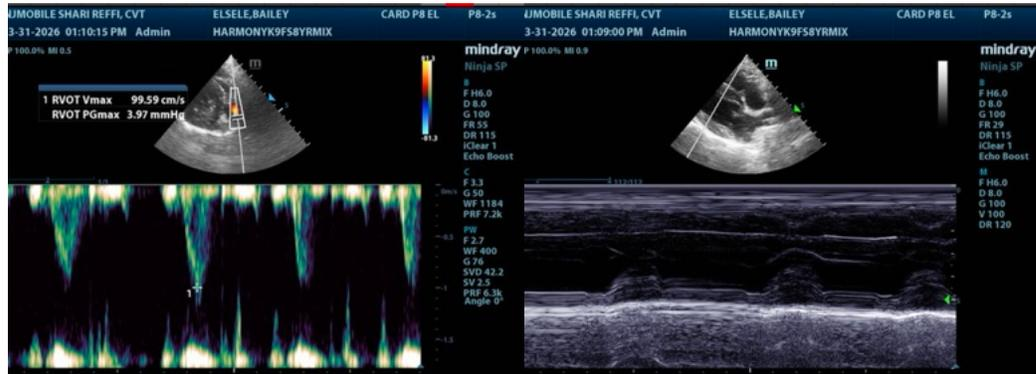

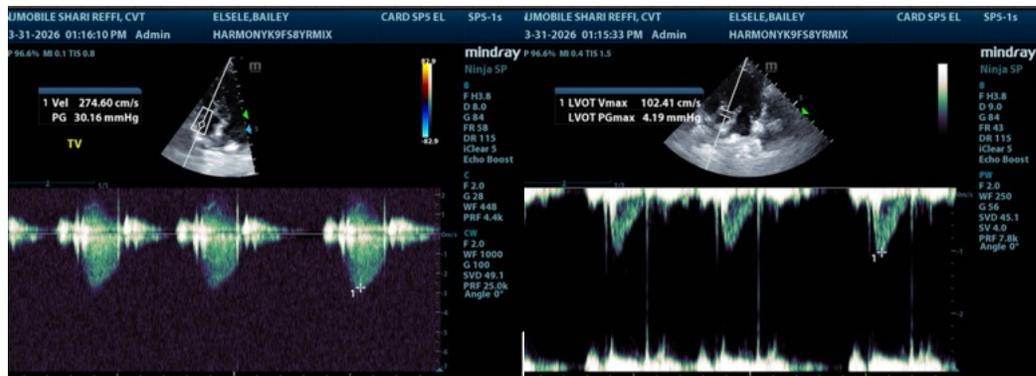

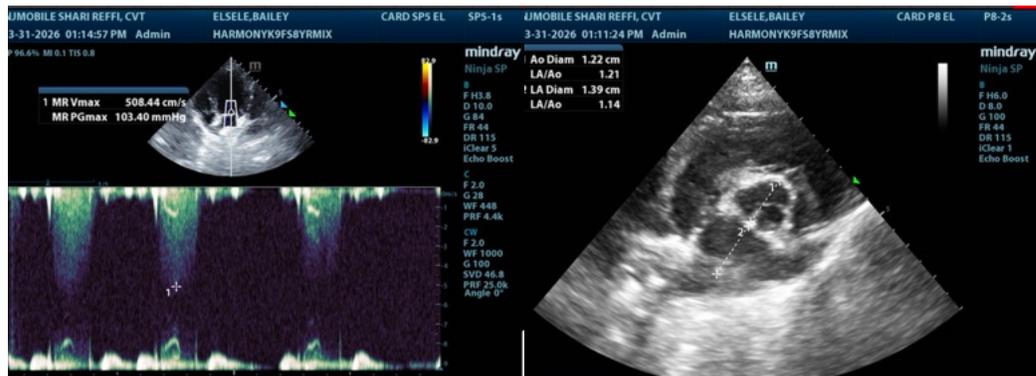

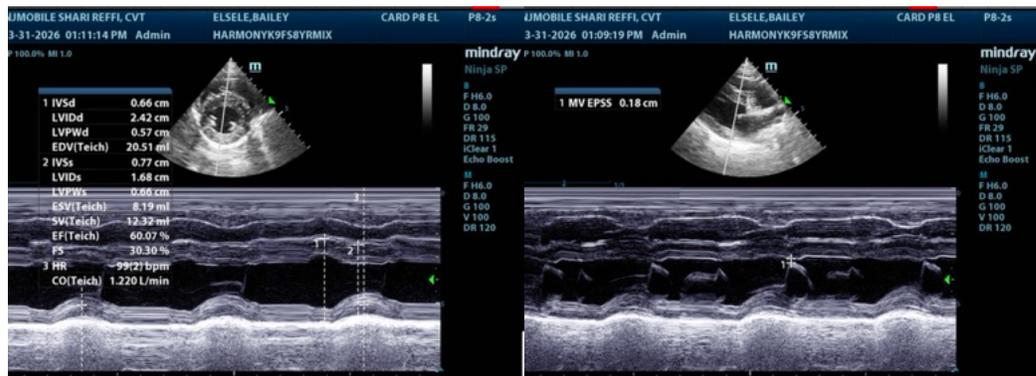

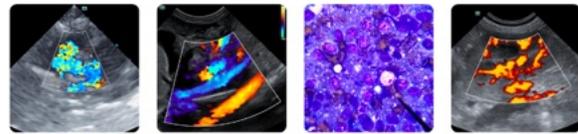

PATIENT

Bailey Elsele

SPECIES

Canine

BREED

Mix

SEX

Spayed female

AGE

8 years

WEIGHT

10 lbs

INTERPRETED BY

Eric Lindquist, DMV,
DABVP, Cert. IVUSS,
CEO of SonoPath.com

IMAGING PERFORMED BY

Shari Reffi, CVT

HOSPITAL NAME

Harmony AH

REFERRING VET

Dr. Keefe

INVOICE

73948

DATE

3/31/26



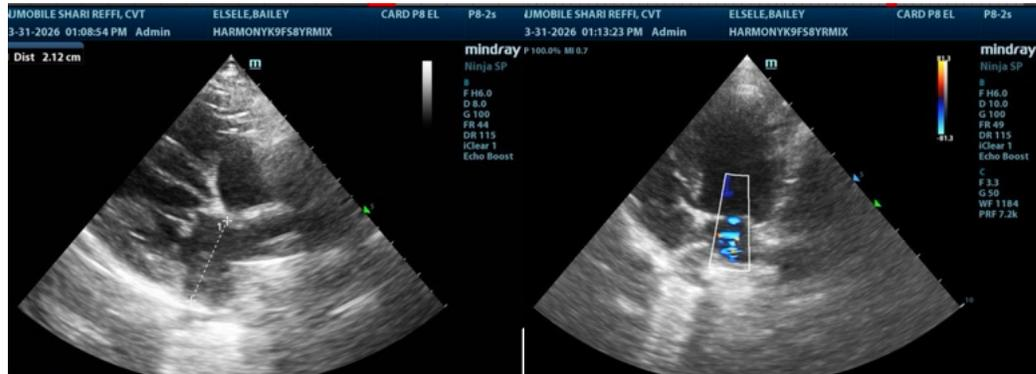

The information and recommendations provided are based on the images presented by the referring veterinarian/sonographer. No evaluation can be communicated regarding pathology that was not visible in the image/video clips provided.

Thank you for this referral. If the clinical or image interpretation does not parallel your findings or if I can be of any further assistance please contact me.

Eric Lindquist, DMV, DABVP, Cert. IVUSS, CEO of SonoPath.com

Info@SonoPath.com