



**PATIENT**

Rhodie Alvarado

**SPECIES**

Canine

**BREED**

Rhodesian Ridgeback

**SEX**

Male

**AGE**

years

**WEIGHT**

135 lbs

**INTERPRETED BY**

Eric Lindquist, DMV,  
 DABVP (CFM), Cert.  
 IVUSS, CEO of  
 SonoPath.com

**IMAGING PERFORMED BY**

Kerri Becker

**HOSPITAL NAME**

Loving Care VH

**REFERRING VET**

Dr. Steele

**INVOICE**

71084

**DATE**

1/29/26

**PRESENTING CLINICAL SIGNS**

- ECG shows enlarged heart as do rads- need anesthesia recommendation.

**ULTRASONOGRAPHIC EXAMINATION OF THE HEART**

The echocardiogram in this patient demonstrated normal **left atrial** size based on 3 separate methods of LA evaluation. The cranial and caudal **mitral** valve leaflets presented normal linear structure, extension in systole, and union in diastole with normal kinesis. The **left ventricle** presented thicknesses with linear contour and was not dilated nor restricted. The **myocardium** presented normal echogenicity without subjective evidence of significant fibrotic or ischemic disease. **Contractility** of the ventricular walls was adequate and in normal range for this patient evidenced by the fractional shortening measurement and subjective evaluation of the different regions of the myocardium. The **aortic velocity** was slightly elevated likely owing to hyperdynamic state or idiopathic LVOT elevation. This is not pathological. The **right atrium** and auricle revealed normal size, structure and content. No evidence of masses was noted. **Tricuspid** valvular assessment demonstrated adequate linear morphology and kinesis. The **right ventricle** was of normal size (1/3 diameter of LV), chordae structure, myocardial echogenicity and thickness. **Pulmonary outflow** tract assessment revealed normal valve structure, laminar flow, and diameter (approx.1:1 pa/ao ratio). No visible **pericardial** or free pleura fluid was noted. The cranial **mediastinum and pericardial and extra-cardiac regions** were free of masses in the visible window.

CANINE CARDIAC PARAMETERS	MR VMAX (m/s)	TR VMAX (m/s)	LA/AO	LA/AO (Heart Base)	FS (%)	EF (%)	EPSS (cm)
NORMAL PARAMETER	4.5-5.5	<2.7	1.3	<1.6	28-40	40-100	<0.6
PATIENT	-	-	1.2	1.24	36	65	0.1
CANINE CARDIAC PARAMETERS	HR (BPM)	AV VMAX (m/s)	PV MAX (m/s)	BODY WEIGHT	LA 2D short axis Base view (cm)	LVIDd Avg; 2D and m-mode short axis (cm)	LVIDs Avg; 2D and m-mode short axis (cm)
NORMAL PARAMETER	50-100	0.7-1.7	0.7-1.6	BELOW	BELOW	BELOW	BELOW
PATIENT	144	2.3	1.3	135 lbs	4.9	5.1	

**ULTRASONOGRAPHIC FINDINGS**

Normal echocardiogram with mildly increased LVOT velocity.

**INTERPRETATION OF THE FINDINGS & FURTHER RECOMMENDATIONS**

There was no evidence of volume overload or pressure overload. No therapy or further work-up is necessary unless the EKG demonstrates abnormalities.



**PATIENT**

Rhodie Alvarado

**SPECIES**

Canine

**BREED**

Rhodesian Ridgeback

**SEX**

Male

**AGE**

years

**WEIGHT**

135 lbs

**INTERPRETED BY**

Eric Lindquist, DMV,  
 DABVP (CFM), Cert.  
 IVUSS, CEO of  
 SonoPath.com

**IMAGING  
 PERFORMED BY**

Kerri Becker

**HOSPITAL NAME**

Loving Care VH

**REFERRING VET**

Dr. Steele

**INVOICE**

71084

**DATE**

1/29/26





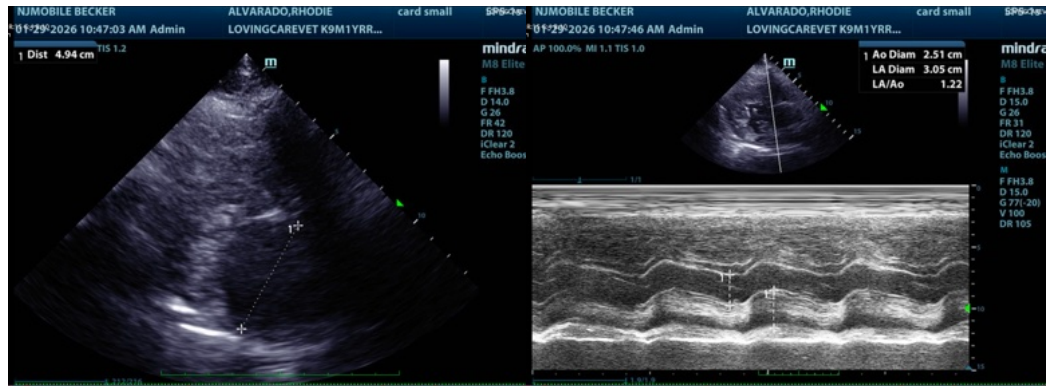

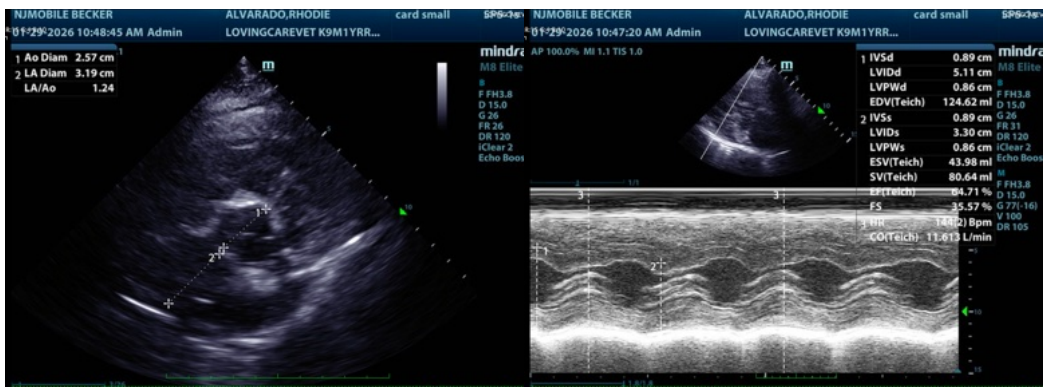

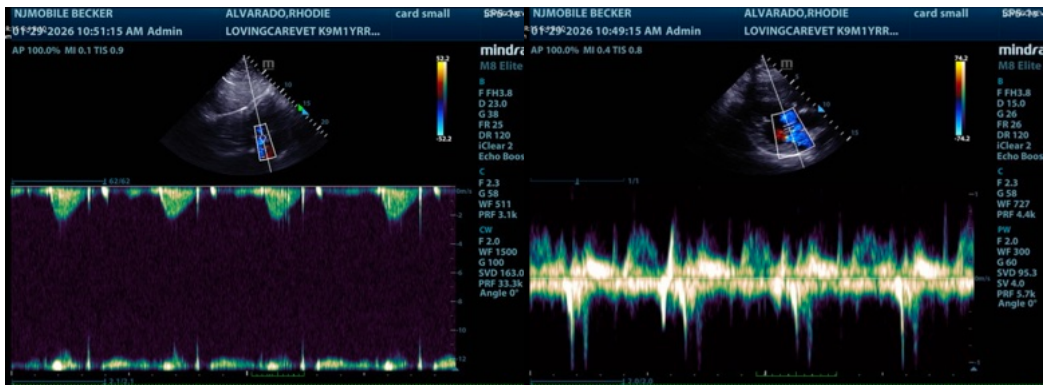

**PATIENT**

Rhodie Alvarado

**SPECIES**

Canine

**BREED**

Rhodesian Ridgeback

**SEX**

Male

**AGE**

years

**WEIGHT**

135 lbs

**INTERPRETED BY**

Eric Lindquist, DMV,  
DABVP (CFM), Cert.  
IVUSS, CEO of  
SonoPath.com

**IMAGING  
PERFORMED BY**

Kerri Becker

**HOSPITAL NAME**

Loving Care VH

**REFERRING VET**

Dr. Steele

**INVOICE**

71084

**DATE**

1/29/26



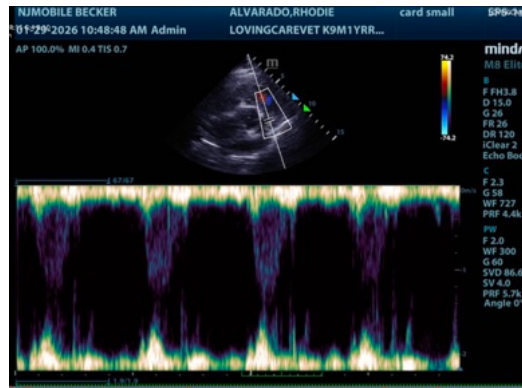

The information and recommendations provided are based on the images presented by the referring veterinarian/sonographer. No evaluation can be communicated regarding pathology that was not visible in the image/video clips provided.

Thank you for this referral. If the clinical or image interpretation does not parallel your findings or if I can be of any further assistance please contact me.

Eric Lindquist, DMV, DABVP (CFM), Cert. IVUSS, CEO of SonoPath.com

Info@SonoPath.com