



PATIENT PRESENTING CLINICAL SIGNS

Piper Eggnik History: was artificially inseminated 24 days prior

SPECIES ULTRASONOGRAPHIC EXAMINATION OF THE ABDOMEN

Canine The left ovary was uniform and measured 1.4 x 1.02 cm. The right ovary was uniform and measured 2.0 x 0.94 cm. There was no evidence of pathology. Positive pregnancy appeared to be present with fetal sacs of approximately 1.0 cm. Viable fetal structures were not noted. However, the amniotic fluid was anechoic. The patient is approximately 21 days of gestation. The uterus was uniform with no evidence of pathology. There are at least 3 fetal sacs present.

BREED

Labrador

SEX ULTRASONOGRAPHIC FINDINGS

Intact Female Positive pregnancy, approximately 21 days of gestation.

AGE

1 year

INTERPRETATION OF THE FINDINGS & FURTHER RECOMMENDATIONS

A recheck sonogram is recommended in 2-3 weeks to assess development, persistence of the pregnancy and fetal viability.

WEIGHT

29 kg

INTERPRETED BY

Eric Lindquist, DMV
DABVP, Cert. IVUSS

IMAGING PERFORMED BY

Kelly Reshny, RVT

HOSPITAL NAME

Simcoe AH

REFERRING VET

Dr. Kennedy

INVOICE

91292

DATE

8/17/21





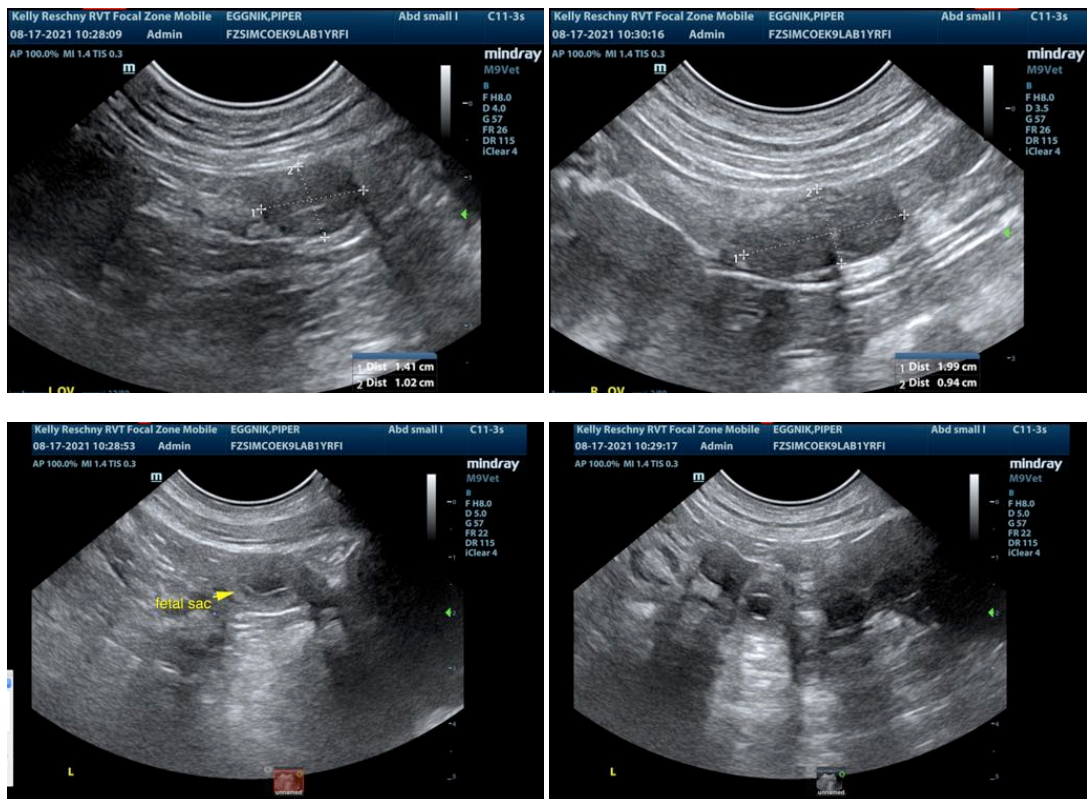

PATIENT

Piper Eggnik

SPECIES

Canine

BREED

Labrador

SEX

Intact Female

AGE

1 year

WEIGHT

29 kg

INTERPRETED BY

Eric Lindquist, DMV
DABVP, Cert. IVUSS

**IMAGING
PERFORMED BY**

Kelly Reshny, RVT

HOSPITAL NAME

Simcoe AH

REFERRING VET

Dr. Kennedy

INVOICE

91292

DATE

8/17/21



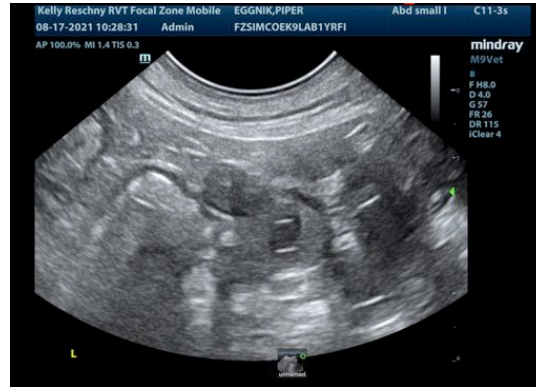

The information and recommendations provided are based on the images presented by the referring veterinarian. No evaluation can be communicated regarding pathology that was not visible in the image/video clips provided.

Thank you for this referral. If the clinical or image interpretation does not parallel your findings or if I can be of any further assistance please contact me.

Eric Lindquist, DMV, DABVP, Cert. IVUSS, CEO of SonoPath.com
Eric.Lindquist@SonoPath.com